# **Clinical Application of Indocyanine Green Fluorescence Imaging for Detection of Sentinel Node in Gastric Cancer Surgery**

Isao Miyashiro\*

Department of Surgery, Osaka Medical Center for Cancer and Cardiovascular Diseases, 1-3-3 Nakamichi, Higashinariku, Osaka 537-8511, Japan

**Abstract:** The indocyanine green fluorescence imaging is a promising technique for sentinel node biopsy with advantages of dye-guided method, which is potentially safer, more convenient, and more cost-effective compared with the radio-guided one. It could simplify the dye-guided method in both open and laparoscopic gastric cancer surgery, and possibly shortens the learning curve, which is one of the most crucial factors in the clinical application of SN concept.

Keywords: ICG fluorescence imaging, gastric cancer, sentinel node biopsy, laparoscopic surgery

#### **INTRODUCTION**

Regional lymphadenectomy is indicated for patients with gastric cancer who have clinically suspicious lymph node metastases. A major controversy exists regarding this procedure for patients with T1 gastric cancer because most of these patients are without nodal metastases.

## THE CONCEPT OF SENTINEL NODE IN GASTRIC CANCER SURGERY

The sentinel node (SN) is defined as a lymph node that directly drains a specific cancer. The concept of SN is based on the notion that non-sentinel nodes are unlikely to contain cancer cells if the sentinel node is cancer cell-free. To avoid unnecessary lymphadenectomy, the SN technique has been clinically applied to the management of a variety of cancers such as melanoma and breast cancer [1, 2].

Our group was the first to use SN biopsy with indocyanine green (ICG) in open gastric cancer surgery with a high success rate, and reported that the SN status can predict the lymph node status with high degree of accuracy [3]. The injected ICG, as a tracer for SN biopsy, binds rapidly to albumin and is carried more specifically through the lymphatic vessels compared with indigo carmine and Evans blue [4]. The ICG-related allergic reactions are fewer than those of blue dyes such as isosulfan blue [5]. Compared with the radioactive probe-guided method subjected to the limitation of legal considerations and costs in general hospitals, the dye-guided method is safe, convenient, and cost-effective [6]. However, the dye-guided method has certain limitations, such as loss of visibility in dense fat and rapid transit of the dye, and thus adequate training is required [7-9]. A multicenter phase II trial, Japan Clinical Oncology Group (JCOG) 0302, pressed the point of the technical learning curve for SN biopsy (unpublished data). The accuracy of SN biopsy depends on the individual surgeon, meaning that convenient but reliable methods are in great demand for clinical application of this technique.

# INDOCYANINE GREEN FLUORESCENCE IMAGING FOR DETECTION OF SENTINEL NODE

Kitai et al. [10] were the first group to report the use of SN biopsy guided by ICG fluorescence imaging in breast cancer surgery. We applied the novel detection technique in gastric cancer surgery and reported the results of our preliminary clinical exploration/feasibility study [11]. In that study [11], the ICG fluorescence imaging system allowed easy visualization of the lymphatic vessels draining from the primary gastric tumor toward the lymph nodes, although some lymph vessels and nodes were hardly recognized by ICG green color or infrared imaging, e.g., infrared ray electronic endoscopy (IREE) [12]. Indeed, detection by absorption spectroscopy is more sensitive than color perception, but the sensitivity of fluorescence spectroscopy is much greater than that of absorption spectroscopy [10]. In a preliminary study using phantoms, fluorescence images could be obtained for ICG solutions embedded 10 mm deep in a material with optical properties similar to that of human tissue, whereas detection by infrared imaging videoscope was limited to a depth of 3 mm only in fatty tissues [10, 13]. The difference in the degree of penetration between the two techniques could be critical in SN detection in obese patients (Fig. 1) [13].

At about the same time of our report [11], Kusano *et al.* reported their series of 22 patients with gastric cancer [14]. In their study, the detection rate was 91%, but the accuracy and false-negative rates were 89 and 33%, respectively, in patients with T1 cancer, and 70 and 60%, respectively, in all patients, representing impractical and a disappointing outcome. More recently, the same group reported another series of 37 patients with clinically T1 gastric cancer [15]. In this series, the accuracy was 97% and false-negative rate was 14%, allowing them to conclude that ICG fluorescence imaging provides accurate and highly sensitive image-guided intraoperative SN mapping. They commented that preoperative injection of ICG was associated with a higher accuracy compared with intraoperative ICG injection. Based

<sup>\*</sup>Address correspondence to this author at the Department of Surgery, Osaka Medical Center for Cancer and Cardiovascular Diseases, 1-3-3 Nakamichi, Higashinari-ku, Osaka 537-8511, Japan; Tel: 81-6-6972-1181; Fax: 81-6-6981-8055; E-mail: miyashir@biken.osaka-u.ac.jp

#### Indocyanine Green Fluorescence Imaging in Gastric Cancer Surgery

on our experience [11], one advantage of preoperative tracer injection is that it eliminates the time-consuming intraoperative endoscopy, but has the disadvantage of loss of real-time tracing.

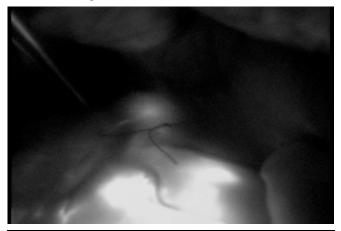

SEKIGAI

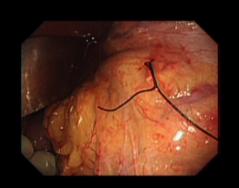

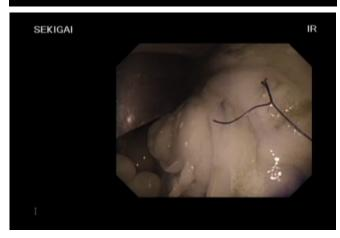

**Fig. (1).** A lymph node hardly recognized by the green color only (middle) or infrared imaging (lower) were easier to identify through dense fat by fluorescent imaging (upper).

### INDOCYANINE GREEN FLUORESCENCE IMAGING IN LAPAROSCOPIC SURGERY

To date, laparoscopic SN biopsy, either by radioactive probe or dye-guided technique, has not been widely accepted [16]. The shine-thorough effect from the injection site seriously restricts the use of laparoscopic gamma probe [17]. Several limitations of the dye-guided method, such as loss of visibility in dense fat and rapid transit of the dye, are more critical in laparoscopic surgery. Due to technical difficulties, there has been no practically suitable laparoscopic ICG fluorescence imaging system until quite recently. Recently, we have completed a preliminary study using a newly developed prototype laparoscopic ICG fluorescence imaging system [18], which overcomes the limitations of the dyeguided SN biopsy. A new report on its use in laparoscopic surgery has been submitted for publication.

### CONCLUSIONS

The ICG fluorescence imaging is a promising technique for SN biopsy with advantages of dye-guided method, which is potentially safer, more convenient, and more cost-effective compared with the radio-guided one. It could simplify the dye-guided method in both open and laparoscopic gastric cancer surgery, and possibly shortens the learning curve, which is one of the most crucial factors in the clinical application of SN concept.

#### ACKNOWLEDGMENT

No potential conflict of interest relevant to this article was reported. We thank Mr. Mitsuharu Miwa for his technical support.

#### REFERENCES

- Morton DL, Wen DR, Wong JH, *et al.* Technical details of intraoperative lymphatic mapping for early stage melanoma. Arch Surg 1992; 127: 392-9.
- [2] Giuliano AE, Kirgan DM, Guenther JM, et al. Lymphatic mapping and sentinel lymphadenectomy for breast cancer. Ann Surg 1994; 220: 391-8.
- [3] Hiratsuka M, Miyashiro I, Ishikawa O, et al. Application of sentinel node biopsy to gastric cancer surgery. Surgery 2001; 129: 335-40.
- [4] Takayama S, Furuhama K, Ohura K, et al. Experimental studies on the usefulness of indocyanine green (ICG) as a lymphatic vital dye (in Japanese). Oyo Yakuri / Pharmacometrics 1980; 19: 603-14.
- [5] Cimmino VM, Brown AC, Szocik JF, et al. Allergic reactions to isosulfan blue during sentinel node biopsy-a common event. Surgery 2001; 130: 439-42.
- [6] Giuliano AE, Jones RC, Brennan M, et al. Sentinel lymphadenectomy in breast cancer. J Clin Oncol 1997; 15: 2345-50.
- [7] Morrow M, Rademaker AW, Bethke KP, et al. Learning sentinel node biopsy: results of a prospective randomized trial of two techniques. Surgery 1999; 126: 714-20.
- [8] Sanidas EE, de Bree E, Tsiftsis DD. How many cases are enough for accreditation in sentinel lymph node biopsy in breast cancer? Am J Surg 2003; 185: 202-10.
- [9] Cox CE, Salud CJ, Cantor A, *et al.* Learning curves for breast cancer sentinel lymph node mapping based on surgical volume analysis. J Am Coll Surg 2001; 193: 593-600.
- [10] Kitai T, Inomoto T, Miwa M, et al. Fluorescence navigation with indocyanine green for detecting sentinel lymph nodes in breast cancer. Breast Cancer 2005; 12: 211-5.
- [11] Miyashiro, I, Miyoshi N, Hiratsuka M, et al. Detection of sentinel node in gastric cancer surgery by indocyanine green fluorescence imaging: Comparison with infrared imaging. Ann Surg Oncol 2008; 15: 1640-3.
- [12] Nimura H, Narimiya N, Mitsumori N. Infrared ray electronic endoscopy combined with indocyanine green injection for detection of sentinel nodes of patients with gastric cancer. Br J Surg 2004; 91: 575-9.
- [13] Ishikawa K, Yasuda K, Shiromizu A, *et al.* Laparoscopic sentinel node navigation achieved by infrared ray electronic endoscopy system in patients with gastric cancer. Surg Endosc 2007; 21: 1131-4.
- [14] Kusano M, Tajima Y, Yamazaki K, et al. Sentinel node mapping guided by indocyanine green fluorescence imaging: a new method for sentinel node navigation surgery in gastrointestinal cancer. Dig Surg 2008; 25: 103-8.

#### 64 The Open Surgical Oncology Journal, 2010, Volume 2

- [15] Tajima Y, Yamazaki K, Masuda Y, *et al.* Sentinel node mapping guided by indocyanine green fluorescence imaging in gastric cancer. Ann Surg 2009; 249: 58-62.
- [16] Kitagawa Y, Fujii H, Mukai M, et al. Current status and future prospects of sentinel node navigational surgery for gastrointestinal cancers. Ann Surg Oncol 2004; 11(Suppl): 242S-244S.

Received: November 11, 2009

Revised: December 23, 2009

[17]

[18]

Oncol 2009; 16: 1721.

Accepted: December 23, 2009

Tonouchi H, Mohri Y, Tanaka K, et al. Laparoscopic lymphatic

mapping and sentinel node biopsies for early-stage gastric cancer: the cause of false negativity. World J Surg 2005; 29: 418-21 Miyashiro I. Reply: High sensitivity of indocyanine green

fluorescence imaging in detection of sentinel node. Ann Surg

© Isao Miyashiro; Licensee Bentham Open.

This is an open access article licensed under the terms of the Creative Commons Attribution Non-Commercial License (http://creativecommons.org/licenses/by-nc/3.0/) which permits unrestricted, non-commercial use, distribution and reproduction in any medium, provided the work is properly cited.