

# CASE REPORT

# ST-Segment Elevation During Treadmill Exercise Test in a Patient without Prior Myocardial Infarction. A Case Report and Literature Review

Vasiliki Katsi<sup>a,\*</sup>, Konstantinos Konstantinou<sup>a</sup>, Antonios Karanasos<sup>a</sup>, Ilias Tolis<sup>a</sup>, Sophia Vaina<sup>a</sup>, Eleftherios Tsiamis<sup>a</sup> and Dimitrios Tousoulis<sup>a</sup>

<sup>a</sup>Department of Cardiology, University of Athens Medical School, Hippokration Hospital, Athens, Greece

**Abstract:** Exercise-induced ST-elevation is extremely uncommon especially in patients without prior myocardial infarction. It is more common among post-infarction patients with Q waves on the resting ECG. In the current case we report a 50-year-old man with a history of chest pain on exertion started four months ago. During the exercise test, ST-elevation was observed in leads II, III, AVF. Coronary angiography revealed significant stenoses in the right coronary artery and left circumflex artery, which were treated with percutaneous coronary intervention. This case highlights the rare finding of exercise-induced ST-elevation and reviews possible mechanisms.

Keywords: ST -elevation, Treadmill exercise test, Coronary angiography, Hypercholesterolemia, ECG, Myocardial infraction.

Article HistoryReceived: March 09, 2019Revised: April 10, 2019Accepted: June 04, 2019	Article History	Received: March 09, 2019	Revised: April 10, 2019	Accepted: June 04, 2019
---	-----------------	--------------------------	-------------------------	-------------------------

# **1. INTRODUCTION**

Exercise stress testing has been regarded as the optimum method for the identification of myocardial ischemia. Nowadays, the method sensitivity as well as, specificity in the confirmation of ischemia has been greatly enhanced both by complying with more standardized protocols and the advance of mechanical equipment [1].

## 2. CASE REPORT

A 50-year-old gentleman presented to outpatient clinic with effort angina starting 4 months ago (Class III Canadian Cardiovascular Society). He had a positive family history of CAD and hypercholesterolemia treated with statins. He was an active smoker, with normal body mass index and no additional cardiovascular risk factors. Resting ECG was normal. Cardiac examination revealed a regular rhythm with no additional heart sounds.

The patient was subjected to treadmill exercise test using the BRUCE protocol. The patient's vital signs were measured prior to the exercise test and were found to be normal (blood pressure: 120/70mmHg; heart rate: 68bpm). During the ninth minute of the test, 2mm ST-elevation was observed in leads II, III, AVF with ST-depression in leads I, AVL (Fig. 1). The patient experienced severe chest pain. The test was immediately stopped and electrocardiographic recording continued during recovery. Blood pressure just before the was 150/80 mmHg and heart rate was 131bpm (8 METs, 91% of maximal age-predicted). During the first three minutes of the recovery, ST-elevation was resolved and the symptoms improved without medical intervention. The patient was transferred to the Cath-lab for urgent coronary angiography.

### **3. DISCUSSION**

Exercise stress testing is being used for more than 6 decades, in order to identify myocardial ischemia. Multiple studies have shown that a cut-off point of 0.1mV (1mm) horizontal or downsloping ST-segment depression has 68% sensitivity and 77% specificity [2]. Exercise-induced STelevation is uncommon, and more commonly occurs in postinfraction patients with pre-existing Q waves on the resting ECG, due to possible reversible ischemia in the peri-infarct area or left ventricular wall motion abnormalities at rest [3]. For patients without previous MI and Q waves on the resting ECG, exercise-induced ST elevation is more unusual. Data from 14,941 exercise stress tests performed in patients with chest pain and without previous MI revealed that ST elevation occurred only in a small percentage (0.78%- 116 patients). Most patients (60.3%) developed ST elevation in stages 1 or 2 of the Bruce protocol. Of those who developed ST-elevation during the exercise phase, all but one persisted during the recovery period. Also, 56 patients terminated the test due to chest pain. All 108 patients, who underwent coronary angiography had at least one severe lesion [4].

<sup>\*</sup> Address correspondence to this author at the Department of Cardiology, University of Athens Medical School, Hippokration Hospital, Athens, Greece; Tel: 00302132088026; E-mail: Vkkatsi@yahoo.gr

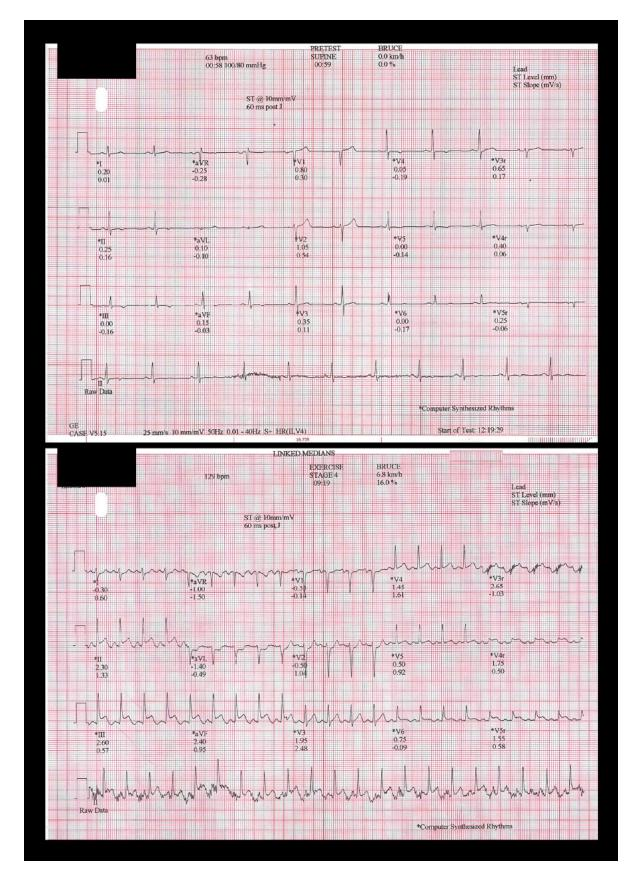

Fig.(1). Exercise treadmill stress test. A. 2 mm ST-elevation in leads II, III, AVF with ST-depression in leads I, AVL during the ninth minute. B. ECG during recovery with ST-elevation resolution.

#### ST-Segment Elevation During Treadmill Exercise Test

Various pathogenetic mechanisms have been suggested regarding ST-elevation during exercise stress test. Data from 6,147 patients without MI who underwent exercise stress test, with only 9 patients demonstrating ST-elevation, concluded that coronary vasospasm was the most common underlying pathology [5]. Recent studies are implicating severe coronary artery stenosis as the mechanism of exercise-induced STelevation. Among 29,002 patients undergoing stress myocardial perfusion imaging, only 39 (0.13%) developed STelevation. Of those, the majority had significant coronary artery disease, 87% had >90% stenosis, and 59% had multi-vessel disease [3]. Murphy J. et al. [4] mentioned that ST segment elevation during stress test is due to severe coronary artery stenoses as an almost exclusive cause and highlighted the worldwide regional differences in aetiology of this finding. Indeed, only one of the patients who enrolled in the study had short-lived ST elevation with exercise that resolved with an increasing workload and may have been attributed to coronary artery spasm [4]. In our case, exercise-induced ST-elevation was due to severe obstruction and not only due to coronary spasm. Although it is unclear whether ECG changes can

identify the culprit artery [3, 6], in our case the culprit lesion co-localized with the ECG changes, in line with observations by Beinart *et al.* [3]

In conclusion, ST-elevation during exercise stress test is rare, but has significant predictive value. Urgent coronary angiography should be performed for further diagnosis and management.

Coronary angiography revealed 80% stenosis in the RCA and 75% stenosis in the left circumflex artery. (Fig. 2) Neither thrombus, nor angiographic evidence of plaque rupture was detected. During coronary angiography, the patient received intracoronary nitrites without improving the angiographic grade of the stenosis. The patient underwent PCI of the RCA lesion using a 3.5x15mm drug eluting stent with good angiographic result and TIMI III flow. The ST-segment elevation improved after coronary angioplasty. The patient remained hemodynamically stable in the coronary care unit without arrhythmia, and was discharged four days later. Echocardiography showed normal left ventricular dimensions with inferior and posterior wall motion abnormalities (ejection fraction 45%).

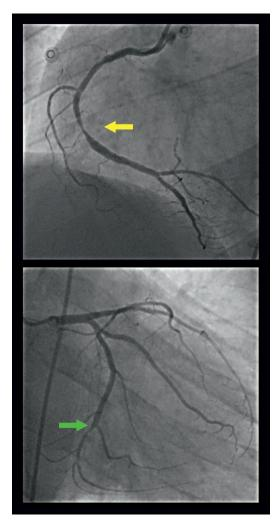

Fig.(2). Coronary angiography. A. Right coronary artery with 80% stenosis. B. Left circumflex with 75% stenosis.

LIST OF ABBREVIATIONS		CONFLICT OF INTEREST		
CAD	=	Coronary Artery Disease	The authors declare no conflict of interest, financial or otherwise.	
ECG	=	Electrocardiography		
RCA	=	Right Coronary Artery	ACKNOWLEDGEMENTS	
TIMI	=	Thrombolysis In Myocardial Infarction	Declared none.	
PCI	=	Percutaneous Coronary Intervention	REFERENCES	
MI	=	Myocardial Infarction		
FTHO	C	APPROVAL AND CONSENT TO	[1]	Bourque JM, Beller GA. Value of exercise ECG for risk stratification in suspected or known CAD in the Era of advanced imaging technologies. JACC Cardiovasc Imaging 2015; 8(11): 1309-21.
ETHICS APPROVAL AND CONSENT TO PARTICIPATE			[http://dx.doi.org/10.1016/j.jcmg.2015.09.006] [PMID: 26563861]	
-		[2] Detrano R, Gianrossi R, Mulvihill D, et al. Exercise-induced ST segment depression in the diagnosis of multivessel coronary disease: A		
Not applicable.			meta analysis. J Am Coll Cardiol 1989; 14(6): 1501-8.	
HUMAN AND ANIMAL RIGHTS		[3]	[http://dx.doi.org/10.1016/0735-1097(89)90388-4] [PMID: 2809010] Beinart R, Matetzky S, Shechter M, <i>et al.</i> Stress-induced ST-segment	
Not applicable.		.,	elevation in patients without prior Q-wave myocardial infarction. Electrocardiol 2008; 41(4): 312-7. [http://dx.doi.org/10.1016/j.jelectrocard.2007.12.005] [PMID: 1849	
CONSENT FOR PUBLICATION			025]	
Wri participa		informed consent was obtained from all the	[4]	Murphy JC, Scott PJ, Shannon HJ, <i>et al.</i> ST elevation on the exercise ECG in patients presenting with chest pain and no prior history of myocardial infarction. Heart 2009; 95(21): 1792-7. [http://dx.doi.org/10.1136/hrt.2008.163691] [PMID: 19570758]
FUNDI	NG		[5]	Hung MJ, Hung MY, Cheng CW, Yang NI, Cherng WJ. Clinical characteristics of patients with exercise-induced ST-segment elevation
Nor	le.			without prior myocardial infarction. Circ J 2006; 70(3): 254-61. [http://dx.doi.org/10.1253/circj.70.254] [PMID: 16501289]

 [http://dx.doi.org/10.1253/cttq], 10.2547 [1 MtD. 1051269]
[6] Longhurst JC, Kraus WL. Exercise-induced ST elevation in patients without myocardial infarction. Circulation 1979; 60(3): 616-29.
[http://dx.doi.org/10.1161/01.CIR.60.3.616] [PMID: 156606]

#### © 2019 Katsi et al.

This is an open access article distributed under the terms of the Creative Commons Attribution 4.0 International Public License (CC-BY 4.0), a copy of which is available at: https://creativecommons.org/licenses/by/4.0/legalcode. This license permits unrestricted use, distribution, and reproduction in any medium, provided the original author and source are credited.