Diving Adaptations of the Cetacean Skeleton

Bruno Cozzi*,¹, Sandro Mazzariol², Michela Podestà³ and Alessandro Zotti⁴

Abstract: The purpose of this review is to focus the attention of researchers on studies that may link bone normal and abnormal physiology and diving conditions in cetaceans. The literature and relative concepts on the locomotory and strainbearing properties of the cetacean skeleton are summarized and former descriptions compared with more recent studies that utilize new devices to study the density and structure of mammalian bones. Data reported suggest that re-evaluation of morphological information accompanied by systemic studies of bone pathology, and application of modern research methods including X-ray densitometric analysis, may yield new insights into the structure of cetacean locomotor system. A number of recent relevant reports indicate that cetaceans may suffer from pressure related damages. An increased knowledge of the skeletal physiology of whales and dolphins may lead to define precisely the vascular or avascular nature of certain cetacean lesions, and ascertain their possible human (sonar)-related pathogenesis.

THE CETACEAN SKELETON

Cetaceans have adapted to marine life through a long process starting in the early Eocene [1] and have reached a degree of bodily transformation unsurpassed among other marine mammals [2]. Their entire life from birth to reproduction and senescence is spent in the water and a return to terrestrial life is not compatible with survival [3]. Of the several profound changes undertaken to adapt to aquatic life, the skeletal modifications were perhaps the first to be observed, analyzed and studied in detail. The early scientific literature on Cetacea contains precise descriptions of the bones of the different genera and families, and the conclusions of those first studies were fundamental for the taxonomy of Cetacea (among the examples of thorough classic studies see [4] and [5]).

Cetaceans are well known for their many skeletal modifications such as telescopic modification of skulls (to create space for the melon or the spermaceti organ and to improve hydrodynamics) and its asymmetry [6]; the large and often flexible rib cage with a minimal sternum; the transformations of the thoracic limbs into flippers [7]; the disappearance of the hind limbs (with the exception of the pelvic remains in all cetaceans and some femoral anlage in Balaenidae) [8] and the changes of the vertebral column with the uniform morphology of the vertebrae; the absence of a sacrum and the presence of hemal arches to tell the end of the lumbar and the beginning of the caudal sectors.

E-mail: bruno.cozzi@unipd.it

MODERN RESEARCH ON THE CETACEAN SKELETON

The research on the cetacean skeleton was perhaps the first to start, and possibly also the first to exhaust its momentum, with the important findings of Slijper [9]. E. J. Slijper (1907-1968) was an outstanding researcher whose accomplishments established the basis of our current concept of functional anatomy of marine mammals, and led to the discoveries of the "momentums of force" of the cetacean spine. His seminal paper [9] described the use of a specially devised formula to calculate the strength of cetacean vertebrae, by multiplying the width for the square of the length. The outcome is a graphic representation in which the strongest sectors of the vertebral column clearly stand out and allow a precise identification of the sites of highest strain and consequently suggests the most powerful muscular insertions.

DeSmet, and more recently Buchholtz, further elaborated the concept and proposed new models for the study of the cetacean vertebral column. The former [10] abolished the division into a lumbar and a caudal sectors, since they are fundamentally impossible to tell apart from the functional point of view. The latter [11, 12] proposed new explanations for the evolution of the spine. Several other Authors in the late XX century contributed to this debate with long and detailed studies of the spine of several species of marine mammals [13-30], sometimes examined using Slijper's formula as a tool for comparison [31-33]. Furthermore, the evolution of the skeleton as a ballast device has been studied in detail in other vertebrates, with some interesting insight into the cetacean skeletal structure [34].

RESEARCH TECHNIQUES ON THE STRUCTURE OF CETACEAN BONES

Research on bone structure, using medical radiological techniques, described the peculiar shape of the long bones of the cetacean arm and forearm, identifying the classical

¹Department of Experimental Veterinary Science, University of Padova, Italy

²Department of Public Health, Comparative Pathology and Veterinary Hygiene, University of Padova, Italy

³Museum of Natural History of Milan, Milan, Italy

⁴Department of Veterinary Clinical Science, Radiology Unit, University of Padova, Italy

^{*}Address correspondence to this author at the Department of Experimental Veterinary Science, University of Padova, Italy;

"hourglass" architecture [35-37]. The absence of a medullar cavity has been extensively discussed and a general consensus was reached with the argument that such a disposition strengthens the resistance of the flipper during fast swimming when the limb is used to steer the animal in motion [38]. The use of modern radiological techniques in cetacean research, derived from the growing availability of the necessary equipment in human and animal hospitals, has lead to further developments. A number of publications in the late eighties and onwards applied X-ray techniques to the study of bone development, with special attention dedicated to the stages of maturation of the bones of the carpus and hand in the flipper [39-51]. Similarly to what already known in humans, ossification of the physeal cartilaginous structures in the wrist follows a precise temporal schedule, which can be thus used for age determination.

A further technological step was accomplished when bone densitometry was recently substituted to conventional X-ray techniques to study age determination in striped and bottlenose dolphins [48, 50]. Deposition of mineral salts was used to devise a temporal sequence in ageing steps, calibrated with results obtained by studying dentine layers in the teeth.

Dual-Energy X-Ray Absorptiometry (DXA) is presently considered the method of choice with which to evaluate bone mineral content (BMC) and bone mineral density (BMD) in human beings, because it allows rapid, non invasive and precise measurements of these parameters in almost any part of the skeleton [52-59]. During a scan, the X-ray source and the detector move together over the subject with the detector measuring the amount of X-rays that pass through the subject. X-rays of two energy levels are attenuated by bone and soft tissue differently. Therefore, the type and amount of tissue scanned can be distinguished using DXA. Specific algorithms in the system software are used to calculate the quantity of bone. However, since DXA converts a threedimensional structure in a two-dimensional image, BMD is measured in an area rather than in a volume and expressed as grams of bone mineral/cm² rather than cm³. Using human protocols adapted according to the size of the scanned subjects, DXA has also been increasingly applied to the study of BMD in both small and large animals [60-65], including cetaceans [48, 50].

Further investigations involving the cetacean skeleton were performed when computed tomography and magnetic resonance were employed to study the head of dead or live dolphins or whales [66]. These powerful technologies were used to gain information on soft tissues located deeply in the body, and specifically mostly aimed at brain anatomy. However bone structures were represented in faithful topographical relationships with the other organs.

PHYSIOLOGICAL ADAPTATIONS TO DIVING

As we stated above, investigations on the nature of the cetacean skeleton were left aside quite a few years ago, except for those analyses that were mandatory to discriminate between well known and potentially new species. Technical progress in cetacean research, facilitated by the use of adhesive tags, opened new research frontiers (for review see [67]). Data on the length and depth of dives, obtained in a number of species [68-73], together with new physiological insights derived from studies on the blood or from comparative research on cetacean or pinniped diving habits, prompted a whole new series of questions and conclusions (for and update see [74, 75]).

Ground-breaking investigations performed in the very last years allowed the applications of gas consumption equations to cetacean diving profiles. Thus the theoretical possibility of bubble formation in the blood was finally considered as an unknown factor for a number of cetacean species, and especially for beaked and sperm whales. The question we now pose is whether the study of the cetacean skeleton, still the easiest body part to obtain from these mammals, may yield hitherto unknown and relevant information on the diving habits and dive-related pathologies of cetaceans. To this effect, we will quickly review the available data described in the literature and examine future perspectives to be potentially developed with the use of updated medical technologies.

BONE DENSITY IN RELATION TO DIVING

Descriptive analyses of the cetacean skeleton available in the literature report exhaustive data on the morphology of bones in the different cetacean families. The transformation of the skeleton to adapt for marine life and locomotion in the liquid environment is therefore apparently well known, and most if not all the problems are apparently solved. But is that really so? A series of recent studies on the nature of cetacean bones, and especially the skull [76, 77] may yield some novel concept and reveal a deeper, more subtle level of adaptation to life in the water.

It is well known that some cetacean bones have a different density than the corresponding bones of terrestrial mammals (for review on the evolution of bone density see [78]). Tympanic bullae, for example, or parts of the rostrum in some beaked whales, have been considered particularly heavy. At least one species, the Blainville's beaked whale Mesoplodon densirostris (Blainville, 1817) derives its name from its heavy, dense rostrum [79, 80]. However, most of the data on bone density were obtained by the application of the Archimedes's principle (passive water displacement), an experimental procedure that gives only general information referred to the whole bone immersed, but can not detail how the calcium salts are distributed within the osseous structure. Our hypothesis is that a closer, updated approach to the study of bone structure may be useful to progress along this line of research. An example may be obtained from a densitometric analysis of the tympanic bullae. If we compare the bullae of a terrestrial and a marine mammal, we may come across some unexpected findings.

New Data on the Tympanic Bulla

We evaluated the bone density of the skull of newborn bovine calves, and the values we obtained for the tympanic bulla varied between 0,307 to 0,444 g/cm². The variation may be due to individual differences, breed or partly even to the quantity of adjacent bony structures that might be included in the scan, i.e. the heavy petrosal part of the temporal bone. This is quite logic since the whole skull is still growing with evident fontanels where sutures are still open. Nevertheless, when we had the chance to evaluate the skull of a 5.8m long newborn fin whale Balaenoptera physalus,

we found it extremely light, and the whole structure could be lifted with one hand with the exception of the tympanic bulla, whose bone density varied from 2,814 (left) to 2,847 g/cm² (right) (Fig. 1), completely out of proportion in respect to the rest of the head. A first tentative conclusion from this example may be that there is a differential rate of growth in the skull of fin whales. On one hand incomplete fusion of the neurocranium repeats the same physiological steps one may expect in terrestrial species. However in cetaceans some specific features may have to develop at a faster rate at fetal stage and reach a high degree of maturity by the time of birth. The reasons for the premature heavy deposition of calcium salts in the tympanic bullae could be possibly related to the immediate need of the newborn animal to fully receive and translate acoustic signals from the surrounding environment, an absolute necessity for orientation in the water. A less dense tympanic bulla would probably simply not be able to function in a medium in which acoustic transmission travels faster than in the air.

But it is not simply the tympanic bulla of cetacean that is heavier than that of a terrestrial relative. The heaviest terrestrial specific (or single) bone structure presently known is that of the equine metacarpus of an adult of brachimorphic breed, but its density is not even comparable to that of the newborn fin whale bulla (1.85 g/cm² vs. 2.8 g/cm², respectively). It is important to specify that the most important inter- and intra-specific factor affecting bone density in terrestrial animals is the body weight [81, 82] that is almost always directly related to age. Moreover, the heaviest part of the mammalian skeleton, using Archimedes's principle, has been hitherto considered the rostrum of the Mesoplodon densirostris, with values reported in the literature of approximately 2.612 to 2.686 g/cm³. We note again here that DXA values are expressed as g/cm² as we explained before, while conventional measurements of density are expressed as g/cm³. Comparisons are meaningful only if using the same scale of reference.

STRESS-STRAIN RELATIONSHIP AND RELATED PATHOLOGY IN THE VERTEBRAL COLUMN

A careful re-examination of the vast amount of relevant references suggests that the application of Slijper's formula may be discussed at the light of the new acquisitions on cetacean diving physiology. As now well known, the heaviest strain in the vertebral column of cetaceans relies on the last lumbar/first caudal vertebrae, with some important differences related to specific anatomical features of the different whale and dolphin families and species. A direct relationship between increased strain and regional blood flow has not been proven for the spine of these species. However, the huge perispinal venous plexus, typical of cetaceans, contains an extensive percentage of the total blood volume. Vertebral vascularization is strongly connected with spinal vascular supply. Several skeletal specimens, present in numerous zoological collections, show that adult (or perhaps old) cetaceans of different species suffer from specific pathological changes in the vertebral sector corresponding to the last lumbar (L7-11) and first caudal elements (Ca 1-4).

Vertebral bony lesions have been diagnosed in many studies [83-88], reporting different pathological changes including spondylitis [89], spondylosis deformans [90, 91], osteomyelitis [92, 93], discospondylitis, and ankilosing spondylarthrosis [94]. In humans and in other mammals (both bipeds and tetrapods), most of these pathological changes are strongly related to the anatomical and physiological conditions of ligament insertions, and, furthermore, traumatic injuries are localized in areas of relatively high mobility. Bone pathologies of the spine are frequently associated to general ailments of the subjects including aging, diabetes, and nutritional imbalances [95, 96], classified as spondylartropathies, and often characterized by hyperostosis, exuberant and slow ossification of perivertebral connective tissues, and bone overgrowth due to an initial degenerative change in the ventral annulus fibrosus. The forming spurs or intervertebral bridges, called osteophytes or spondylophytes, are generally placed at the ventral margin of the interverte-

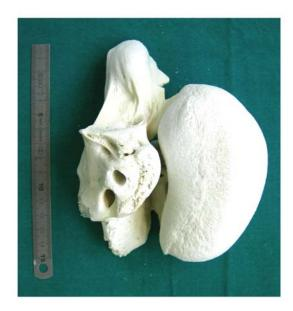

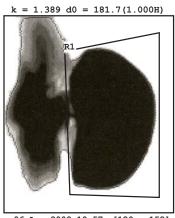

.06.Aug.2008 19:57 [129 x 152] HOLOGIC QDR 1000 (S/N 142) Subregion Spine V4.76

A08060802 Wed 06.Aug.2008 19:39				
Name: balenottera bolla				
Comment	:			
I.D.:		S	ex:	F
S.S.#:		Ethnic:		
ZIPCode	:	Height:		cm
Scan Code: Weight:				kg
BrithDat	te: /	/ A	ge:	-
Physician:				
Image not for dianostic use				
C.F.	1.009	0.997	1.0	000
Region Area		BMC	виг)
	(cm2)	(grams)	(gms/	cm2)
GLOBAL	105.49	247.52	2.3	346
R1	59.89	170.49	2.8	347



Fig. (1). Tympanic bulla of a 5.8m long newborn fin whale *Balaenoptera physalus*. Left, image of the bulla; right, DXA measurement of the same specimen.

bral disk. Sometimes these abnormal bony depositions are associated to other pathological changes, such as chronic, non-suppurative inflammatory reactions involving intervertebral disk tissues, vertebral periostium, ligaments, tendons and enthesis; fibrin deposition and swelling; ossification of intervertebral disk and fusion of the vertebral bodies; and, finally and obviously, trauma-induced bone remodelling processes [94, 97].

Vertebral bone changes in cetaceans may lead to impairments of muscular functionality and pain. In fact, since the spine is the cetacean locomotor organ, with its vertical movements of the tail and flukes, ankylosysis not only causes a decrease in spinal mobility, but also creates vulnerability as a result of a rigid vertebral column that cannot bend or rotate on impact to absorb traumatic stress. The complications of likely spinal pain and vertebral fusion are thus particularly serious for any organism that must swim without an opportunity to rest to allow bone pathology to heal, in contrast to terrestrial mammals [94].

No definite conclusion can be derived by these simple observations. However, systematic methodological studies may quantify the number of skeletons suffering from a definite pathology and establish the percentage of adult animals hit by the phenomenon. As an example, we note here that two out of two skeletons of false killer whales Pseudorca crassidens maintained in Italian Museums of Natural History do suffer from heavy spondylartropathy of the vertebral column in the last lumbar/first caudal section we just described, corresponding to the part sustaining the heaviest load and strain in locomotor efforts (Fig. 2). Similar pathologies of the spine have already been described in this species [98-100], the specific hydrodynamics of which have been investigated in great detail [101, 102]. Whether animals suffering from pathology of the spine are more likely to end up in a Museum because of their relative fragility is a question still unsolved.

POSSIBLE RELATIONSHIP BETWEEN BONE DAM-AGE AND DIVE RELATED PATHOLOGIES

A number of recently published studies reported that bone damages occurred in deep diving cetaceans (especially in the record holding diving species, the sperm whale Physeter macrocephalus) are (or could be) related to barotraumas [103]. Such lesions could be a consequence of decompression sickness (DCS). The concept of barotraumas in marine mammals contradicts the supposed "immunity" of marine mammals to DCS: in fact, most odontocetes are known to have a number of behavioural, physiological, and anatomical features considered adaptive for avoiding this pathological condition [104]. In particular, a paper related to sperm whales [103] described bony lesions to vertebral bodies, chevron bones and flippers suggesting a repeated aseptic avascular osteonecrosis, resulting from the temporary or permanent loss of the blood supply to the bones, perhaps induced by compression, non-fatal gas-emboli or by changes in the coagulation cascade.

An alteration in blood flow may determine ischemic necrosis of the bones, forming microscopic cysts and causing

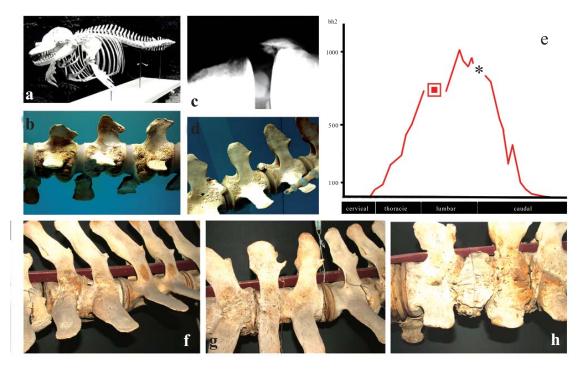

Fig. (2). a: Skeleton of a false killer whale (Pseudorca crassidens) maintained at the Museum of Natural History of Milan (Italy). b, c, d: spondilopathologies of the same specimen; e: Slipper's formula representing momentums of force of the spine of false killer whale (Pseudorca crassidens); bh2 = width (b) multiplied for the square of the length (h); boxed square: vertebrae damaged during necropsy but not pathological; asterisk: pathological vertebrae. f, g, h: pathological or fused vertebrae of a false killer whale (Pseudorca crassidens) maintained at the "G. Doria" Museum of Natural History of Genova (Italy). c: courtesy of Prof. Mauro Di Giancamillo, Department of Veterinary Clinical Sciences of the University of Milan (Italy); f-h: courtesy of Dr. Roberto Poggi, "G. Doria" Museum of Natural History of Genova (Italy).

the bone to collapse. If the process involves bone areas near a joint, it often leads to a collapse of the joint surface. Progressive and erosive remodelling processes of the bone tissue seem to be the natural consequences of this variety of pathological change, defined "dysbaric", and induce periostial overgrowth and the formation of spurs close to articular surfaces. The exact pathogenesis of these lesions related to decompression problems are not yet fully understood: gas bubbles arising from supersaturated tissues, fat emboli coming from damaged bone marrow tissues and intravascular coagulation are the main hypotheses.

Gas Bubble Formation

In cetaceans, supersaturated soft tissues have been proposed as possible main sources of gas bubbles responsible of possible vascular damages in bone tissues. When a breathholding human diver or a marine mammal remains at depth for an extended period of time, the dissolved gas concentration within its body fluids can significantly increase from the sea-level value of 100% to a higher equilibrium value. Using dive profiles of dolphins and whales and some simple gas diffusion laws to calculate the expected "intramuscular nitrogen tension", levels approaching 300% saturation are reported. The supersaturation of soft tissues is a predisposing condition for microscopic bubbles nuclei formation with their subsequent growth to macroscopic size. Nucleation could be caused by sudden behavioural changes when cetaceans are subjected to high-intensity acoustic pulses. Rapid surfacing from a deep dive may lead to DCS for the alteration of the decompressive diving profile.

In addition, analogously to humans, abnormal extended activity resulting from sonar disturbance may induce decompression sickness in marine mammals [105, 106]. The first reports of the possible correlation between strandings with DCS symptoms and anthropogenic sonar signals were published recently [107-109] and described a condition similar to DCS, called fat and gas embolic syndrome. Fat emboli in lung vessels associated with gas bubbles and related cavityinduced lesions were found in beaked whales and other deep-diving cetaceans stranded in the Canary Islands and along the British coasts. It was hypothesized that those pathological findings where caused by changes in diving behavior of Ziphiids trying to avoid sonar exposure and thus making themselves susceptible to an increased risk of DCS [110]. The direct influence of acoustic fields was also suggested as a possible motive for the formation and growth of bubbles in supersaturated soft tissues by rectified diffusion. If a sound pulse of moderate amplitude impinges on a diver or a marine mammal at depth, then the pressure fluctuates about the at-depth ambient pressure and any pre-existing bubble will be driven into radial oscillation [111].

Breath-Holding Dives and Decompression Sickness in Marine Mammals and Humans

Proposing hypotheses on the possible pathogenesis of pathological changes related to breath-hold dives and due to sonar activities in cetaceans is easier for most of the soft tissues, generally considered "fast" tissues in gas exchanges with blood (for recent models of bubble formation in marine mammals, see [106, 112]). On the other hand, the so-called "slow" tissues, including bone, are the last to be saturated during SCUBA (Self Contained Underwater Breathing Ap-

paratus, a shortening generally used to indicate tank diving) diving and therefore generally considered risk-free in human breath-holding dives. In a breath-hold dive, theoretical calculations set the human limit (for a 70 kg individual with a total lung capacity of 5.5 L and a PA_{O2} of 16.0 kPa=120 mmHg) to a maximum of 1996 ml of oxygen store, divided among 820 ml of lung store, 880 ml in the blood, 240 ml of myoglobin store and 56 ml in solution in tissues [113]. These stores correspond, according to the reference, to an approximate duration of 6.5 minutes of breath-holding activities with a mean consumption of 300mlO₂/min.

Although it is widely known that human record breathholding dives may last much longer if the diver is immersed in water but stands still, we may consider that even a hypothetical duration of the dive longer than 6.5 minutes should obviously not prompt the condition for bone gas saturation. Even considering the increased alveolar pressure reached during human dives (607.8 kPa= 4560 mmHg at a depth of 50 msw maintaining the parameters described above), risks for "slow" tissue involvement are very low or non-existing. In fact, most of the possible risks involved in human breathhold activities are linked to increased arterial pressure (especially in the thorax) and to the incidence of arrhythmias during the first minute of activity, a series of events worsened by relatively cold water (25 °C). We know that, due to several physiological factors, including extreme bradycardia [114], the balance between modified cardiac output and vasoconstriction is well achieved in diving mammals, in which arterial pressure does not peak during the dive: nevertheless the basic laws of gas physics remain valid. Possible incidence of decompression sickness in human breath-hold divers is in fact due to the eventual passage of air into the arterial system as a consequence of increased alveolar nitrogen pressure during descent to great depths and its reverse expansion during ascent.

Even if barotraumas and arterial gas embolism are reported in human breath-hold divers [115], the low volume of air in the human lungs and the relative shortness of the dive make it impossible to involve "slow" tissues in breath-hold decompression sickness. A series of pioneer experiments performed in the seventies [116] demonstrated that the lungs of bottlenose dolphins collapse at 70 msw, thus limiting the possibilities of nitrogen uptake (see also [67]). The peculiar structure and behavior of the cetacean trachea also contributes to resist the environment pressure without damages [117, 118]. Interestingly, the detailed literature relative to human breath-hold related pathologies indicate that possible dysbaric problems are increased if a) the surface interval between a series of repetitive dives is short; and b) descent and ascent are aided by electrically operated vehicles, and thus fast. Both conditions should be adequately compared to dive profiles of several beaked whales: diving times of these mammals are much longer than those of human beings and thus the diffusion of nitrogen into blood and tissues possibly

It is also necessary to consider the rate between ascend and descend times as another important variable: deepdiving cetaceans usually show a slower ascent speed or, at least the same speed as in the descent, to allow nitrogen dissolved in blood and tissues to pass into alveolar air. If this rate changes and ascension is much faster, part of the nitrogen dissolved is not able to return to air, thus predisposing for tissue supersaturation. Furthermore, it now appears evident that some repetitive shallow dive profiles may be dangerous for deep-diving species [110].

Another interesting observation, somewhat lost in the older medical literature, is that, in humans, blood drawn immediately after a breath-holding dive to 27 msw followed by a rapid ascent contains foam, a condition that disappears when venipuncture is performed 10 seconds after reaching the surface [119]. Taking examples and calculations drawn from the human medical literature and applying them to cetacean diving physiology is of course risky and faulty. However, no mammals has been so extensively studied as humans, and so speculation may be attempted for tentative discussion and explanation of cetacean pathologies. If SCUBA breathing saturates "slow" tissues (including bone marrow) with a 3 to 8 hour half-life, can we suppose that an intrathoracic or alveolar pressure capable of inducing a similar condition may take place during a 60 min dive below 1,400msw in a beaked or sperm whale? In fact the biological effects of pressure are well known at the molecular and cellular level [120], but no direct effect can be reported on the skeleton.

To date, the mechanism that leads to the formation of bubbles in the bone marrow of SCUBA divers is not fully understood, and presently tentatively related to a rise in marrow cavitary pressure, a prelude to dysbaric osteonecrosis. According to this hypothesis, an increase in pressure in marrow adipocytes breaks and releases tissue fragments that may obstruct atrial vessels [121]. A necessary condition for this pathology to initiate is an increase in marrow pressure without an adequate decompression time. If we apply the theory to cetaceans, we are once more faced with the difficulty of explaining a potentially dangerous local pressure rise. The presence of slow blood flow and large local venous compartments with relatively small outlets may increase the chances of dysbaric osteonecrosis. We may consider that the cetacean spinal chord is surrounded by an imposing network of veins, and that may constitute a predisposing factor. The debate whether a true dysbaric osteonecrosis is present in cetaceans (for doubts see [122, 123]), and whether the nature of the pathology could be avascular, is quite recent and the question is far from being solved. We may note here that, whatever future data may prove true, damages of the cetacean skeleton do indicate a suffering specifically related to their peculiar environment.

CONCLUSIONS

The findings in this brief review suggest that the systemic study of bone pathology, and the application of modern methods including DXA scans, may yield new insights into the structure of cetacean locomotor system and even help us to understand how these mammals stand the tremendous pressure they encounter during the dive. It is also possible that an increased knowledge of the skeletal physiology of whales and dolphins may lead us to define the vascular or avascular nature of some fascinating lesions of these mammals, and ascertain their possible human (sonar)-related pathogenesis.

ACKNOWLEDGEMENTS

We wish to thank Prof. Mauro Di Giancamillo, of the Department of Veterinary Clinical Sciences of the University

of Milan (Italy), and Dr. Roberto Poggi, Director of the "G. Doria" Museum of Natural History of Genova (Italy), for kindly allowing us to use their images of pathological spines. We also wish to thank Dr. Giuseppe Notarbartolo di Sciara and Dr. Simone Panigada of Tethys Research Institute, and CMAS Instr. Danilo Dassi for their useful suggestions on the manuscript.

REFERENCES

- Uhen MD. Evolution of marine mammals: back to the sea after 300 million years. Anat Rec 2007; 290: 514-22.
- Reidenberg JS. Anatomical adaptations of aquatic mammals. Anat Rec 2007: 290: 507-13.
- Berta A, Sumich JL. In: Berta A, Sumich JL, Ed. Marine Mammals: Evolutionary Biology. San Diego: Academic Press 1999; pp.
- Flower WH. On the osteology of the cachalot or spem whale (Physeter macrocephalus). Trans Zool Soc Lond 1869; 6: 309-372, 55-
- [5] Beneden MPJ van, Gervais P. Ostéographie des Cétacés vivants et fossiles. Berthrand, Paris; Atlas, 64 tavv. (1868-1879); texte: VIII+634 (1880). 1868-1880.
- McLeod CD, Reidenberg J, Weller M, et al. Breaking symmetry: [6] the marine environment, prey size, and the evolution of asymmetry in cetacean skulls. Anat Rec 2007; 290(6): 539-45.
- Cooper LN, Berta A, Dawson SD, Reidenberg JS. Evolution of hyperphalangy and digit reduction in the cetacean manus. Anat Rec 2007; 290: 654-72.
- Thewissen JGM, Cohn MJ, Stevens LS, Bajpal S, Heyning J, Horton Wejr. Developmental basis for hind-limb loss in dolphins and origin of the cetacean bodyplan. Proc Natl Acad Sci USA 2006; 103: 8414-8.
- [9] Slijper EJ. Comparative biologic-anatomical investigations on the vertebral column and spinal musculature of mammals. Kon Ned Akad Wet Verh 1946; 42: 1-128.
- [10] De Smet WMA. In: Harrison RJ, Ed. Functional Anatomy of Marine Mammals. London: Academic Press 1977a; Vol. 3: pp. 59-80.
- [11] Buchholtz EA, Schur SA. Evolution of vertebral osteology in Delphiniidae (Cetacea). Zool J Linn Soc Lond 2004; 140: 383-401.
- Buchholtz EA. Modular evolution of the cetacean vertebral col-[12] umn. Evol Dev 2007; 9: 278-89.
- [13] Omura H. Osteological study of the little piked whale from the coast of Japan. Sci Rep Whales Res Inst 1957; 12: 1-21.
- Omura H. A systematic study of the hyoid bones in the baleen whales. Sci Rep Whales Res Inst 1964; 18: 149-70.
- Omura H. A comparison of the size of vertebrae among some species of the baleen whales with special reference to whale movements. Sci Rep Whales Res Inst 1971; 23: 61-9.
- Omura H. An osteological study of the Cuvier's beaked whale, Ziphius cavirostris, in the Northwest Pacific. Sci Rep Whales Res Inst 1972; 24: 1-34.
- Omura H. Osteological study of the Minke whale from the Antarc-[17] tic. Sci Rep Whales Res Inst 1975; 27: 1-36.
- [18] Paulus M. Étude sur deux Globicéphales noirs (Globicephala melaena Traill 1809) échoués sur les cotes des Bouches-du-Rhone et du Var (Collection du Muséum de Marseille). Bull Mus Hist Nat Mars 1960: 20: 45-52.
- [19] Paulus M. Étude ostéographique et ostéometrique sur un Ziphius cavirostris G. Cuvier, 1823 échoué a Marseille-Estaque en 1879. Bull Mus His Nat Mars 1962; 22: 17-48.
- Paulus M. Étude ostéographique et ostéometrique sur un Pseudorque (Pseudorca crassidens Owen 1846), capturé au large de Portde-Bouc (Bouches-du-Rhone) en novembre 1948 (Collection du Muséum de Marseille). Bull Mus His Nat Mars 1963; 23: 29-67.
- [21] Paulus M. Étude ostéographique et ostéometrique sur duex Grampus griseus G. Cuvier 1812, èchoués au Brusc (Var) en 1887 et 1895. Bull Mus His Nat Mars 1964; 24: 81-120.
- Paulus M. Les Balénoptères de la Méditerranée. Bull Mus His Nat Mars 1966; 26: 117-31.
- Omura H, Nishiwaki M, Ichihara T, Kasuya T. Osteological note of [23] a sperm whale. Sci Rep Whales Res Inst 1962; 16: 35-45.
- [24] Omura H, Ichihara T, Kasuya T. Osteology of pigmy blue whale with additional information on external and other characteristics. Sci Rep Whales Res Inst 1970; 22: 1-27.

- [25] Tomilin AG. Cetacea. In: Heptner VG, Ed. Mammals of the U.S.S.R. and Adjacent Countries, Israel Program of Scientific Translations, Jerusalem: XXII + 756, Vol. IX, pp. 1967.
- [26] Nishiwaki M, Kasuya T. Osteological note of an Antarctic sei whale. Sci Rep Whales Res Inst 1971; 23: 83-9.
- [27] Ogden JA, Lee KE, Conlogue GJ, Barnett JS. Prenatal and postnatal development of the cervical portion of the spine in the shortfinned pilot whale *Globicephala macrorhyncha*. Anat Rec 1981c; 200: 83-94.
- [28] De Buffrenil V, Collet A. Données méthodologiques sur l'emploi de la méthode squelettochranologique chez le dauphin commun (*Delphinus delphis* L.). Ann Sci Nat Zool 1983; 5: 269-85.
- [29] Ito H, Miyazaki N. Skeletal development of the striped dolphin (Stenella coeruleoalba) in Japanese waters. J Mammal Soc Jpn 1990: 14: 79-96.
- [30] Crovetto A. Etude ostéométrique et anatomo-functionelle de la colonne vertebrale chez les grands Cétacés. Invest Cet 1991; 23: 7-189
- [31] Cagnolaro L. Lo scheletro di Balaenoptera physalus (L) esposto al Museo civico di storia naturale di Milano. Studio osteometrico (Cetacea Balaenopteridae). Nat Soc Ital Sci Nat Museo Civ Stor Nat Milano 1977; 68: 33-64.
- [32] Cagnolaro L, Notarbartolo di Sciara G. Su di uno scheletro di Balaenoptera edeni Anderson, 1878 spiaggiato sulle coste caraibiche del Venezuela (Cetacea Balaenopteridae). Nat Soc Ital Sci Nat Museo Civ Stor Nat Milano 1979; 70: 265-74.
- [33] Cozzi B. Osservazioni sulla morfologia della colonna vertebrale nei cetacei. Atti Soc Ital Sci Nat Museo Civ Stor Nat Milano 1981; 122: 225-35.
- [34] Taylor MA. Functional significance of bone ballast in the evolution of buoyancy control strategies by aquatic tetrapods. Hist Biol 2000; 14:15-31.
- [35] Felts WJL, Spurrell A. Structural orientation and density in cetacean humeri. Am J Anat 1965; 116: 171-203.
- [36] Felts WJL, Spurrell FA. Some structural and developmental characteristics of cetacean (Odontocete) radii. A study of adaptive osteogenesis. Am J Anat 1966; 118: 103-34.
- [37] De Buffrenil V, Schoevaert D. On how the periosteal bone of the delphinid humerus become cancellous: ontogeny of a histological specialization. J Morphol 1988; 198: 149-64.
- [38] Benke H. Investigations on the osteology and functional morphology of the flipper of whales and dolphins. Invest Cet 1993; 24: 9-252.
- [39] Felts WJL. Some Functional and Structural Charactreistics of Cetacean Flippers and Flukes. In: Norris KS, Ed. Whales, Dolphins and Porpoises. Berkeley: University of California Press 1966; pp. 255-76
- [40] Ogden JA, Conlogue GJ, Rhodin AG. Roentgenographic indicators of skeletal maturity in marine mammals (Cetacea). Skeletal Radiol 1981b; 7: 119-23.
- [41] Cozzi B, De Francesco I, Cagnolaro L, Leonardi L. Radiological observations on the skeletal devlopment in fetal and newborn specimens of *Delphinus delphis* L. and *Stenella coeruleoalba* (Meyen) Atti Soc Ital Sci Nat Museo Civ Stor Nat Milano 1985; 126: 120-36.
- [42] Calzada N, Aguilar A. Flipper development in the Mediterranean striped dolphin (*Stenella coeruleoalba*). Anat Rec 1996; 245: 708-14.
- [43] Calzada N, Aguilar A, Lockyer C, Grau E. Pattern of growth and physical maturity in the Western Mediterranean striped dolphin (Stenella coeruleoalba) (Cetacea: Odontoceti). Can J Zool 1997; 75: 632-37.
- [44] Sedmera D, Misek I, Klima M. On the development of cetacean extremities: I. Hind limb rudimentation in the spotted dolphin (Stenella attenuata). Eur J Morphol 1997a; 35: 25-30.
- [45] Sedmera D, Misek I, Klima M. On the development of cetacean extremities: II. Morphogenesis and histogenesis of the flippers in the spotted dolphin (*Stenella attenuata*). Eur J Morphol 1997b; 35: 117-23
- [46] DiGiancamillo M, Rattegni G, Podestà M, Cagnolaro L, Cozzi B, Leonardi L. Postnatal ossification of the thoracic limb in striped dolphin (*Stenella coeruleoalba*) (Meyen, 1833) from the Mediterranean sea. Can J Zool 1998; 76: 1286-93.
- [47] Podestà M, Rattegni G, Leonardi L, Cagnolaro L, Cozzi B, Di Giancamillo M. Criteri per la determinazione dell'età sulla base dello sviluppo scheletrico dell'arto toracico in Stenella coer-

- uleoalba (Meyen, 1833) del Mediterraneo. Nat Soc Ital Sci Nat Museo Civ Stor Nat Milano 2001; 90: 159-62.
- [48] Guglielmini C, Zotti A, Bernardini D, Pietra M, Podestà M, Cozzi B. Bone density of the arm and forearm as an age indicator in specimens of stranded striped dolphins (*Stenella coeruleoalba*). Anat Rec 2002; 267: 225-30.
- [49] Galatius A, Andersen RMBE, Haugan B, Langhoff HE, Jespersen A. Timing of epiphyseal development in the flipper skeleton of the harbour porpoise (*Phocoena phocoena*) as an indicator of paedomorphosis. Acta Zool (Stockholm) 2006; 87: 77-82.
- [50] Butti C, Corain L, Cozzi B, et al. Age estimation in the Mediterranean bottlenose dolphin *Tursiops truncatus* (Montagu, 1821) by bone density of the thoracic limb. J Anat 2007; 211: 639-46.
- [51] Stockin KA, Wiseman N, Hartman A, Moffat N, Roe WD. Use of radiography to determine age class and assist with the post-mortem diagnostics of a Bryde's whale (*Balaenoptera brydei*). N Z J Mar Fresh Res 2008; 42: 307-13.
- [52] O'Malley M, Kenrick AJ, Sartoris DJ. Axial bone density in rheumatoid arthritis: comparison of dual-energy projection radiology and dual-photon absorptiometry. Radiology 1989; 170: 501-5.
- [53] Genant HK, Faulkner KG, Gluer CC. Measurement of bone mineral density: current status. Am J Med 1991; 91(Suppl 5B): 49S-53S.
- [54] Johnson J, Dawson-Hughes B. Precision and stability of dualenergy X-ray absorptiometry measurements. Calcif Tissue Int 1991; 49: 174-8.
- [55] Ammann P, Rizzoli R, Slosman D, Bonjour JP. Sequential and precise in vivo measurement of bone mineral density in rat using dual-energy X-ray absorptiometry. J Bone Miner Res 1992; 7: 311-
- [56] Mazess R, Chesnut CH, McClung M, Genant H. Enhanced precision with Dual-Energy X-ray Absoprtiometry. Calcif Tissue Int 1992; 51: 14-7.
- [57] Taaffe DR, Lewis B, Marcus R. Quantifying the effect of hand preference on upper limb bone mineral and soft tissue composition in young and elderly women by dual-energy X-ray absorptiometry. Clin Physiol 1994; 14: 393-404.
- [58] Rozenberg S, Vandromme J, Neve J, et al. Precision and accuracy of in vivo bone mineral measurement in rats using dual-energy Xray absorptiometry. Osteoporosis Int 1995; 5: 47-53.
- [59] Williams-Russo P, Healey JH, Szatrowski TP, Schneider R, Paget SK, Scwartzberg P. Clinical reproducibility of dual-energy X-ray absorptiometry. J Orthop Res 1995; 13: 250-7.
- [60] Markel MD, Sielman E, Bogdanske JJ. Densitometric properties of long bones in dogs as determined by use of dual-energy X-ray absorptiometry of canine femurs with and without fracture fixation devices. Am J Vet Res 1994; 55: 1750-6.
- [61] Grier SJ, Turner AS, Alvis MR. The use of Dual-Energy X-ray absorptiometry in animals. Invest Radiol 1996; 31: 50-62.
- [62] Muir P, Markel MD. Geometric variables and bone mineral density as a potential predictors for mechanical properties of the radius of greyhounds. Am J Vet Res 1996; 57: 1094-7.
- [63] Zotti A, Rizzi C, Chiericato G, Bernardini D. Accuracy and precision of dual-energy X-ray absorptiometry for ex vivo determination of mineral content in turkey poult bones. Vet Radiol Ultrasound 2003; 44: 49-52.
- [64] Zotti A, Caldin M, Vettorato E, Ferrari V, Cavicchioli L, Bernardini D. Bone mineral density in two boxer dogs affected by moderate to end-stage chronic renal failure. Vet Res Commun 2006; 30(Suppl 1): 337-9.
- [65] Isola M, Zotti A, Carnier P, Baroni E, Busetto R. Dual-energy X-ray absorptiometry in canine Legg-Calvé-Perthes disease. J Vet Med A Physiol Pathol Clin Med 2005; 52: 407-10.
- [66] Soldevilla MS, McKenna MF, Wiggins SM, Shadwick RE, Cranford TW, Hildebrand JA. Cuvier's beaked whale (*Ziphius cavirostris*) head tissues: physical properties and CT imaging. J Exp Biol 2005; 208: 2319-32.
- [67] Ponganis PJ, Kooyman GL, Ridgway SH. Comparative diving physiology In: Brubank AO, Neuman TS, Eds. Bennet and Elliott's Physiology and Medicine of Diving. Edinburgh: Saunders-Elsevier Science 2003; pp. 211-26.
- [68] Panigada S, Zanardelli M, Canese S, Jahoda M. How deep can baleen whales dive? Mar Ecol Prog Ser 1999; 187: 309-11.
- [69] Baird RW, Webster DL, MsSweeney DJ, Ligon AD, Schorr GS, Barlow J. Diving behaviour of Cuvier's (Ziphius cavirostris) and

- Blainville's (Mesoplodon densirostris) beaked whales in Hawai'i. Can J Zool 2006; 84: 1120-28.
- [70] Johnson M, Madsen PT, Zimmer WMX, Aguilar De Soto N, Tyack PL. Foraging Blainville's beaked whales (Mesoplodon densirostris) produce distinct click types matched to different phases of echolocation. J Exp Biol 2006; 209: 5038-50.
- [71] Tyack PL, Johnson M, Aguilar De Soto N, Sturlese A, Madsen PT. Extreme diving of beaked whales. J Exp Biol 2006; 209: 4238-53.
- [72] Watwood SL, Miller PJO, Johnson M, Madsen PT, Tyack PL. Deep-diving foraging behaviour of sperm whales (Physeter macrocephalus). J Anim Ecol 2006; 75: 814-25.
- [73] Aguilar de Soto N, Johnson MP, Madsen PT, et al. Cheetas of the deep sea: deep foraging sprints in short-finned pilot whales off tenerife (Canary Islands). J Anim Ecol 2008; 77: 936-47.
- Fahlman A, Olszowka A, Bostrom B, Jones DR. Deep diving mammals: dive behavior and circulatory adjustments contribute to bends avoidance. Respir Physiol Neurobiol 2006; 153: 66-77.
- [75] Kooyman GL. Mysteries of adaptation to hypoxia and pressure in marine mammals. The Kenneth S. Norris lifetime achievement award lecture. Mar Mamm Sci 2006; 22: 507-26.
- [76] Cranford TW, Krsyl P, Hildebrand JA. Acoustic pathways revealed: simulated sound transmission and reception in Cuvier's beaked whale (Ziphius cavirostris). Bioinspir Biomim 2008a; 3:
- Cranford TW, McKenna MF, Soldevilla MS, et al. Anatomic ge-[77] ometry of sound transmission and reception in Cuvier's beaked whale (Ziphius cavirostris). Anat Rec 2008b; 291: 353-78.
- [78] Gray NM, Kainec K, Madar S, Tomko L, Wolfe S. Sink or swim? Bone density as mechanism for buoyancy control in early cetaceans. Anat Rec 2007; 290: 638-53.
- De Buffrenil V, Zylberberg L, Traub W, Casinos D. Structural and [79] mechanical characteristics of the hyperdense bone of the rostrum of Mesoplodon densirostris (Cetacea, Ziphiidae): summary of recent observations. Hist Biol 2000; 14: 57-65.
- [80] McLeod CD. Possible functions of the ultradense bone in the rostrum of Balinville's beaked whale (Mesoplodon densirostris). Can J Zool 2002; 80:178-84.
- [81] Zotti A, Isola M, Sturaro E, Menegazzo L, Piccinini P, Bernardini D. Vertebral mineral desnity measured by dual-energy X-ray absorptiometry (DEXA) in a group of healthy Italian boxer dogs. J Vet Med A Physiol Pathol Clin Med 2004a; 51: 254-8.
- [82] Zotti A, Selleri P, Carnier P, Morgante M, Bernardini D. Relationship between metabolic bone disease and bone mineral density measured by dual-energy X-ray absorptiometry in the green iguana (Iguana iguana). Vet Radiol Ultrasound 2004b; 45: 10-6.
- [83] De Smet WMA. The fate of old bottle-nosed dolphins, Tursiops truncatus, in nature as revealed by the condition of their skeletons. Aquat Mamm 1977b; 5: 78-86.
- [84] Ogden JA, Conlogue GJ, Light TR, Sloan TR. Fractures of the radius and ulna in a skeletally immature fin whale. J Wildlife Dis 1981a; 17: 111-6.
- [85] Carnel L, Duguy R. Les Fractures Osseuses Chez les cetaces. Conseil International pour l'Exploration de la Mer: 74ème réunion statutaire, Copenhague; C.M. 1986/N: 7, Comite des Mammiferes Marins 1986; p. 7.
- Kompanje EJO. Differences between spondyloosteomyelitis and [86] spondylosis deformans in small odontocetes based on museum material. Aquat Mamm 1995; 21: 199-203.
- Patterson RA, Van Dyck SM. Perinatal skeletal injuries in two [87] balaenopterid whales. Mem Queensl Mus 1996; 39: 333-7.
- [88] Siebert U, Weiss R, Lick R, Sonntag RP, Benke H, Frese K. Pathology of the skeletal system of cetaceans from German waters of the North and Baltic Seas. Eur Res Cetaceans 1997; 10: 266-7.
- [89] Felix F, Haase B, Aguirre WE. Spondylitis in an humpback whale (Megaptera novaeanglie) from the southeast Pacific. Dis Aquat Organ 2007; 75: 259-64.
- Patterson RA. Spondylitis deformans in a Bryde's whale [90] (Balaenoptera edeni Anderson) stranded on the southern coast of Queensland. J Wildilife Dis 1984; 20: 250-2.
- [91] Kinze CC. Note on the occurence of spondylitis deformans in a sample of harbour porpoises (Phocoena phocoena) taken in Danish waters. Aquat Mamm 1986; 15: 80-3.
- [92] Morton B. Osteomyelitis (pyogenic spondylitis) of the Spine in a dolphin. J Am Vet Med Ass 1978; 173: 1119-20.

- [93] Alexander JW, Solangi MA, Reigel LS. Vertebral osteomyelitis and suspected diskospondylitis in an Atlantic Bottlenose Dolphin (Tursiops truncatus). J Wild Dis 1989; 25: 118-21.
- [94] Sweeny MM, Price JM, Jones GS, et al. Spondylitic changes in long-finned pilot whales (Globicephala melas) stranded on Cape Cod, Massachusetts, USA, between 1982 and 2000. J Wildlife Dis 2005; 41: 717-27.
- [95] Lagier R. Comparative pathology of vertebral hyperostosis. Rev Rhum Mal Osteorartic 1979; 46: 467-73.
- [96] Lagier R. Spinal hyperostosis in comparative pathology. A useful approach to the concept. Skeletal Radiol 1989; 18: 99-107.
- [97] Jubb KVF, Kennedy PC, Palmer N. In: Jubb KVF, Kennedy PC, Palmer N, Eds. Pathology of Domestic Animals. Boston, Massachusetts: Academic Press, 1992; pp. 100-25.
- Staeger KE, Reeder WG. Occurrence of the false killer whale Pseudorca on the Californian coast. So Calif Acad Sci 1951; 50:
- [99] Baird RW, Langelier KM, Stacey PJ. Stranded whale and dolphin program of B.C. Br Columb Vet Med Assoc Wildlife Vet Rep 1988; 1: 9-12.
- [100] Baird RW, Langelier KM, Stacey PJ. First records of false killer whales (Pseudorca crassidens) in Canada. Can Field-Nat 1989; 103: 368-71.
- [101] Slijper EJ. Pseudorca crassidens (Owen). Ein Beitrag zur vergleichenden Anatomie der Cetaceen. Zool Meded 1939; 21: 241-366.
- Purves PE, Pilleri G. The Functional Anatomy and General Biol-[102] ogy of Pseudorca crassidens (Owen) with a Review of the Hydrodynamics and Acoustics in Cetacea. Invest Cet 1978; 9: 67-227.
- [103] Moore MJ, Early GA. Cumulative sperm whale bone damage and the bends. Science 2004; 306: 2215.
- Rommel SA, Costidis AM, Fernandez A, et al. Elements of beaked [104] whale anatomy and diving physiology and some hypothetical causes of sonar-related stranding. J Cetacean Res Manag 2006; 7:
- Crum LA, Mao Y. Acoustically enhanced bubble growth at low frequencies and its implications for human diver and marine mammal safety. J Acoust Soc Am 1996; 99: 2898-907.
- [106] Crum LA, Bailey MR, Guan J, et al. Monitoring bubble growth in supersaturated blood and tissue ex vivo and the relevance to marine mammal bioeffects. Acoust Res Lett Online 2005; 6: 214-20.
- [107] Jepson PD, Arbelo M, Deaville R, et al. Gas-bubble lesions in stranded cetaceans. Nature 2003; 425: 575.
- [108] Fernandez A, Edwards JF, Rodriguez F, et al. "Gas and fat embolic syndrome" involving a mass stranding of beaked whales (Family Ziphiidae) exposed to anthropogenic sonar signals. Vet Pathol 2005; 42: 446-57.
- [109] Aguilar Soto N, Johnson M, Madsen PT, Tyack PL, Bocconcelli A, Borsani JF. Does intense ship noise disrupt foraging in deep-diving Cuvier's beaked whales (Ziphius cavirostris)? Mar Mamm Sci 2006; 22: 690-9.
- [110] Zimmer WMX, Tyack PL. Repetitive shallow dives pose decompression risk in deep-diving beaked whales. Mar Mamm Sci 2007; 23: 888-925.
- [111] Houser DS, Howard R, Ridgway S. Can diving-induced tissue nitrogen supersaturation increase the chance of acoustically driven bubble growth in marine mammals? J Theor Biol 2001; 213: 183-
- Saunders KJ, White PR, Leighton TG. Models for Predicting Ni-[112] trogen Tensions in Diving Odontocetes. European Cetacean Society, 22nd Annual Conference 2008; Vol. A13: p. 88.
- [113] Ferrigno M, Lundgren CE. In: Brubank AO, Neuman TS, Eds. Bennet and Elliott's Physiology and Medicine of Diving. Edinburgh: Saunders-Elsevier Science 2003; pp. 153-80.
- [114] Noren SR, Cuccurullo V, Williams TM. The development of diving bradycardia in bottlenose dophins (Tursiops truncatus). J Comp Physiol B 2004; 174: 139-47.
- [115] Magno L, Lundgren CEG, Ferrigno M. Neurological problems after breath-hold diving. Undersae hyperb Med 1999; 26(Suppl):
- Ridgway SH, Howard R. Dolphin lung collapse and intramuscular [116] circulation during free diving: evidence from nitrogen washout. Science 1979; 206: 1182-3.
- Cozzi B, Bagnoli P, Acocella F, Costantino ML. Structure and biomechanical properties of the trachea of the striped dolphin Stenella coeruleoalba: evidence for evolutionary adaptations to diving. Anat Rec A Dis Mol Cell Evol Biol 2005; 284: 500-10.

- [118] Bostrom BL, Fahlman A, Jones DR. Tracheal compression delays alveolar collapse during deep diving in marine mammals. Resp Physiol Neurobiol 2008; 161: 298-305.
- [119] Schaefer KE. The Role of Carbon Dioxide in the Physiology of Human Diving. In: Goff LG, Ed. Underwater Physiology Symposium. Publication n. 377. Washington, DC, National Academy of Sciences: National Research Council 1955; pp. 131-41.
- [120] Daniels S, Grossman Y. In: Brubank AO, Neuman TS, Eds. Bennet and Elliott's Physiology and Medicine of Diving. Edinburgh: Saunders-Elsevier Science 2003; pp. 265-99.
- [121] Jones JPjr, Neuman TS. Dysbaric Osteonecrosis. In: Brubank AO, Neuman TS, Eds. Bennet and Elliott's Physiology and Medicine of Diving. Edinburgh: Saunders-Elsevier Science 2003; pp. 659-79.
- [122] Rothschild BM. What causes lesions in sperm whale bones? Science 2005; 308: 631.
- [123] Beatty BL, Rothschild BM. Decompression syndrome and the evolution of deep diving physiology in the Cetacea. Naturwissenschaften 2008; 95: 793-801.

Received: December 02, 2008 Revised: January 15, 2009 Accepted: March 01, 2009

© Cozzi et al.; Licensee Bentham Open.

This is an open access article licensed under the terms of the Creative Commons Attribution Non-Commercial License (http://creativecommons.org/licenses/by-nc/3.0/) which permits unrestricted, non-commercial use, distribution and reproduction in any medium, provided the work is properly cited.