# Spontaneous Dissection of Right Coronary Artery Manifested with Acute Myocardial Infarction

Stelios Paraskevaidis<sup>\*</sup>, Efstratios K. Theofilogiannakos, Yiannis S. Chatzizisis, Lilian Mantziari, Fotis Economou, Antonios Ziakas, Stavros Hadjimiltiades and Ioannis H. Styliadis

1<sup>st</sup> Cardiology Department, AHEPA Hospital, Aristotle University Medical School, Thessaloniki, Greece

**Abstract:** Spontaneous coronary artery dissection is a rare cause of acute ischemic coronary events and sudden cardiac death. It usually occurs in young women without traditional risk factors for coronary artery disease during pregnancy or postpartum period. However, it has also been reported in patients with atherosclerotic coronary disease. We present a case of spontaneous right coronary artery dissection in a 48-year male with recent myocardial infarction and previous percutaneous coronary intervention.

Keywords: Coronary artery dissection, atherosclerosis.

## **INTRODUCTION**

Spontaneous coronary artery dissection (SCAD) is an infrequent event and an unusual cause of acute coronary syndrome with an estimated prevalence of 0.7‰ in a recent angiographic study [1]. It usually occurs in young women during pregnancy or postpartum period, and in most cases it involves a single coronary artery [2]. Multivessel SCAD is extremely rare and associated with high mortality rate [3]. Apart from pregnancy-related SCAD, vigorous exercise, sexual intercourse, isolated fibromuscular dysplasia, recent chest trauma, cocaine abuse, drugs such as cyclosporine, Marfan and Ehlers-Danlos syndromes, and some autoimmune diseases (Kawasaki, systemic lupus erythematosus and rheumatoid arthritis) have been associated with SCAD [3]. SCAD has also been reported in patients with atherosclerosis [4].

We describe a case of spontaneous right coronary artery (RCA) dissection in a 48-year male who had an inferior wall myocardial infarction (MI) 3 weeks before and had a percutaneous coronary angioplasty with stent implantation in a different segment of the RCA 5 years ago.

# CASE

A 48-year-old man was referred to our hospital for coronary angiography due to a recent inferior wall MI for which he was initially treated with thrombolytic therapy. He had a history of coronary disease with a previous percutaneous coronary angioplasty in RCA (Fig. 1 A, B) 5 years ago due to unstable angina. The patient had a history of hypertension and smoking (20 cigarettes per day). No history of collagen tissue disease, recent blunt chest trauma or use of cocaine and amphetamines was reported. Physical examination was unremarkable. The patient was on aspirin (100 mg od), clopidogrel (75 mg od) and metoprolol (50 mg twice daily).

The electrocardiogram showed inverted T waves in the inferior leads II, III, aVF. The laboratory studies were normal. Coronary angiography revealed normal left main coronary artery, left anterior descending and circumflex artery. The RCA had a spiral dissection distally, whereas the stent proximally was patent without evidence of neointimal hyperplasia (Fig. **1C**). Ventriculography showed mild hypokinesia of inferior wall with an ejection fraction of 50%.

The spontaneous RCA dissection was treated with percutaneous coronary angioplasty and drug eluting stent implantation, which successfully covered the dissection (Fig. **1D**).

### DISCUSSION

As opposed to iatrogenic coronary dissection during percutaneous coronary angioplasty, spontaneous dissection is an extremely rare clinical condition [1]. SCAD usually affects young women though it is well described in males and the elderly [1]. Left anterior descending artery is the most common site of dissection, but involvement of the left main coronary artery, left circumflex artery and RCA may also occur [5]. RCA is the most commonly involved vessel in men [5].

The clinical manifestation of SCAD ranges from asymptomatic to acute coronary syndrome, cardiogenic shock and sudden cardiac death [6]. The number of involving arteries, the rate of propagation of the dissection, and the extent of involvement also affect the clinical manifestations [4]. In our case the patient presented with MI.

Pathophysiologically, non-atherosclerotic SCAD originate from a hematoma in the outer third of the media. When present, an intimal tear may decompress the hematoma in the false lumen and protect against vessel occlusion [7]. In about 30% of SCAD cases the underlying cause is an atheroscle-

<sup>\*</sup>Address correspondence to this author at the 1 Stilponos Kyriakidi Street, 54636 Thessaloniki, Greece; Tel: +30-2310-994673; Fax: +30-2310-994837; E-mail: stparask@otenet.gr

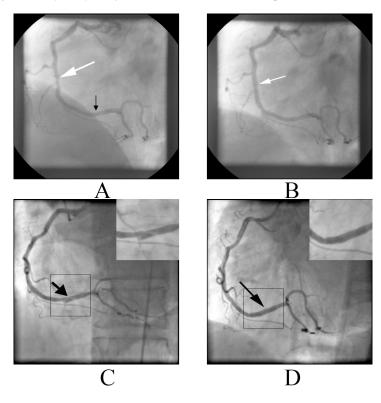

Fig. (1). A. Coronary angiogram five years before showing the lesion in the middle RCA (white arrow). The distal RCA is normal, **B**. The artery after stenting of the lesion (white arrow), **C**. Spiral dissection in the distal RCA (black arrow) manifested with inferior acute myocardial infarction. The dissection is also depicted in magnification on the upper right corner, **D**. Distal RCA after stenting of the dissection (black arrow). The restoration of vessel patency after successful stenting is also depicted in magnification on the upper right corner.

rotic plaque rupture [8]. Coronary dissections in atherosclerotic patients tend to occur in advanced ages, more often in men and usually affect the RCA as in our case [8]. The increased density of vasa vasorum and the elevated shear stress are precipitating factors that may lead to rupture of the intima, thereby creating a subintimal hematoma and finally leading to a dissection [7]. In our case it is most likely that the dissection developed in a normal, non-atherosclerotic, coronary region given that this area was visualized normal in the coronary angiogram 5 years earlier. However, one could not exclude the development of atherosclerosis in that region in the ensuing 5 years and subsequent dissection.

Coronary angiography confirms the diagnosis of SCAD in most of the cases; however, using angiography alone, the true incidence of SCAD is likely underestimated [5]. Intravascular ultrasound is a complementary technique that can be used in the identification and assessment of coronary dissection. Intravascular ultrasound can distinguish atherosclerotic stenosis from intramural hematoma, and also detect the medial dissection, false lumen, true lumen, and if present, the intimal flap [9]. Multidetector computed tomography coronary angiography has also been used in the detection and mainly in the follow up of SCAD [10].

Although various therapeutics strategies have been proposed, optimal treatment of SCAD is still unclear. Medical treatment can be considered in asymptomatic patients and in the cases of distal dissection or preserved coronary flow [11]. The role of thrombolytic therapy is controversial. It is a reasonable therapeutic approach for SCAD patients with acute MI treated in centers without coronary angiography facilities as in our patient [12]. However, thrombolytic therapy has been associated with the extension of dissection due to increased bleeding in the vessel wall [13] and hemorrhage of the vasa vasorum with bloody effusions inside the vessel wall, causing compression of the true lumen, further lumen reduction, and extension of the dissected area [13]. Therefore, thrombolytic treatment should be delayed until coronary angiography is performed. Percutaneous coronary intervention is the first therapeutic choice in single vessel dissection with persistent impairment of blood flow and ongoing symptoms of ischemia. Balloon dilatation without stenting should be avoided, whereas coronary stenting has been used successfully in selected cases where the true and false lumens were clearly distinguishable and the dissection flap did not involve a long segment [14]. Finally, coronary artery bypass is the treatment of choice in the cases with left main stem involvement, multiple vessel disease, ongoing ischemia refractory to medical or interventional treatment and hemodynamic instability [15].

### CONCLUSION

In conclusion, SCAD is a rare cause of acute coronary syndromes. It should always be suspected as cause of acute coronary syndromes in young female patients, especially during pregnancy. Although in most of the cases SCAD affects non-atherosclerotic vessels cases have been reported in patients with coronary artery disease. In our case a patient with known coronary artery disease presented with a acute MI due to SCAD and was successfully treated with stenting of the affected segment of RCA.

#### REFERENCES

- Mortensen KH, Thuesen L, Kristensen IB, Christiansen EH. Spontaneous coronary artery dissection: a Western Denmark Heart Registry study. Catheter Cardiovasc Interv 2009; 74: 710-7.
- [2] Appleby CE, Barolet A, Ing D, et al. Contemporary management of pregnancy-related coronary artery dissection: A single-centre experience and literature review. Exp Clin Cardiol 2009; 14: e8e16.
- [3] Azzarelli S, Fiscella D, Amico F, Giacoppo M, Argentino V, Fiscella A. Multivessel spontaneous coronary artery dissection in a postpartum woman treated with multiple drug-eluting stents. J Cardiovasc Med (Hagerstown) 2009; 10: 340-3.
- [4] Hayes CR, Lewis D. Spontaneous coronary artery dissection of the left circumflex artery causing cardiac tamponade and presenting with atrial fibrillation: a case report and review of the literature. Angiology 2007; 58: 630-5.
- [5] Jorgensen MB, Aharonian V, Mansukhani P, Mahrer PR. Spontaneous coronary dissection: a cluster of cases with this rare finding. Am Heart J 1994; 127: 1382-7.
- [6] Cheung S, Mithani V, Watson RM. Healing of spontaneous coronary artery dissection in the context of glycoprotein IIB/IIIA inhibitor therapy: a case report. Catheter Cardiovasc Interv 2000; 51: 95-100.
- [7] De Maio SJ Jr, Kinsella SH, Silverman ME. Clinical course and long-term prognosis of spontaneous coronary artery dissection. Am J Cardiol 1989; 64: 471-4.

Received: July 05, 2010

Revised: July 21, 2010

Accepted: July 23, 2010

© Paraskevaidis et al.; Licensee Bentham Open.

This is an open access article licensed under the terms of the Creative Commons Attribution Non-Commercial License (http://creativecommons.org/licenses/ by-nc/3.0/) which permits unrestricted, non-commercial use, distribution and reproduction in any medium, provided the work is properly cited.

- [8] Maehara A, Mintz GS, Castagna MT, et al. Intravascular ultrasound assessment of spontaneous coronary artery dissection. Am J Cardiol 2002; 89: 466-8.
- [9] Lerakis S, Manoukian S, Martin RP. Transesophageal echo detection of postpartum coronary artery dissection. J Am Soc Echocardiogr 2001; 14: 1132-3.
- [10] Manghat NE, Morgan-Hughes GJ, Roobottom CA. Spontaneous coronary artery dissection appearance and follow up on multi-detector row CT coronary angiography. Clin Radiol 2005; 60: 1120-5.
- [11] Motreff P, Souteyrand G, Dauphin C, Eschalier R, Cassagnes J, Lusson JR. Management of spontaneous coronary artery dissection: review of the literature and discussion based on a series of 12 young women with acute coronary syndrome. Cardiology 2010; 115: 10-8.
- [12] Celik SK, Sagcan A, Altintig A, Yuksel M, Akin M, Kultursay H. Primary spontaneous coronary artery dissections in atherosclerotic patients. Report of nine cases with review of the pertinent literature. Eur J Cardiothorac Surg 2001; 20: 573-6.
- [13] Maeder M, Ammann P, Angehrn W, Rickli H. Spontaneous coronary artery dissection as a rare cause of acute coronary syndrome. Z Kardiol 2002; 91: 951-5.
- [14] Maeder M, Ammann P, Angehrn W, Rickli H. Idiopathic spontaneous coronary artery dissection: incidence, diagnosis and treatment. Int J Cardiol 2005; 101: 363-9.
- [15] Unal M, Korkut AK, Kosem M, Ertunc V, Ozcan M, Caglar N. Surgical management of spontaneous coronary artery dissection. Tex Heart Inst J 2008; 35: 402-5.