Retroperitoneal Hemorrhage as a Complication of Percutaneous Intervention: Report of 2 Cases and Review of the Literature

Nitin Sajnani and Douglas B. Bogart*

Truman Medical Center, University of Missouri-Kansas City, 2301 Holmes, Kansas City, Missouri, USA

Abstract: Retroperitoneal hemorrhage (RPH) is an infrequent but serious complication of transfemoral percutaneous procedures. We present 2 cases and review the literature regarding the incidence, risk factors, clinical features and complications of RPH. We propose a management strategy for this problem emphasizing an anatomical based interventional approach if the patient does not stabilize with volume resuscitation.

Keywords: Femoral artery access complications, Retroperitoneal hemorrhage.

INTRODUCTION

Retroperitoneal hemorrhage (RPH) is an infrequent but potentially fatal complication of cardiac catheterization performed using the transfemoral route [1-7]. The early history of RPH has been reviewed elsewhere [8]. The first case of RPH was reported in 1950 following lumbar anesthesia [9]. In the last decade, there has been an exponential rise in the use of interventional procedures to treat coronary artery disease [10]. Vascular complications continue to contribute to the morbidity and mortality of these procedures.

The reported incidence of RPH has ranged from 0.15-6% [2,4-6,11] with more recent studies reporting a lower incidence of approximately 0.5% [2,5]. Although the incidence appears small, considering there are 1.2 million percutaneous coronary interventions (PCIs) and 1.3 million diagnostic catheterizations performed in the United States [12], the absolute number of RPH is in thousands. RPH carries a mortality risk of 4-12% [3,5,6]. In addition, both observational and randomized trials have observed a higher 30-day mortality in patients who develop RPH after PCI [1,7]. RPH is also associated with significant morbidity, up to 5 days increase in the length of stay and need for blood transfusion [2,3,5,6].

It is known that bleeding after PCI requiring transfusion results in the addition of > \$10,000 to the baseline cost of PCI [6,13]. Since the majority of the patients who develop RPH, generally require transfusion [3,6], one can understand the significant economic implications related to it.

CASE #1

A 60-year-old lady underwent diagnostic cardiac catheterization for chest pain. The right common femoral artery was used for access with a 6 French sheath. The coronary angiogram showed severe disease in the left circumflex and right coronary arteries.

In preparation for PCI, the patient received an intravenous bolus of bivalirudin (0.75 mg/Kg) and an infusion was initiated at 1.75 mg/Kg/hour. The patient became hypotensive with a systolic blood pressure (BP) of 65-70 mm Hg. A right femoral angiogram was obtained (Fig. 1) and the bivalirudin was discontinued.

Fig. (1) shows the sheath above the inferior epigastric artery (IEA) at the upper 1/3 of the femoral head. There is clear extravasation of contrast outside the lumen of the vessel.

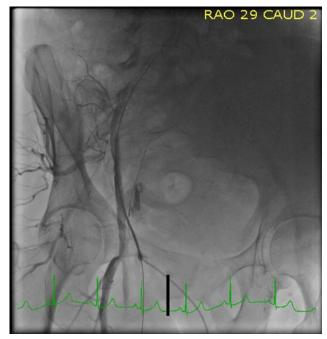

Fig. (1). The sheath location is at upper 1/3 of the femoral head and appears above the inferior epigastric artery. Contrast is seen outside the vessel medial the sheath.

^{*}Address correspondence to this author at the Truman Medical Center, University of Missouri-Kansas City, 2301 Holmes, Kansas City, Missouri USA; Tel: 816-550-4693; Fax: 816-404-1233; E-mail: bogart12889@gmail.com

The Role of Psychobiological and Neuroendocrine Mechanisms

Immediate left femoral access was obtained, a 6 French sheath was placed in the left femoral vein and volume resuscitation was initiated. A 6 French sheath was placed in the left common femoral artery and a 6 French renal double curve Veripath guiding catheter (Abbott Vascular, Redwood City, CA) was placed over a 0.035 inch guide wire.

With the guiding catheter in the right common iliac, a 0.014 inch Balance Middle Weight (BMW) guide wire (Abbott Vascular) was placed in the right profunda femoral artery.

The BMW wire could not enter the right superficial femoral and so the wire was left in the profunda. A 5×13 Powersail balloon (Abbott Vascular) was positioned and inflated for 35 minutes over the perforation. Phenylephrine and normal saline were given for hemodynamic support.

Two units of packed red blood cells were given rapidly to stabilize the BP. At this point because of minimal persistent bleeding when the balloon was deflated, the 6 French sheath in the left femoral artery was exchanged for an 8 French sheath and 7 French renal double curve Veripath guiding catheter (Abbott Vascular) was placed in the right common iliac over a 0.035 inch guide wire. A 6 x 40 Fox Plus balloon (Abbott Vascular) was inflated over the perforation for 30 minutes (Fig. 2).

Once the perforation was sealed, the 0.035 inch guide wire was left in place and another 0.035 inch guide wire was placed into the abdominal aorta through the 6 French sheath in the right femoral artery. The right femoral artery was closed with a Perclose vascular closure device (VCD) (Abbott Vascular). The 6 x 40 Fox Plus balloon was then repositioned over the site of the perforation and inflated for another 10 minutes just to make sure there was no further bleeding. Once angiography showed no evidence of any further extravasation of contrast (Fig. 3), the left common femoral artery was closed with a Perclose VCD (Abbott Vascular).

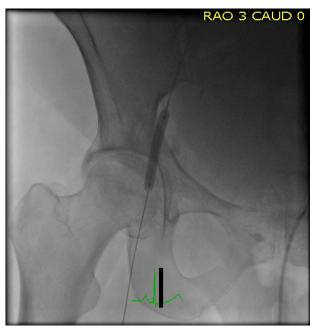

Fig. (2). Shows an inflated balloon over the site of the retroperitoneal bleeding.

The patient was hospitalized for six days and received a total of 4 units of packed cells (2 additional units after discharge from the cath lab). She was ambulatory at the time of discharge.

Two months later, she had successful PCI on the circumflex and right coronary arteries. The access was from the left common femoral artery and there were no complications.

CASE #2

A 46-year-old woman with a severe ischemic cardiomyopathy underwent cardiac catheterization because of recurrent defibrillator shocks. She was found to have severe instent restenosis in the mid circumflex and a 2.5 x 23 mm Xience stent (Abbott Vascular) was deployed with a good angiographic result. Right common femoral access was used and bivalirudin (bolus 0.75 mg/Kg and infusion 1.75 mg/Kg/hr) was given. An angiogram of the right common femoral artery was obtained (Fig. 4) and a Perclose VCD (Abbott Vascular) was deployed. The patient was sent back to the coronary care unit.

One hour after the procedure, the patient became hypotensive (systolic BP 70 mmHg) and tachycardic (heart rate: 110 beats/min). The hemoglobin concentration fell from 15.1 to 10.5 grams/deciliter. A CT scan of the abdomen showed a large RPH. The patient was transferred back to the cardiac cath lab because of persistent hypotension despite fluid resuscitation. The patient was started on dopamine 20 mcg/Kg/min on arrival to the cath lab. Left common femoral arterial access was obtained and a 6 French sheath was introduced. A Cobra 1 (5 French) [Merit Medical-South Jordan, UT] catheter was placed over a 0.035 inch guide wire into the right common iliac artery. A 0.035 inch Amplatz Stiff guide wire (260 cm)[Cook Medical, Bloomington, IN] was placed through the Cobra catheter into the right mid superficial femoral artery. The Cobra catheter and the 6 French

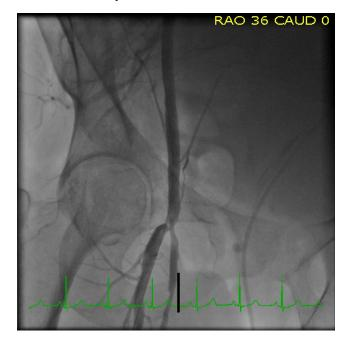

Fig. (3). Shows the final result with the vessel sealed and no contrast outside the vessel lumen.

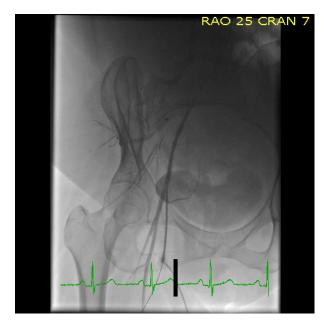

Fig. (4). Shows the sheath above the inferior epigastric artery and the sheath location near the top of the femoral head.

sheath were removed and a 6 French Pinnacle Destination Sheath (Terumo Medical, Elkton, MD) was placed in the right external iliac. Angiography (Fig. 5) showed the location of the RPH. A 6 x 40 Fox Plus Balloon (Abbott Vascular) was inflated over the site of the perforation for 35 minutes (Fig. 6). There was resolution of further extravasation of blood (Fig. 7). During the procedure the dopamine was tapered to 5 mcg/Kg/min and the patient was hemodynamically stable. A Perclose VCD was used to close the left femoral arteriotomy. Two units of packed red cells were transfused.. The patient was hospitalized for 6 days and was fully ambulatory at the time of discharge.

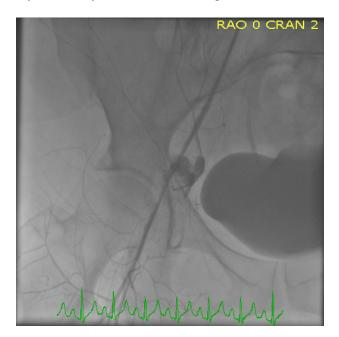

Fig. (5). Demonstrates a large amount of extravascular contrast with the right iliac angiogram.

DISCUSSION

Risk Factors

Female gender is associated with an increased risk for RPH [2,3,6,11]. The exact mechanism for this increased predisposition of bleeding in females undergoing cardiac catheterization is unclear. Females are known to have smaller diameter and shorter length common femoral arteries than men [14] which may make access more challenging. This anatomic difference may lead to a greater likelihood of multiple arterial and/or posterior wall punctures. Additionally, the majority of the females are post-menopausal age. Negative effects of lack of estrogen on arterial structure, function and integrity are known and may contribute to the increased risk of bleeding [15,16]. Both patients reported here were postmenopausal females.

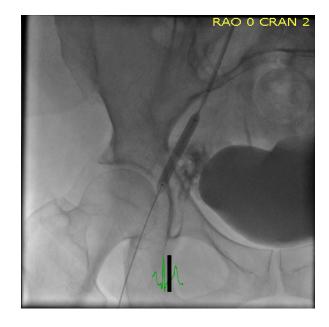

Fig. (6). Reveals the 6x40 balloon over the site of perforation.

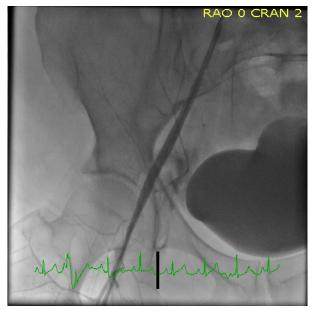

Fig. (7). Shows the final result with the defect in the vessel sealed.

The Role of Psychobiological and Neuroendocrine Mechanisms

Patients with low body surface area also have a smaller femoral artery diameter, resulting in arterial access issues, and therefore an increased risk of RPH [6,14].

A higher femoral arterial puncture site is an important procedure-related risk factor for RPH [2,6,17]. It is defined as a puncture above the inguinal ligament or above the middle 1/3 of the femoral head on fluoroscopy or above the IEA [2,6,17]. Puncture and sheath insertion above the inguinal ligament, and hence into the external iliac artery, may predispose to uncontrolled bleeding due to the difficulty in achieving compression of this vessel. However, it is important to realize that a lower arterial puncture does not completely eliminate the risk of RPH. In a study by Farouque et al, 45% of patients with RPH had sheath insertion in the common femoral artery, well below the presumed site of the inguinal ligament. Development of RPH in these cases can be explained by direct superior connection of the anatomical femoral sheath with the retroperitoneum allowing bleeding from the femoral vascular structures contained within the femoral sheath to reach the retroperitoneum [6].

Both cases presented here had a high stick above the IEA and above the middle 1/3 of the femoral head.

Chronic renal insufficiency (creatinine > 2 milligrams/deciliter) is associated with RPH [2,5,7].

Glycoprotein IIb/IIIa inhibitors are associated with an increased risk of RPH [5,7]. In an older study by Kent *et al*, aggressive post-procedural heparin use was associated with an increased risk of RPH especially in patients receiving stents [3]. However, there has been a significant decline in the degree of intra-procedure anticoagulation with heparin and post- procedure heparin infusion [7].

The data on whether VCDs (especially Angioseal) are associated with RPH is conflicting [2,5,6,18]. An increased risk of RPH with Angioseal was noted (2) in a single center, case-controlled, observational study but not in other reports [5,6]. An analysis of the National Cardiovascular Data Registry (Cath PCI) showed lower bleeding rates with VCD and bivalirudin particularly in those patients at greatest bleeding risk [19]. The discrepant findings between these nonrandomized studies of VCDs may be attributed to differences in the characteristics of the study populations, as well as the development of newer generation VCDs, improvement in technical skills and increased experience of the operators deploying the device.

In a review of 482 patients with RPH, female gender, body surface area <1.8 m², emergency procedure, history of chronic lung disease, cardiogenic shock, pre-procedure in-travenous heparin, pre-procedure glycoprotein IIb/IIIa in-hibitors, use of sheath size \geq 8 French and the use of VCDs were identified as risk factors for the development of RPH [20]. The use of bivalirudin is associated with a lower risk of RPH [1,19,20].

Clinical Features

The presentation often varies and may be vague. The diagnosis can be delayed because the retroperitoneum serves as a noncompressible area where a large amount of blood can accumulate rapidly without causing obvious stigmata of an underlying expanding hematoma. Likewise there is no cutaneous bruising early in the course. In retrospective studies of patients who developed RPH following cardiac catheterization, the most common clinical features were lower abdominal pain and fullness, back or flank pain, diaphoresis [3,6] abdominal tenderness, bradycardia, hypotension and anemia [6].

Complications

Because of the concealed nature of the bleeding, the nonspecific symptoms and the delayed diagnosis, RPH commonly results in hypovolemic shock, necessitating blood transfusion and an increase length of stay [3,6,21].

Abdominal compartment syndrome is a rare but serious complication of severe RPH often presenting as acute renal failure with severe abdominal pain distention causing respiratory distress and cardiovascular collapse. Emergent surgical or CT-guided drainage is required [22].

Femoral neuropathy is a well known complication of RPH, usually resulting in weakness of the iliopsoas (hip flexion) and quadriceps (knee extension) muscles and dysesthesia involving the anterior/medial thigh and medial calf [23]. The majority of cases resolve with conservative therapy but severe cases may require surgical decompression.

Management

There are no randomized trials to guide the treatment strategies for RPH and the evidence is based on small cohort series or isolated case reports. Conservative management involving intensive care unit monitoring, vigorous fluid resuscitation, blood transfusion and reversal of anticoagulation has been used as an effective strategy for the majority of patients. For patients who remain unstable in spite of aggressive resuscitation, we believe the preferred strategy is an initial percutanaeous approach while open surgery should be used only if the bleeding cannot be controlled. An interventional approach with angiography to guide the specific therapy is being increasingly utilized.

Three studies have reported on interventional treatment in patients with spontaneous RPH [24-26]. In one series,10 consecutive patients with RPH due to anticoagulation treatment were referred for an interventional approach [24]. The bleeding stopped or markedly decreased in 8 patients after embolization. A combination of coils, gelatin and/or polyvinyl alcohol was used for embolization [24].

In another study, microcoil embolization was able to stop bleeding in all five patients with recurrence of bleeding in one patient [25]. In another series, bleeding stopped in all four patients following embolization with no recurrence [26].

Mak *et al.* described balloon tamponade of the common femoral artery in a patient with massive RPH who had undergone diagnostic cardiac catheterization. The patient did not respond to volume resuscitation and had surgical exploration which was unsuccessful at stopping the bleeding. Subsequently prolonged balloon inflation over the bleeding site in the common femoral artery was successful in stopping the hemorrhage [27].

20 The Open Cardiovascular Medicine Journal, 2013, Volume 7

Samal and White have also described percutaneous approaches for the management of access site complications [28]. Balloon catheter delivery of intra-arterial thrombin has been used as well for RPH [29].

We report two patients treated by balloon tamponade who were in shock at the time of the intervention. This technique is rapidly instituted in a hemodynamically unstable patient and allows time for the anticoagulation effect to dissipate. This approach allows time to treat and improve the hemodynamics in a controlled environment and to plan a careful strategy to treat the bleeding vessel based on the anatomy producing the bleeding. The platform (6 or 7 French sheath) needed for this approach allows for the delivery of a covered stent (Atrium Medical Corporation, Hudson, New Hampshire) if the bleeding does not seal by the balloon tamponade. Likewise if there has been disruption of the IEA this technique allows time to plan a coil emolization or thrombin injection strategy if this is deemed appropriate. Vascular surgical consultation can be entertained should this conservative approach not be successful. The equipment needed to perform this procedure is present in a standard cardiac cath lab that does PCIs. The treatment algorithm we

have utilized is shown in Fig. (8).

The approach we describe with initial angiography to identify the exact bleeding site will dictate the best option for treatment. If the rapid balloon tamponade is not successful in

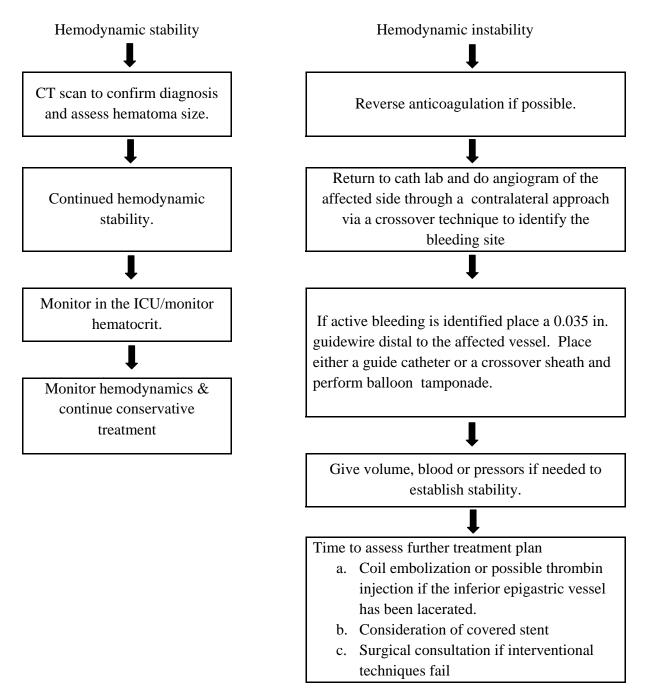

Fig. (8). A Clinical Algorithm for Retroperitoneal Hemorrhage.

achieving hemostasis then the bleeding site will determine the next percutaneous intervention. If the bleeding site is in the IEA then a delivery catheter can be placed in this vessel over an 0.014 inch guide wire. Depending on the vessel size either local thrombin injection or if the vessel is large enough then microcoil emolization can be undertaken. If the bleeding site is in the external iliac artery above the femoral head then a covered stent can be placed taking care to avoid a bending point. Another issue with placing a covered stent is appropriate sizing. When the patient has received vasopressors for hemodynamic support there is frequently vasospasm of the common femoral and external iliac vessels as seen in our second case. This "shrinkage" of the vessels may make the stent sizing problematic.

CONCLUSION

RPH is an infrequent but serious complication of transfemoral catheterization procedures and is associated with significant morbidity and mortality. While there has been a decline in the incidence of major bleeding in the last decade, it still remains a significant problem [7,30]. Risk factors for RPH include low body weight, female gender, emergency procedure, pre and post procedure heparin, pre-procedure IIb/IIIa inhibitors, and arterial access above the mid femoral head. Bivalirudin is associated with a lower bleeding risk.

We present a treatment algorithm that is initiated by aggressive volume resuscitation and careful monitoring of the hemodynamics. If the patient remains unstable, then an interventional approach guided by the anatomical abnormality producing the RPH is indicated. Surgical management should be considered only when the interventional approach has been unsuccessful.

CONFLICTS OF INTEREST

The authors report no financial relationships or conflicts of interest regarding the content herein.

ACKNOWLEDGEMENT

Pam Gilbert-Misner and Charles Townley for their superb skills in the cardiac catheterization laboratory.

REFERENCES

- Manoukian SV, Feit F, Mehran R, *et al.* Impact of major bleeding on 30-day mortality and clinical outcomes in patients with acute coronary syndromes: an analysis from the acuity trial. J Am Coll Cardiol 2007; 49: 1362-8.
- [2] Ellis SG, Bhatt D, Kapadia S, *et al.* Correlates and outcomes of retroperitoneal hemorrhage complicating percutaneous coronary intervention. Catheter Cardiovasc Interv 2006; 67: 541-5.
- [3] Kent KC, Moscucci M, Mansour KA, et al. Retroperitoneal hematoma after cardiac catheterization: prevalence, risk factors, and optimal management. J Vasc Surg 1994; 20: 905-10.
- [4] Sreeram S, Lumsden AB, Miller JS, et al. Retroperitoneal hematoma following femoral arterial catheterization: a serious and often fatal complication. Am Surg 1993; 59: 94-8.
- [5] Tiroch KA, Arora N, Matheny ME, et al. Risk predictors of retroperitoneal hemorrhage following percutaneous coronary intervention. Am J Cardiol 2008; 102: 1473-6.
- [6] Farouque HMO, Tremmel JA, Raissi Shabari F, et al. Risk factors for the development of retroperitoneal hematoma after percutaneous coronary intervention in the era of glycoprotein IIb/IIIa inhibitors and vascular closure devices. J Am Coll Cardiol 2005; 45: 363-8.

- [7] Doyle BJ, Ting HH, Bell MR, et al. Major femoral bleeding complications after percutaneous coronary intervention: incidence, predictors, and impact on long-term survival among 17,901 patients treated at the mayo clinic from 1994 to 2005. JACC Cardiovasc Interv 2008; 1: 202-9.
- [8] Chan YC, Morales JP, Reidy JF, et al. Management of spontaneous and iatrogenic retroperitoneal haemorrhage: conservative management, endovascular intervention or open surgery? Int J Clin Pract 2008; 62: 1604-13.
- [9] Ritter U. Extensive retroperitoneal hematoma following diagnostic anesthesia of the lumbar sympathetic nerve. Chirurg 1950; 21: 434-5.
- [10] Ulrich MR, Brock DM, Ziskind AA. Analysis of trends in coronary artery bypass grafting and percutaneous coronary intervention rates in Washington state from 1987 to 2001. Am J Cardiol 2003; 92: 836-9.
- [11] Waksman R, King SB, Douglas JS, et al. Predictors of groin complications after balloon and new-device coronary intervention. Am J Cardiol 1995; 75: 886-9.
- [12] Rosamond W, Flegal K, Furie K, et al. Heart disease and stroke statistics--2008 update: a report from the american heart association statistics committee and stroke statistics subcommittee. Circulation 2008; 117: e25-146.
- [13] Lauer MA, Karweit JA, Cascade EF, et al. Practice patterns and outcomes of percutaneous coronary interventions in the United States: 1995 to 1997. Am J Cardiol 2002; 89: 924-9.
- [14] Guido S, Neil S, Brian W, Sotirios T, et al. Common femoral artery anatomy is influenced by demographics and comorbidity: Implications for cardiac and peripheral invasive studies. Catheter Cardiovasc Interv 2001; 53: 289-95.
- [15] Celermajer DS, Sorensen KE, Spiegelhalter DJ, et al. Aging is associated with endothelial dysfunction in healthy men years before the age-related decline in women. J Am Coll Cardiol 1994; 24: 471-6.
- [16] Ling S, Dai A, Dilley RJ, et al. Endogenous estrogen deficiency reduces proliferation and enhances apoptosis-related death in vascular smooth muscle cells: insights from the aromataseknockout mouse. Circulation 2004; 109: 537-43.
- [17] Sherev DA, Shaw RE, Brent BN. Angiographic predictors of femoral access site complications: Implication for planned percutaneous coronary intervention. Catheter Cardiovasc Interv 2005; 65: 196-202.
- [18] Arora N, Matheny ME, Sepke C, et al. A propensity analysis of the risk of vascular complications after cardiac catheterization procedures with the use of vascular closure devices. Am Heart J 2007; 153: 606-11.
- [19] Marso SP, Amin AP, House JA, et al. Association between use of bleeding avoidance strategies and risk of periprocedural bleeding among patients undergoing percutaneous coronary intervention. JAMA 2010; 303: 2156-64.
- [20] Trimarchi S, Smith DE, Share D, et al. Retroperitoneal hematoma after percutaneous coronary intervention: risk factors, management, outcomes, and predictors of mortality. JACC Cardiovasc Interv 2010; 3: 845-50.
- [21] Foley P. A retrospective study of the management of retroperitoneal bleeding after percutaneous coronary intervention in the era of combination anti-platelet therapy. J Cardiovasc Med 2008; 9: 56-8.
- [22] Dabney A, Bastani B. Enoxaparin-associated severe retroperitoneal bleeding and abdominal compartment syndrome: a report of two cases. Intensive Care Med 2001; 27: 1954-7.
- [23] Kent KC, Moscucci M, Gallagher SG, et al. Neuropathy after cardiac catheterization: incidence, clinical patterns, and long-term outcome. J Vasc Surg 1994; 19: 1008-14.
- [24] Isokangas JM, Perälä JM. Endovascular embolization of spontaneous retroperitoneal hemorrhage secondary to anticoagulant treatment. Cardiovasc Intervent Radiol 2004; 27: 607-11.
- [25] Sharafuddin MJ, Andresen KJ, Sun S, *et al.* Spontaneous extraperitoneal hemorrhage with hemodynamic collapse in patients undergoing anticoagulation: management with selective arterial embolization. J Vasc Interv Radiol 2001; 12: 1231-4.
- [26] Pathi R, Voyvodic F, Thompson WR. Spontaneous extraperitoneal haemorrhage: computed tomography diagnosis and treatment by selective arterial embolization. Australas Radiol 2004; 48: 123-8.

22 The Open Cardiovascular Medicine Journal, 2013, Volume 7

- [27] Mak GYK, Daly B, Chan W, et al. Percutaneous treatment of post catheterization massive retroperitoneal hemorrhage. Cathet Cardiovasc Diagn 1993; 29: 40-3.
- [28] Samal AK, White CJ. Percutaneous management of access site complications. Catheter Cardiovasc Interv 2002; 57: 12-23.
- [29] Silva JA, Stant J, Ramee SR. Endovascular treatment of a massive retroperitoneal bleeding: Successful balloon-catheter delivery of

Received: August 06, 2012

© Sajnani and Bogart; Licensee Bentham Open.

intra-arterial thrombin. Catheter Cardiovasc Interv 2005; 64: 218-22.

[30] Applegate RJ, Sacrinty MT, Kutcher MA, et al. Trends in vascular complications after diagnostic cardiac catheterization and percutaneous coronary intervention via the femoral artery, 1998 to 2007. JACC Cardiovasc Interv 2008; 1: 317-26.

Accepted: September 01, 2012

This is an open access article licensed under the terms of the Creative Commons Attribution Non-Commercial License (http://creativecommons.org/licenses/ by-nc/3.0/) which permits unrestricted, non-commercial use, distribution and reproduction in any medium, provided the work is properly cited.