



The Open Dentistry Journal

Content list available at: www.benthamopen.com/TODENTJ/

DOI: 10.2174/1874210601812011113, 2018, 12, 1113-1122



REVIEW ARTICLE

Microbial Etiology and Antimicrobial Therapy of Peri-implantitis: A Comprehensive Review

Muhammad Waqar Hussain¹, Shahabe Saquib Abullais^{2,*}, Talib Amin Naqash³ and Mohammad Yunis Saleem Bhat²

¹Department of Prosthodontics, College of Dentistry, King Khalid University, Abha, Saudi Arabia

²Department of Periodontics and Community Dental Sciences, College of Dentistry, King Khalid University, Abha, Saudi Arabia

³Department of Prosthetic Dentistry, College of Dentistry, King Khalid University, Abha, Saudi Arabia

Received: October 8, 2018

Revised: November 13, 2018

Accepted: December 10, 2018

Abstract:

Introduction:

Implants have turned out to be a well-established therapy in dental practice for the replacement of missing teeth and restoration of function.

Peri-implant disease denotes the inflammatory condition of surrounding soft and hard tissues.

Two terminologies are covered under the impression of peri-implant pathology; peri-implantitis and mucositis. Peri-implant mucositis is a reversible inflammatory process limited to soft tissues around an implant. Peri-implantitis is an inflammatory condition of hard and soft tissue around the dental implant.

Microbial Etiology:

Bacterial infections are the most common cause of peri-implantitis. It is a variable poly-microbial infection, although generally dominated by Gram-negative anaerobic bacteria. Anti-infective therapy should be included in the treatment regime, while treating the peri-implant disease. Antimicrobial therapy includes local debridement, antibiotic therapy and surface decontamination of the implant.

Conclusion:

The current article gives a detailed overview of microbial etiology, antimicrobial therapy and its limitations for the treatment of peri-implant Pathology.

Keywords: Implant, Peri-implantitis, Antimicrobial, Microorganism, Antibiotics, Microbial etiology.

1. INTRODUCTION

Dental implants have revolutionized dental rehabilitation: Prosthetic dentistry and maxillary reconstruction [1]. They have become a vital treatment option in dentistry for the replacement of missing teeth and restoration of function in different clinical situations. Implants are reported to be functionally stable with long-term success rates. In the present scenario, survival rates of root form dental implants vary from 85% to 95% and higher for single implants and removable prosthesis [2, 3]. Misch have suggested a success rate of 90% for 5 years and success rate of 85% for 10 years in patients with dental implants [4].

* Address correspondence to this author at the Department of Periodontics and Community Dental Sciences, College of Dentistry, King Khalid University, Abha, Saudi Arabia; Tel: +966583056343; E-mail: drsaquib24@gmail.com

Success rates of root form dental implants are determined by various factors like location of the implant placement, patient's systemic and local factors, the expertise, experience, and decision of the surgeon and the type of implant anchored [5]. Taking all these factors into consideration, placement of dental implants in the jaw bones appears to be a safe treatment modality. Nevertheless, in the past few years increasing evidence on the presence of peri-implant pathology representing one of the most common complications involving both surrounding soft and hard tissues which can cause loss of the implant [6]. Failure of a dental implant is frequently linked with failure to osseointegration. A dental implant is considered as a failure if it shows mobility or reveals peri-implant bone destruction of more than 1.0 mm in the first 12 months and greater than 0.2 mm a year after [7].

The term peri-implantitis was first presented in the 1980s, described as a progressive inflammatory disease of the hard and soft tissues surrounding an implant caused by an infection, which is accompanied by bone resorption, decreased osseointegration and increased pocket formation beyond normal biologic remodeling [8]. In analogy to gingivitis and periodontitis affecting the periodontium of natural teeth, an inflammation, and destruction of soft and hard tissues surrounding dental implants are termed as mucositis and peri-implantitis [6, 9]. Thereby, transitions are often smooth and not easy to differentiate clinically [6, 10].

There are typical clinical and radiographic features for peri-implantitis. Radiographic signs include vertical bone destruction with typical saucer-shaped morphology, well-defined radiolucency with the presence of bone in the apical part of the fixture. Clinical features include deep pocket formation around the implant, edematous enlargement of peri-implant soft tissue, bleeding while probing and suppuration on digital pressure and pain is an uncommon finding, which if present, is usually accompanying acute infection. The following diagnostic parameters are used to diagnose peri-implantitis: **1)** peri-implant probing using a periodontal probe, **2)** presences of bleeding on probing and suppuration around the implant, **3)** increasing mobility, **4)** peri-implant radiography, and **5)** microbiological analysis. There will be no distinguishing signs of implant mobility until osseointegration is totally lost because the bottom part of the implant retains perfect osseointegration.

Mucositis defined as a bacteria-induced, reversible inflammation of the peri-implant soft tissue with edematous enlargement and bleeding while probing [6, 9, 10]. These are characteristic signs, but they are at times not clearly evident. In contrast to mucositis, peri-implantitis is a progressive and irreversible disease of peri-implant tissue [6, 9]. Bleeding on probing, bone destruction and deep pockets may have other possible cause than inflammation, *e.g.* too deep placement of the implant [6, 11]. Furthermore, type, and shape of the implant, connection type, abutment, type of prosthesis and supra-structure material have an influence on surrounding tissues of the implant [6, 12]. There is evidence that poor oral hygiene, a history of periodontitis, and cigarette smoking is risk indicators for peri-implant disease [13]. Further factors with a suggested association include alcohol consumption, diabetes, hepatitis, and specific IL-1 genotypes [13]. Latest overview of systematic reviews concludes that **1)** incidence of peri-implantitis was more in subjects with periodontitis, and smokers; **2)** the microbiological picture was different from periodontitis; **3)** uncontrolled diabetes and cardiovascular disease was a potential risk factor for peri-implant disease; **4)** most of the peri-implantitis treatment options provide successful outcome, and **5)** maintenance phase plays a crucial role in subjects with a high risk of peri-implantitis [14].

Failures of endo-osseous implants are frequently related to bacterial infections. Periodontitis and peri-implantitis share a common bacterial species as the matter of cause. Gram-negative anaerobes are known to be associated with failure of dental implants. While treating peri-implant disease one should include anti-infective measures, so as to eliminate bacterial etiology. Objectives of therapy should encompass disease resolution and protection of supporting tissue. Literature shows various treatment options for the treatment of peri-implantitis and most of them focus on decontamination of the implant surface. These treatment options include:

1. Administration of antibiotics.
2. Mechanical debridement with or without antimicrobial therapy.
3. Mechanical debridement with or without local drug delivery.
4. Mechanical debridement combined with the use of LASER.
5. Surgical debridement with Guided Bone Regeneration (GBR).

Therefore, strategies for inhibition and treatment of peri-implant pathology should be incorporated in modern rehabilitation conceptions in dentistry. The current paper gives an efficient overview of the pathogenesis, microbiological etiology and antimicrobial therapy for the treatment of peri-implantitis.

2. MICROBIAL ETIOLOGY

The role of bacterial etiology in peri-implantitis has been discussed and debated since the inception of dental implantology. The deceptive clinical and microbiological relationship of peri-implantitis and periodontitis encouraged many periodontal researchers and authors from a periodontics community to acquire involvement in implant research. Meanwhile, bacteria were recognized as a primary etiological factor of periodontal disease, this fact has opened an area of interest for several lines of research.

The prime evidence for a specific role of bacteria in peri-implantitis came from microbiological examination of samples taken from various dental implants with deep pockets, the results revealed high levels of spirochetes in case of deep pockets, whereas implants with shallow and healthy pockets showed predominantly coccoid microorganism [15]. Researches on the basis of various longitudinal studies put forth the concept that the composition of microbial flora present around the implant is determined by the species of bacteria which was present inside oral cavity prior to implant placement. The bacteria colonizing implants in the edentulous patients originate mainly from the surfaces of adjacent soft tissues. Patients who lost their teeth due to periodontitis had a poorer outcome of implant therapy than edentulous subjects without such a history. Based on the fact that these patients have an obvious susceptibility to periodontitis and based on the high probability of transmission of periodontal pathogenic microbes these patients should be treated with caution [15].

Different approaches have been used to study the microbiology of peri-implantitis including phase-contrast microscopy to study bacterial morphotypes, [16] culturing, [17] latex agglutination test, [18] checkerboard DNA-DNA hybridisation [19] or polymerase chain reaction [20, 21].

Peri-implantitis is a mixed and variable poly-microbial infection, although generally dominated by Gram-negative anaerobic bacteria [22]. In one of the landmark study, 36 deteriorating implant sites were tested for the occurrence of periodontopathic organisms *A. actinomycetemcomitans*, *P. intermedia*, and *Porphyromonas gingivalis*. One patient with a failing implant was associated with higher levels of *P. gingivalis*. Two further patients with unsuccessful blades showed association with high levels of *P. intermedia* [23]. In another longitudinal study ten edentulous and 14, partially edentulous patients were tested for the existence of periodontal pathogens around osseointegrated dental implant by using a latex agglutination test. The result of the microbiological test revealed that *A. actinomycetemcomitans* was associated with 12% of edentulous patients and 17% of the partially edentulous patients. *P. intermedia* and *P. gingivalis* were associated with 39% of the partially edentulous and 19% fully edentulous subjects respectively. The results of the study revealed that Implants associated with one of the three pathogenic bacteria had significantly increased pocket depths, a higher bleeding on probing and a higher Crevicular Fluid (GCF) flow rate [24]. The composition of the submucosal biofilm associated with peri-implantitis and periodontitis are found to be similar, such as the species of the red and orange complexes, *Prevotella nigrescens*, *Campylobacter rectus* and *A. actinomycetemcomitans*, particularly serotype b, as well as *Staphylococcus aureus*, *Enteric bacilli*, and *Candida albicans* [25 - 28].

The variations noted in the soft and hard tissues (clinically characterized by an increase in pocket depth and bone loss) are related to considerable changes in the composition of the subgingival microbiota, including [29]: A greater than before total bacterial burden or load, with an increase in the percentage of *A. actinomycetemcomitans*, *Fusobacterium species*, *Prevotella intermedia* and *Porphyromonas gingivalis*, a decrease in the percentage of all cocci, and an important rise in the proportion of motile organisms and spirochetes [26]. *Staphylococcus aureus*, in particular, appears to play a principal role in the development of a peri-implantitis [27]. This bacterium shows a high affinity to titanium and has according to the results of Salvi *et al.*, a high positive (80%) and negative (90%) predictive value [30].

The bacterial species of subgingival plaque may differ in peri-implantitis lesions in dentate subjects as compared to the lesions in fully edentulous subjects. Plaque samples of edentulous patients revealed a higher number of black pigmented gram-negative anaerobic species when compared to the plaque samples from fully edentulous patients [31]. It has been proposed that the pathogenic microbes *A. actinomycetemcomitans* and *P. gingivalis* are not detectable on oral mucous surfaces after complete edentulism. Results from the various studies have revealed that pathogenic microbes like *A. actinomycetemcomitans*, *P. gingivalis*, *T. forsythia*, and *T. denticola* were commonly found in the peri-implant sulci of partially edentulous patients, but these microbes were not detected in the peri-implant sulci of completely edentulous patients [20, 32].

In conclusion, healthy peri-implant tissue acts as a biological barrier to a few of the agents that cause peri-implant disease, and if ruined, bacterial contamination spreads straight to the bone, leading to its rapid destruction. Periodontal history and periodontal condition of the patient plays a significant role in the development of peri-implantitis. More

information is needed on the prevalence and the role of unusual pathogens such as *cocci*, *enteric rods* and *yeasts* [21].

3. ANTIMICROBIAL THERAPY

As peri-implantitis is instigated by a pathogenic microorganism, the management of the disease should comprise antimicrobial therapy, and the ultimate aim of therapy should include disease resolution and conservation of supporting tissue [33]. Numerous clinical studies and reports revealed that peri-implant tissues healed after the suppression of the peri-implant pathogenic microorganisms by mechanical and chemical debridement. The consensus report from the 8th European Workshop on Periodontology stressed to deliver standard therapy for the treatment of peri-implant diseases [34]. Various treatment options for treatment of peri-implantitis have been documented in the literature and maximum of them emphasize on decontamination of the implant surface (Fig. 1).

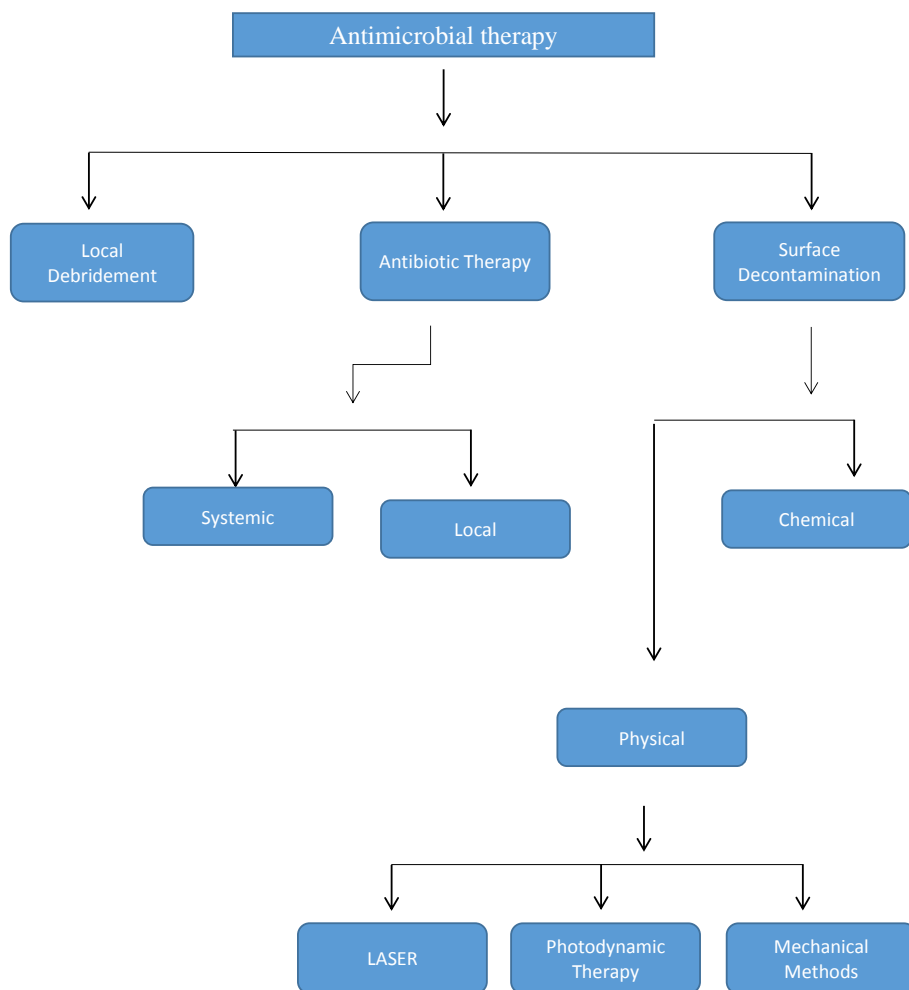

Fig. (1). Flow chart showing treatment options available for peri-implantitis.

3.1. Local Debridement

Titanium implants are covered by a thin layer of titanium dioxide, which appears to stimulate osseointegration with the surrounding bone. Contamination of implant surfaces leads to loss of osseointegration and ultimately implants failure. According to most of the clinicians the term Contaminationdenotethe transfer of living microorganisms or as a minimum of lipopolysaccharide secreted from the bacteria. Maintenance of dental implants should be done by the plastic instruments: such as polishing with a rubber cup and paste, floss or using plastic scalers. Use of plastic instruments has shown no damage to the implant surface unlike metal instruments and scalers [7, 35]. Use of ultrasonic scalers with a nonmetallic tip have shown no alteration in the surface of the implant [7]. The result of the study done by Karring *et al.*, revealed that sub-mucosal debridement alone is not adequate for the decontamination of the surface of

the implant with deep peri-implant pockets and exposed threads [36]. Hence, adjunctive peri-implant modalities such as antibiotics, antiseptics, and ultrasonic and laser treatments, have been projected to improve the non-surgical treatment alternative of peri-implant mucositis and peri-implantitis [7].

3.2. Antibiotic Therapy

Knowledge with respect to the presence of an etiologic microorganism is essential to formulate a critical decision with respect to systemic or local antibiotic therapy [7]. Even though the composition of the subgingival microbial flora is significant for the antibiotic selection, distribution patterns of pathogenic microbes are also key in decision making for the administration of antibiotics [7]. No clinical study favors the sole prescription of antibiotics for the treatment of peri-implant disease.

3.2.1. Systemic Antibiotics Delivery

Consensus from the 8th European Workshop on Periodontology stressed the fact that randomized clinical trials are required to test the role of supportive antimicrobial therapy on treatment results of peri-implant pathology [37]. An uncontrolled study done by Mombelli has evaluated the role of systemic antimicrobial therapy with of non-surgical therapy in the treatment of peri-implantitis. The result exhibited that the combination of local debridement and disinfection combined with a systemic antimicrobial therapy can improve peri-implantitis lesion [38]. A recent study has reported that there is no impact of adjunctive systemic antibiotics on treatment success of implants with a non-modified surface. Whereas they found a conclusive effect on the treatment of implants with a modified surface [39].

In one of the *in-vitro* study the biofilm-coated implants were treated with different antibiotics: **1)** gentamicin **2)** vancomycin **3)** gentamicin + rifampin or vancomycin + rifampin. The results revealed that systemic ceftriaxone alone was ineffective, a combination of systemic ceftriaxone and local tobramycin was significantly better than other groups. All implants treated with systemic ceftriaxone and local gentamicin were sterile [40].

In the case of generalized issue, antibiotic regimen should be prescribed on the basis of collected microbiological information. Lang *et al.*, propose the antibiotic regimes as follows: systemic ornidazole 500 mg twice a day for ten days or metronidazole 250 mg thrice a day for ten days or a once daily combination of metronidazole 500 mg and amoxicillin 375 mg for ten days [41]. The studies conducted by Hallstrom *et al.*, in 2012 had used systemic antibiotic azithromycin for 4 days. After 6 months of follow up, there was an improvement only in oral hygiene but this study could not support its claim with authentication materials [42].

3.2.2. Local Antibiotic Delivery

The advantages of local administration of antibiotics as compared to systemic antibiotics delivery are: the high concentrations at the local site, the reduced risk for side and adverse effects, no chance of drug interaction, reduced risk of the antibiotic-resistant bacteria.

The study conducted by Schwarz *et al.*, revealed that mechanical debridement by plastic curettes in addition with antiseptic (0.2% chlorhexidine) therapy may bring about statistically significant improvement in clinical parameters of the peri-implantitis at 6 months in comparison with baseline, for the treatment of peri-implantitis [43].

Renvert *et al.*, assessed the treatment in 32 patients, comparing minocycline microspheres and chlorhexidine gel with mechanical debridement. Post-one-year follow-up in both study group revealed improvement in plaque index, pocket depth and bleeding on probing [44]. The case-cohort study by Salvi *et al.*, evaluates effects of locally delivered minocycline microspheres in peri-implantitis cases. At the end of 12 months, the period author found that there was a marked decline in bleeding on probing, Pocket depth and a significant gain in the clinical attachment level [45].

A randomized, single-blind controlled trial conducted by Büchter *et al.*, on 28 partially edentulous patients, for 5.2 years to examine the additional clinical effects of 8.5% doxycycline. Mechanical treatment was given to the control group whereas mechanical treatment plus local doxycycline was employed in the test group. At end of 18 weeks of the study, significant reduction in Bleeding on probing and CAL in doxycycline group was reported as compared to the control group [46].

If it is made mandatory that mechanical and antiseptic protocols are followed prior to administering antibiotic therapy, it is most likely then that shallow peri-implant infection may be effectively controlled using antibiotics [7].

3.3. Implant Surface Decontamination

The techniques for implant surface decontamination are divided into two core groups: chemical and physical. The latter is again separated into mechanical and laser decontamination techniques. Photodynamic therapy falls into either category because it uses laser light to promote the cytotoxicity use chemical agents,

3.3.1. Physical Methods

3.3.1.1. Mechanical

The objective of mechanical decontamination of implant surface is to eliminate the toxic products, so as to produce a surface which is compatible for the re-osseointegration. Implantoplasty is a technique that eliminates surface roughness together with thread to facilitate oral hygiene maintenance around the implant. A study done by Romeo *et al.* showed improvements in clinical and radiological parameters compared with those without implantoplasty [47]. Use of sandblasting technique on implant surfaces makes them less vulnerable to bacterial adhesion, the possible reason may be the modification of the surface texture [48]. Plastic curettes produce minimal or no damage at all to the implant surface when compared to the use of metallic curettes [49]. A review accomplished that bicarbonate air-powder abrasion systems and physiological saline acquire the best outcome for eliminating endotoxins from implant surface [50].

3.3.1.2. Laser Decontamination

Decontamination by the laser is based on the thermal effect. Er: YAG laser studied extensively in recent years and the result revealed that it has bactericidal effects without damage implant surfaces [51]. Results from the study done by Schwarz *et al.*, revealed that the Er: YAG laser has limited efficacy to a 6-month period, chiefly for advanced peri-implantitis lesions. It was further recommended that a single course of Er: YAG laser may not be sufficient for accomplishing a stable therapy, supplementary use of the Er: YAG laser and/or osseous regenerative techniques, might be required to attain more stable therapy outcomes [52]. The results from the study showed that Nd: YAG and Ho: YAG lasers bring into about significant alteration to the surfaces studied, so not recommended for decontamination [53]. A literature review concluded that the use of CO₂ and diode lasers are effective in decontamination without producing alterations to the implant surfaces [54].

3.3.1.3. Photodynamic Therapy

It is a technique that uses a photosensitizing substance with a laser. The byproduct produced is able to destroy the bacterial cells. PDT exhibited more efficiency for eliminating bacteria from implant surfaces than laser irradiation alone [55]. Results from an *in vitro* study combining photosensitization by toluidine blue solution and soft laser revealed that eradication of microbes was possible from the titanium surfaces without modification of the same [56].

3.3.2. Chemical Methods

A chemical decontamination method includes the use of various anti-microbial agents like chlorhexidine, tetracycline or minocycline, citric acid, hydrogen peroxide, and phosphoric acid, as an adjunct with mechanical debridement. Application of citric acid (40%) with pH 1 for 30-60 seconds on hydroxyapatite surfaces demonstrated its conclusive efficacy as agent for the reduction of microbial growth [52]. Machined titanium surface was shown to be decontaminated more efficiently by the applications of tetracycline than any other surface types.

In an *in vitro* experiment, titanium alloy and hydroxyapatite specimens were contaminated with endotoxin and then the specimens were treated with citric acid, chlorhexidine gluconate, hydrogen peroxide, chloramine T, stannous fluoride, tetracycline-HCl, sterile water, a plastic sonic scaler tip, and an air-powder abrasive unit to decontaminate the surface. The results of the experiment revealed that 60-second polish with sterile water demonstrated its efficacy to eliminate considerable amounts of lipopolysaccharide in comparison with untreated surfaces. The air powder abrasive was able to remove a considerable amount of lipopolysaccharide from titanium specimen in comparison with other treatment options. Citric acid showed the better result when used for the treatment of hydroxyapatite surfaces. Electron microscopic examination revealed increased surface roughness of the hydroxyapatite when treated with citric acid, chlorhexidine gluconate, hydrogen peroxide, tetracycline HCl, stannous fluoride or polymyxin B [57]. In one of the experimental animal study different surface decontamination methods, (I) air-powder abrasive followed by citric acid application, (II) air-powder abrasive alone, (III) saline soaked gauze followed by citric acid application, and (IV) gauze

soaked alternately in 0.1% chlorhexidine and saline were evaluated clinically, radiographically and histologically. The result of the experiment revealed that there was no significant difference between any of the methods used [58].

A literature review by Claffey *et al.*, in which he assessed diverse decontamination protocols using sterile saline solution, chlorhexidine, citric acid, and hydrogen peroxide, were unsuccessful to confirm any significant difference in the efficacy of different agents [59]. Most *in vivo* studies use empirical combinations of chemical agents and mechanical procedures with or without systemic antibiotic treatment.

4. POST DELIVERY MAINTENANCE

A comprehensive maintenance regime with satisfactory home care is important for the long-term success and survival of dental implant [60]. Prosthetic design of the restoration should facilitate oral hygiene by the patients as home care measure. Over contoured prosthesis and too deep placed dental implants hinders with oral hygiene maintenance. Presence of band of keratinized gingiva around implant improves oral hygiene maintained by the patient, thus maintaining a good peri-implant health [61]. It has been concluded from a recent study that peri-implant inflammation was less likely to progress into peri-implantitis in patients who had regular maintenance [62].

5. LIMITATIONS OF ANTIMICROBIAL THERAPY

Evidence from the available studies shows that local or systemic therapy for peri-implantitis has a beneficial effect on the treatment outcome [63]. Although there are studies available that point out the limitations of local therapy. The design of the implant plays a crucial role in the treatment outcome of local therapy. Hollow cylinder implants with advanced peri-implantitis are difficult to treat by local therapy because bacterial contamination of the inner surface of these implants is a major hurdle for the elimination of contamination.

CONCLUSION

In some cases, after local therapy the peri-implant soft tissue morphology favors plaque retention, an added surgical intervention is required to alter tissue morphology to prevent reinfection. Regenerative periodontal therapy in addition to the local antimicrobial therapy showed improved osseointegration [64, 65].

CONSENT FOR PUBLICATION

Not applicable.

CONFLICT OF INTEREST

The authors declare no conflict of interest, financial or otherwise.

ACKNOWLEDGEMENTS

Declared none.

REFERENCES

- [1] Algraffee H, Borumandi F, Cascarini L. Peri-implantitis. Br J Oral Maxillofac Surg 2012; 50(8): 689-94. [<http://dx.doi.org/10.1016/j.bjoms.2011.11.020>] [PMID: 22197573]
- [2] el Askary AS, Meffert RM, Griffin T. Why do dental implants fail? Part I. Implant Dent 1999; 8(2): 173-85. [<http://dx.doi.org/10.1097/00008505-199908020-00011>] [PMID: 10635160]
- [3] Weiss CM, Weiss A. Principles and practice of implant dentistry. St. Louis: Mosby 2001.
- [4] Misch CE. Dental implant prosthetics. St. Louis: Elsevier-Mosby 2005.
- [5] Porter JA, von Fraunhofer JA. Success or failure of dental implants? A literature review with treatment considerations. Gen Dent 2005; 53(6): 423-32. [PMID: 16366052]
- [6] Smeets R, Henningsen A, Jung O, Heiland M, Hammächer C, Stein JM. Definition, etiology, prevention and treatment of peri-implantitis: A review. Head Face Med 2014; 10: 34. [<http://dx.doi.org/10.1186/1746-160X-10-34>] [PMID: 25185675]
- [7] Prathapachandran J, Suresh N. Management of peri-implantitis. Dent Res J (Isfahan) 2012; 9(5): 516-21. [<http://dx.doi.org/10.4103/1735-3327.104867>] [PMID: 23559913]
- [8] Renvert S, Giovannoli J-L. Peri-implantitis. Paris: Quintessence International 2012.

- [9] Wilson V. An insight into peri-implantitis: A systematic literature review. *Prim Dent J* 2013; 2(2): 69-73. [<http://dx.doi.org/10.1308/205016813806144209>] [PMID: 23726497]
- [10] Schwarz F, Sahn N, Becker J. Aktuelle aspekte zur therapie periimplantärer entzündungen. *Die Quintessenz* 2008; 59(5): 521-30.
- [11] Hämmerle CH, Brägger U, Bürgin W, Lang NP. The effect of subcrestal placement of the polished surface of ITI implants on marginal soft and hard tissues. *Clin Oral Implants Res* 1996; 7(2): 111-9. [<http://dx.doi.org/10.1034/j.1600-0501.1996.070204.x>] [PMID: 9002829]
- [12] Mombelli A, Müller N, Cionca N. The epidemiology of peri-implantitis. *Clin Oral Implants Res* 2012; 23(Suppl. 6): 67-76. [<http://dx.doi.org/10.1111/j.1600-0501.2012.02541.x>] [PMID: 23062130]
- [13] Heitz-Mayfield LJ. Peri-implant diseases: Diagnosis and risk indicators. *J Clin Periodontol* 2008; 35(8)(Suppl.): 292-304. [<http://dx.doi.org/10.1111/j.1600-051X.2008.01275.x>] [PMID: 18724857]
- [14] Rams TE, Link CC Jr. Microbiology of failing dental implants in humans: Electron microscopic observations. *J Oral Implantol* 1983; 11(1): 93-100. [PMID: 6584637]
- [15] Ting M, Craig J, Balkin BE, Suzuki JB. Peri-implantitis: A comprehensive overview of systematic reviews. *J Oral Implantol* 2018; 44(3): 225-47. [<http://dx.doi.org/10.1563/aaid-joi-D-16-00122>] [PMID: 29182489]
- [16] Listgarten MA, Helldén L. Relative distribution of bacteria at clinically healthy and periodontally diseased sites in humans. *J Clin Periodontol* 1978; 5(2): 115-32. [<http://dx.doi.org/10.1111/j.1600-051X.1978.tb01913.x>] [PMID: 350909]
- [17] Leonhardt A, Renvert S, Dahlén G. Microbial findings at failing implants. *Clin Oral Implants Res* 1999; 10(5): 339-45. [<http://dx.doi.org/10.1034/j.1600-0501.1999.100501.x>] [PMID: 10551058]
- [18] Kalykakis GK, Mojon P, Nisengard R, Spiekermann H, Zafiropoulos GG. Clinical and microbial findings on osseo-integrated implants; comparisons between partially dentate and edentulous subjects. *Eur J Prosthodont Restor Dent* 1998; 6(4): 155-9. [PMID: 10596616]
- [19] Hultin M, Gustafsson A, Hallström H, Johansson LA, Ekfeldt A, Klinge B. Microbiological findings and host response in patients with peri-implantitis. *Clin Oral Implants Res* 2002; 13(4): 349-58. [<http://dx.doi.org/10.1034/j.1600-0501.2002.130402.x>] [PMID: 12175371]
- [20] Kocar M, Seme K, Hren NI. Characterization of the normal bacterial flora in peri-implant sulci of partially and completely edentulous patients. *Int J Oral Maxillofac Implants* 2010; 25(4): 690-8. [PMID: 20657863]
- [21] van Winkelhoff AJ. Antibiotics in the treatment of peri-implantitis. *Eur J Oral Implantology* 2012; 5(Suppl.): S43-50. [PMID: 22834393]
- [22] Charalampakis G, Leonhardt Å, Rabe P, Dahlén G. Clinical and microbiological characteristics of peri-implantitis cases: A retrospective multicentre study. *Clin Oral Implants Res* 2012; 23(9): 1045-54. [<http://dx.doi.org/10.1111/j.1600-0501.2011.02258.x>] [PMID: 22092339]
- [23] Becker W, Becker BE, Newman MG, Nyman S. Clinical and microbiologic findings that may contribute to dental implant failure. *Int J Oral Maxillofac Implants* 1990; 5(1): 31-8. [PMID: 2391137]
- [24] George K, Zafiropoulos G-GK, Murat Y, Hubertus S, Nisengard RJ. Clinical and microbiological status of osseointegrated implants. *J Periodontol* 1994; 65(8): 766-70. [<http://dx.doi.org/10.1902/jop.1994.65.8.766>] [PMID: 7965553]
- [25] Berglundh T, Zitzmann NU, Donati M. Are peri-implantitis lesions different from periodontitis lesions? *J Clin Periodontol* 2011; 38(Suppl. 11): 188-202. [<http://dx.doi.org/10.1111/j.1600-051X.2010.01672.x>] [PMID: 21323715]
- [26] Ata-Ali J, Candel-Marti ME, Flichy-FernándezAJ, Peñarrocha-Oltra D, Balaguer-Martinez JF, PeñarrochaDiago M. Peri-implantitis: associated microbiota and treatment. *Med Oral Patol Oral Cir Bucal* 2011; 16: 937-43. [<http://dx.doi.org/10.4317/medoral.17227>]
- [27] Shibli JA, Melo L, Ferrari DS, Figueiredo LC, Faveri M, Feres M. Composition of supra- and subgingival biofilm of subjects with healthy and diseased implants. *Clin Oral Implants Res* 2008; 19(10): 975-82. [<http://dx.doi.org/10.1111/j.1600-0501.2008.01566.x>] [PMID: 18828812]
- [28] Heitz-Mayfield LJ, Lang NP. Comparative biology of chronic and aggressive periodontitis vs. peri-implantitis. *Periodontol* 2000 2010; 53: 167-81. [<http://dx.doi.org/10.1111/j.1600-0757.2010.00348.x>] [PMID: 20403112]
- [29] Quirynen M, De Soete M, van Steenberghe D. Infectious risks for oral implants: A review of the literature. *Clin Oral Implants Res* 2002; 13(1): 1-19. [<http://dx.doi.org/10.1034/j.1600-0501.2002.130101.x>] [PMID: 12005139]

- [30] Salvi GE, Fürst MM, Lang NP, Persson GR. One-year bacterial colonization patterns of *Staphylococcus aureus* and other bacteria at implants and adjacent teeth. *Clin Oral Implants Res* 2008; 19(3): 242-8. [<http://dx.doi.org/10.1111/j.1600-0501.2007.01470.x>] [PMID: 18177429]
- [31] Apse P, Ellen RP, Overall CM, Zarb GA. Microbiota and crevicular fluid collagenase activity in the osseointegrated dental implant sulcus: A comparison of sites in edentulous and partially edentulous patients. *J Periodontol Res* 1989; 24(2): 96-105. [<http://dx.doi.org/10.1111/j.1600-0765.1989.tb00863.x>] [PMID: 2542514]
- [32] Karbach J, Callaway A, Kwon YD, d'Hoedt B, Al-Nawas B. Comparison of five parameters as risk factors for peri-mucositis. *Int J Oral Maxillofac Implants* 2009; 24(3): 491-6. [PMID: 19587872]
- [33] Lindhe J, Meyle J. Peri-implant diseases: Consensus report of the Sixth European Workshop on Periodontology. *J Clin Periodontol* 2008; 35(8)(Suppl.): 282-5. [<http://dx.doi.org/10.1111/j.1600-051X.2008.01283.x>] [PMID: 18724855]
- [34] Sanz M, Chapple IL. Clinical research on peri-implant diseases: Consensus report of working group 4. *J Clin Periodontol* 2012; 39(Suppl. 12): 202-6. [<http://dx.doi.org/10.1111/j.1600-051X.2011.01837.x>] [PMID: 22533957]
- [35] Matarasso S, Quaremba G, Coraggio F, Vaia E, Cafiero C, Lang NP. Maintenance of implants: An *in vitro* study of titanium implant surface modifications subsequent to the application of different prophylaxis procedures. *Clin Oral Implants Res* 1996; 7(1): 64-72. [<http://dx.doi.org/10.1034/j.1600-0501.1996.070108.x>] [PMID: 9002824]
- [36] Karring ES, Stavropoulos A, Ellegaard B, Karring T. Treatment of peri-implantitis by the Vector system. *Clin Oral Implants Res* 2005; 16(3): 288-93. [<http://dx.doi.org/10.1111/j.1600-0501.2005.01141.x>] [PMID: 15877748]
- [37] Sanz M, Chapple IL. Clinical research on peri-implant diseases: Consensus report of working group 4. *J Clin Periodontol* 2012; 39(Suppl. 12): 202-6. [<http://dx.doi.org/10.1111/j.1600-051X.2011.01837.x>] [PMID: 22533957]
- [38] Mombelli A, Lang NP. Antimicrobial treatment of peri-implant infections. *Clin Oral Implants Res* 1992; 3(4): 162-8. [<http://dx.doi.org/10.1034/j.1600-0501.1992.030402.x>] [PMID: 1298430]
- [39] Carcuac O, Derks J, Charalampakis G, Abrahamsson I, Wennström J, Berglundh T. Adjunctive systemic and local antimicrobial therapy in the surgical treatment of peri-implantitis: A randomized controlled clinical trial. *J Dent Res* 2016; 95(1): 50-7. [<http://dx.doi.org/10.1177/0022034515601961>] [PMID: 26285807]
- [40] van der Horst AS, Medda S, Ledbetter E, *et al.* Combined local and systemic antibiotic treatment is effective against experimental *Staphylococcus aureus* peri-implant biofilm infection. *J Orthop Res* 2015; 33(9): 1320-6. [<http://dx.doi.org/10.1002/jor.22910>] [PMID: 25877525]
- [41] Lang NP, Wilson TG, Corbet EF. Biological complications with dental implants: Their prevention, diagnosis and treatment. *Clin Oral Implants Res* 2000; 11(Suppl. 1): 146-55. [<http://dx.doi.org/10.1034/j.1600-0501.2000.011S1146.x>] [PMID: 11168263]
- [42] Hallström H, Persson GR, Lindgren S, Olofsson M, Renvert S. Systemic antibiotics and debridement of peri-implant mucositis. A randomized clinical trial. *J Clin Periodontol* 2012; 39(6): 574-81. [<http://dx.doi.org/10.1111/j.1600-051X.2012.01884.x>] [PMID: 22571225]
- [43] Schwarz F, Sculean A, Bieling K, Ferrari D, Rothamel D, Becker J. Two-year clinical results following treatment of peri-implantitis lesions using a nanocrystalline hydroxyapatite or a natural bone mineral in combination with a collagen membrane. *J Clin Periodontol* 2008; 35(1): 80-7. [<http://dx.doi.org/10.1111/j.1600-051X.2007.01168.x>] [PMID: 18173402]
- [44] Renvert S, Lessem J, Dahlén G, Lindahl C, Svensson M. Topical minocycline microspheres *versus* topical chlorhexidine gel as an adjunct to mechanical debridement of incipient peri-implant infections: A randomized clinical trial. *J Clin Periodontol* 2006; 33(5): 362-9. [<http://dx.doi.org/10.1111/j.1600-051X.2006.00919.x>] [PMID: 16634959]
- [45] Salvi GE, Persson GR, Heitz-Mayfield LJ, Frei M, Lang NP. Adjunctive local antibiotic therapy in the treatment of peri-implantitis II: Clinical and radiographic outcomes. *Clin Oral Implants Res* 2007; 18(3): 281-5. [<http://dx.doi.org/10.1111/j.1600-0501.2007.01377.x>] [PMID: 17355354]
- [46] Büchter A, Meyer U, Kruse-Lösler B, Joos U, Kleinheinz J. Sustained release of doxycycline for the treatment of peri-implantitis: Randomised controlled trial. *Br J Oral Maxillofac Surg* 2004; 42(5): 439-44. [<http://dx.doi.org/10.1016/j.bjoms.2004.06.005>] [PMID: 15336770]
- [47] Romeo E, Ghisolfi M, Murgolo N, Chiapasco M, Lops D, Vogel G. Therapy of peri-implantitis with resective surgery. A 3-year clinical trial on rough screw-shaped oral implants. Part I: Clinical outcome. *Clin Oral Implants Res* 2005; 16(1): 9-18. [<http://dx.doi.org/10.1111/j.1600-0501.2004.01084.x>] [PMID: 15642026]
- [48] Duarte PM, Reis AF, de Freitas PM, Ota-Tsuzuki C. Bacterial adhesion on smooth and rough titanium surfaces after treatment with different instruments. *J Periodontol* 2009; 80(11): 1824-32. [<http://dx.doi.org/10.1902/jop.2009.090273>] [PMID: 19905952]

- [49] Mengel R, Meer C, Flores-de-Jacoby L. The treatment of uncoated and titanium nitride-coated abutments with different instruments. *Int J Oral Maxillofac Implants* 2004; 19(2): 232-8. [PMID: 15101595]
- [50] Sánchez-Gárce MA, Gay-Escoda C. Periimplantitis. *Med Oral Patol Oral Cir Bucal* 2004; 9(Suppl.): 9-74, 63-69. [PMID: 15580138]
- [51] Kreisler M, Kohnen W, Marinello C, *et al.* Bactericidal effect of the Er:YAG laser on dental implant surfaces: An *in vitro* study. *J Periodontol* 2002; 73(11): 1292-8. [<http://dx.doi.org/10.1902/jop.2002.73.11.1292>] [PMID: 12479633]
- [52] Schwarz F, Sculean A, Bieling K, Ferrari D, Rothamel D, Becker J. Two-year clinical results following treatment of peri-implantitis lesions using a nanocrystalline hydroxyapatite or a natural bone mineral in combination with a collagen membrane. *J Clin Periodontol* 2008; 35(1): 80-7. [<http://dx.doi.org/10.1111/j.1600-051X.2007.01168.x>] [PMID: 18173402]
- [53] Kreisler M, Götz H, Duschner H, D'Hoedt B. Effect of Nd:YAG, Ho:YAG, Er:YAG, CO₂, and GaAlAs laser irradiation on surface properties of endosseous dental implants. *Int J Oral Maxillofac Implants* 2002; 17(2): 202-11. [PMID: 11958402]
- [54] Romanos GE, Gutknecht N, Dieter S, Schwarz F, Crespi R, Sculean A. Laser wavelengths and oral implantology. *Lasers Med Sci* 2009; 24(6): 961-70. [<http://dx.doi.org/10.1007/s10103-009-0676-1>] [PMID: 19430724]
- [55] Marotti J, Tortamano P, Cai S, Ribeiro MS, Franco JE, de Campos TT. Decontamination of dental implant surfaces by means of photodynamic therapy. *Lasers Med Sci* 2013; 28(1): 303-9. [<http://dx.doi.org/10.1007/s10103-012-1148-6>] [PMID: 22790655]
- [56] Hayek RR, Araújo NS, Gioso MA, *et al.* Comparative study between the effects of photodynamic therapy and conventional therapy on microbial reduction in ligature-induced peri-implantitis in dogs. *J Periodontol* 2005; 76(8): 1275-81. [<http://dx.doi.org/10.1902/jop.2005.76.8.1275>] [PMID: 16101358]
- [57] Zablotzky M, Diedrich D, Meffert R, Wittrig E. Detoxification of the endotoxin infected hydroxylapatite coated implant surface. *Int J Oral Maxillofac Implants* 1991; 8: 45-50.
- [58] Schou S, Holmstrup P, Jørgensen T, *et al.* Implant surface preparation in the surgical treatment of experimental peri-implantitis with autogenous bone graft and ePTFE membrane in cynomolgus monkeys. *Clin Oral Implants Res* 2003; 14(4): 412-22. [<http://dx.doi.org/10.1034/j.1600-0501.2003.00912.x>] [PMID: 12869003]
- [59] Claffey N, Clarke E, Polyzois I, Renvert S. Surgical treatment of peri-implantitis. *J Clin Periodontol* 2008; 35(8)(Suppl.): 316-32. [<http://dx.doi.org/10.1111/j.1600-051X.2008.01277.x>] [PMID: 18724859]
- [60] Mombelli A. Microbiology and antimicrobial therapy of peri-implantitis. *Periodontol* 2000 2002; 28: 177-89. [<http://dx.doi.org/10.1034/j.1600-0757.2002.280107.x>] [PMID: 12013341]
- [61] Wang WC, Lagoudis M, Yeh CW, Paranhos KS. Management of peri-implantitis - A contemporary synopsis. *Singapore Dent J* 2017; 38: 8-16. [<http://dx.doi.org/10.1016/j.sdj.2017.10.001>] [PMID: 29229078]
- [62] Lin GH, Chan HL, Wang HL. The significance of keratinized mucosa on implant health: A systematic review. *J Periodontol* 2013; 84(12): 1755-67. [<http://dx.doi.org/10.1902/jop.2013.120688>] [PMID: 23451989]
- [63] Costa FO, Takenaka-Martinez S, Cota LO, Ferreira SD, Silva GL, Costa JE. Peri-implant disease in subjects with and without preventive maintenance: A 5-year follow-up. *J Clin Periodontol* 2012; 39(2): 173-81. [<http://dx.doi.org/10.1111/j.1600-051X.2011.01819.x>] [PMID: 22111654]
- [64] Hämmerle CHF, Fourmousis I, Winkler JR, Weigel C, Brägger U, Lang NP. Successful bone fill in late peri-implant defects using guided tissue regeneration. A short communication. *J Periodontol* 1995; 66(4): 303-8. [<http://dx.doi.org/10.1902/jop.1995.66.4.303>] [PMID: 7782987]
- [65] Jovanovic SA. The management of peri-implant breakdown around functioning osseointegrated dental implants. *J Periodontol* 1993; 64: 1176-83. [<http://dx.doi.org/10.1902/jop.1993.64.11s.1176>]