

The Open Dentistry Journal

Content list available at: https://opendentistryjournal.com



CASE REPORT

Periodontal Surgery Intervention for Gingival Smile Correction - Case Report

Beatriz S. Sangalette^{1,*}, Larissa V. Vieira¹, Felippo R. Verri², Leandro R. Mestrener³, Sandra R. Mestrener³, Gustavo L. Toledo⁴, Miriam Graziela Magro⁵ and Fernanda F. Piras⁶

Abstract:

Introduction:

The success of anterior rehabilitation requires more skills than knowledge. It is necessary that the professional has updates on a new approach to obtain the best result considering the high degree of the exigency of these cases. The relationship between red and white esthetic is known and consolidated in the literature. Then, to achieve success in an esthetic smile is indispensable to apply periodontal surgery associated with restorative technique.

Methods.

In this report, a 28-year-old female patient sought care in a private clinic with a major cosmetic complaint due to disproportion of the clinical crown and gingival smile.

Result

After planning, a clinical crown increase was performed, followed by the labial repositioning technique after the healing time of the initial surgery.

Conclusion:

It can be concluded that some of the surgical techniques, demonstrated in the literature, for gingival correction are feasible when correctly indicated. The best esthetic results will be achieved when the professional can understand the necessity to correct the disharmony of white and red esthetic

Keywords: Mouth rehabilitation, Gingivectomy, Esthetics, Dental, Dentistry, Periodontics.

Article History Received: August 19, 2019 Revised: November 30, 2019 Accepted: December 18, 2019

1. INTRODUCTION

The dentogingival relationship is a key issue for smile harmony, since, under conditions of imbalance, it impairs esthetics and, therefore, it affects the individual's self-esteem [1]. Studies deal with the correlation between the excessive vertical exposure of the gingiva and its possible causes, such as hypertrophy of the upper lip lifting muscles, vertical maxillary excess, lower upper lip length, among several other factors [2]

The treatment of this alteration varies according to its etio-

logy and diagnosis, ranging from minimally invasive therapies, such as botulinum toxin type A, to more invasive surgical procedures [3, 4]. The flap surgery techniques for gingival recontouring have been widely used to reestablish esthetics in cases of the gingival smile, but in some cases it is necessary to be associated with other procedures, aiming at patient's satisfaction and favorable prognosis in the long term [5].

The choice of the surgical approaching type will depend on factors such as medical history and current condition, patient's age and, obviously, the amount of exposed gingiva [1]

Among the various procedures described, the objective of this case was to report the correction of one gingival smile

Department of Dentistry, Marília University - UNIMAR. Av. Higino Muzi Filho, nº 1001, CEP 17525-902, Marília, SP, Brazil

²Department of Dental Materials and Prosthodontics Araçatuba, Dental School, UNESP. Rua José Bonifácio, 1193, CEP 16015-050, Araçatuba, SP, Brazil

³Aracatuba Dental School, UNESP. Rua José Bonifácio, 1193, CEP 16015-050, Aracatuba, SP, Brazil

⁴Department Bucomaxillofacial Surgery, State University of North Paraná - UENP. Av. Getúlio Vargas, n° 850, CEP 86400-000, Jacarezinho, Paraná. Brazil

⁵Department of Endodontics, Marília University - UNIMAR. Av. Higino Muzi Filho, nº 1001, CEP 17525-902, Marília, SP, Brazil

Department of Periodontics, Marília University - UNIMAR. Av. Higino Muzi Filho, nº 1001, CEP 17525-902, Marília, SP, Brazil

^{*} Address correspondence to this author at the Department of Dentistry, Marília University - UNIMAR. Av. Higino Muzi Filho, nº 1001, CEP 17525-902, Marília, SP, Brazil; Tel: (19) 99455-8417; E-mail: beatrizsangalett@gmail.com

through the association of two techniques of gingival surgeries.

2. CASE REPORT

A female patient, 28 years old, diagnosed with leucoderma, sought care in a private clinic with a cosmetic main complaint, due to disproportion of clinical crown and gingival smile (Fig. 1).

A clinical examination was performed, wherein the anamnesis patient did not raise any other complaints, in addition to the one previously described, and denied the presence of underlying diseases. In the physical examination, a disharmony of the regular concave arch and absence of gingival zenith in elements 11 and 21 were observed, but the gingiva presented a healthy appearance with orange peel and light pink color (Fig. 2).

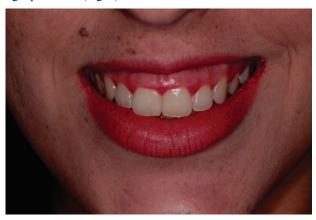

Fig. (1). Initial appearance of the smile.

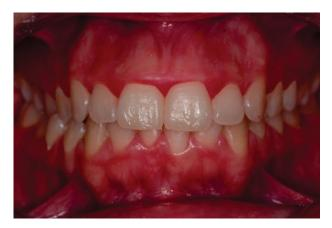

Fig. (2). Disharmony in the regular concave arch, alteration in the gingival Zenith.

2.1. Proposed Treatment

After a clinical and complimentary examination, surgical treatment was proposed by initially increasing the clinical crown of elements 13 to 23, recommending the use of internal bevel flap surgery (Figs. 3-5). After 90 days of healing, the measurements were taken to perform the technique of lip repositioning, in order to re-establish the esthetics of the smile completely.

The distance between the cervical region of the tooth and

the total exposure of the gingiva was measured using forcedsmile, resulting in 5mm value (Fig. 6). The mucogingival junction was drawn with a sterile copy pencil, which was the lower limit, and the upper extremity double the measurement obtained initially, in other words, 10 mm in order to preserve the keratinized gingiva (Fig. 7). The procedure was followed by the completion of submucous infiltrative terminal anesthesia, tissue seizure and incision with a blade, which was first performed in the lower border and then in the upper border until complete excision of the delimited area (Fig. 8, 9). With the assistance of the Metzenbaum scissors, the tissue was divulged to reach the periosteum and incised in order to preserve its integrity, since the next step was the repositioning of the tissue (Fig. 10). The muscle attachment and later the mucosa were first sutured, both with polyglactin suture thread (Fig. 11).

In the seven-day postoperative period, the patient presented a normal healing appearance; there was an absence of secondary infections and no complaints related to the surgical procedure (Fig. 12).

3. FOLLOW UP

In both, three months (Fig. 13) and then one year and a half follow-up (Fig. 14-16), the patient demonstrated satisfaction, improvement in self-esteem, harmonic smile without excess gingival exposure and presence of satisfactory gingival architecture with only 1 mm of gingival exposure.

4. DISCUSSION

In this report, the patient presented a major cosmetic complaint due to esthetic alteration in her smile. After clinical examination, surgical treatment was proposed, since it demonstrates a favorable prognosis in the long term. The first healing intention was observed, which denotes the use of internal bevel since the external bevel technique generates healing by second intention. However, the botulinum toxin type A is a possible minimally invasive treatment, but there is no guarantee of longevity since the toxin is absorbed by the organism in a period of 3 to 4 months, when the neuromuscular connections are re-established [3, 4].

Therefore, two surgical procedures were performed, the first being the conventional internal beveling method in order to regularize the gingival zenith, thus providing a regular gingival concave arch. Then, the first healing intention was observed. However, it was necessary to associate it with the technique of lip repositioning, because the exposed gingiva band was extremely wide, and it was not possible to correct only with the crown increasing technique. Literature has shown favorable results when surgical techniques are associated with these cases, which demonstrate the relevance of this report for contribution with the scientific area [6, 7].

Regarding the cosmetics features, the patient had a visible band of 5mm gingiva, which is out of standards considered esthetic. In the literature, the smile is considered pleasant in which the upper lip touches the cervical of the superior incisors, thus, the amount of exposed gingiva is a direct influence on the esthetics of the smile [8, 9]. In agreement with these data, it is noticed that the main complaint of the patient during anamnesis was concerning the gingival smile, which considered the same disharmony.



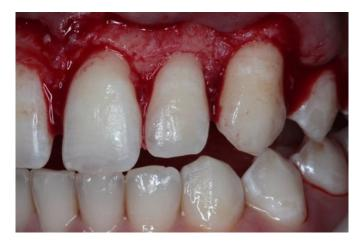

Fig. (3). Front view of the initial surgery internal bevel flap surgery.

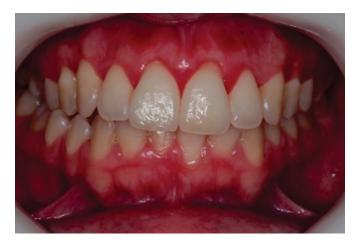

Fig. (4). Post-operative 60 days after the clinical crown increase.

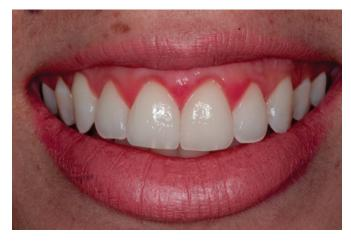

Fig. (5). After flap surgery for gingival recontouring. With a 60-day postoperative period, gingival excess is still present after A gingivectomy.

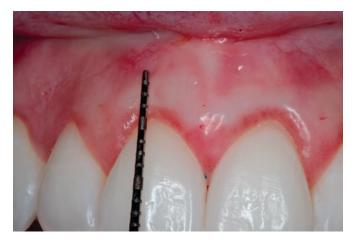

Fig. (6). Examination of the gum area exposed during the smile.

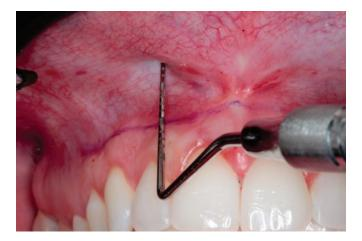

Fig. (7). Measurement for Lip Repositioning Technique, wherefrom the 5mm obtained previously, the value for demarcation of the upper limit was doubled.

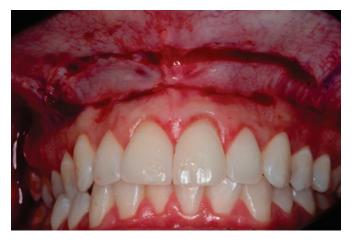

Fig. (8). Complete incision of the tissue to be removed from the demarcation lines.

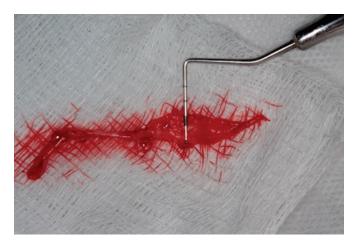

Fig. (9). Tissue excised compared to the reference of Willis's Millimeter Probe.

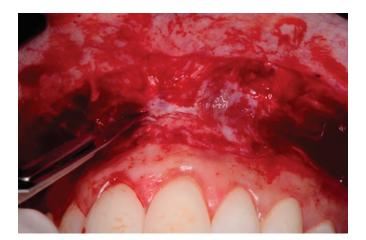

Fig. (10). Periostial incision.

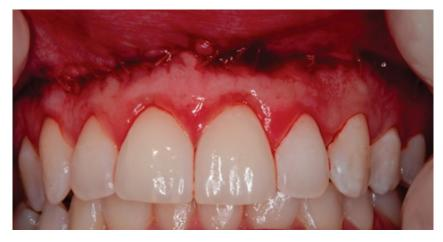

Fig. (11). Synthesis of the region after the procedure.

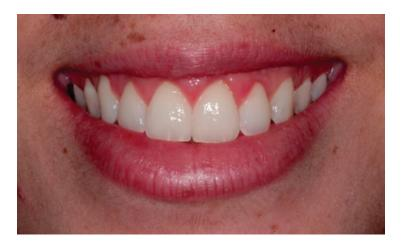

Fig. (12). Post-operative of 7 days.

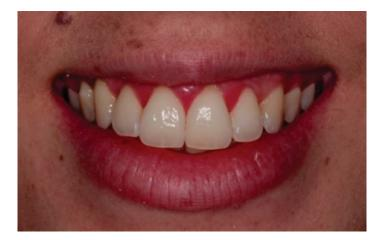

Fig. (13). Postoperative 6 months after the repositioning of the lips.

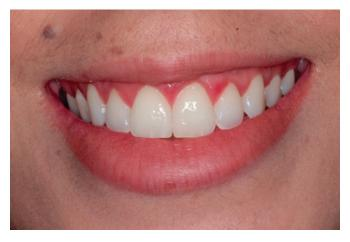

Fig. (14). Follow-up a year and 6 months.

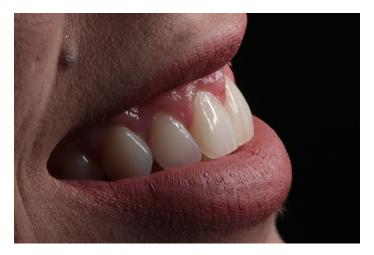

Fig. (15). Lateral view, follow-up a year and 6 months.

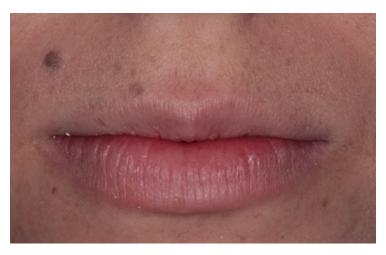

Fig. (16). Rest position photo of the patient in follow-up a year and 6 months.

The proposed treatment plan re-established the harmony of white and red esthetic showing favorable results during the follow-up of the patient, without any kind of operative complications, which indicates the viability of the association of the techniques used when correctly indicated.

CONCLUSION

It can be concluded that some of the surgical techniques, demonstrated in the literature, for gingival correction are feasible when correctly indicated. The best esthetic results will be achieved when the professional can understand the necessity to correct the disharmony of white and red esthetic.

ETHICS APPROVAL AND CONSENT TO PARTICIPATE

Not applicable.

HUMAN AND ANIMAL RIGHTS

Not applicable.

CONSENT FOR PUBLICATION

The participants provided written informed consent involved in this study.

STANDARD FOR REPORTING

Care guidelines and methodology were followed to conduct the study.

FUNDING

None.

CONFLICT OF INTEREST

The authors declare no conflict of interest, financial or otherwise.

ACKNOWLEDGEMENTS

For the contribution of translation and revision of the Portuguese language into the English language, we thank the language teacher Bruno Oliver and the native Michael Zeigler.

REFERENCES

- Dutra MB, Ritter DE, Borgatto A, Derech CDA, Rocha R. Influencia da exposição gengival na estética do sorriso. Dental Press J Orthod 2011; 16: 111-8.
 [http://dx.doi.org/10.1590/S2176-94512011000500017]
- [2] Pires CV, Souza CGLG, Menezes SAF. Procedimentos plásticos periodontais em paciente com sorriso gengival- relato de caso. R Periodontia 20: 48-53.
- [3] Magro AKD, Calza SC, Lauxen J, Santos R, Valcanaia TDC, Magro ED. Tratamento do sorriso gengival com toxina botulínica tipo A: relato de caso. RFO 2015; 20: 81-7.
- Pedron IG, Mangano A. Gummy smile correction using botulinum toxin with respective gingival surgery. J Dent (Shiraz) 2018; 19(3): 248-52.
 [PMID: 30175196]

- [5] Faria GJ, Barra SG, Vieira TR, Oliveira PAD. A importância do planejamento multidisciplinar para correção do sorriso gengival: relato de caso clínico. FOL 2015; 25: 61-5.
- [6] Storrer CLM, Valverde FKB, Santos FR, Deliberador TM. Treatment of gummy smile: Gingival recontouring with the containment of the elevator muscle of the upper lip and wing of nose. A surgery innovation technique. J Indian Soc Periodontol 2014; 18(5): 656-60. [http://dx.doi.org/10.4103/0972-124X.142468] [PMID: 25425832]
- [7] Littuma GJS, Souza HCM, Peñarrieta GM, Magini RS, Saba-Chujfi E. Lip repositioning technique with smile elevator muscle containment-A novel cosmetic approach for gummy smile: case report. Comped of continuing education in dentistry 1995; 38: 9-12.
- [8] Goldman HM. Gingivectomy; indications, contraindications, and method. Am J Orthod Oral Surg 1946; 32(Oral Surg): 323-6. [http://dx.doi.org/10.1016/0096-6347(46)90065-8] [PMID: 21027628]
- [9] Malakar M, Das S. Gengivectomy: A review article. Int J Sci Res (Ahmedabad) 2018; 7: 15.

© 2020 Sangalette et al.

This is an open access article distributed under the terms of the Creative Commons Attribution 4.0 International Public License (CC-BY 4.0), a copy of which is available at: (https://creativecommons.org/licenses/by/4.0/legalcode). This license permits unrestricted use, distribution, and reproduction in any medium, provided the original author and source are credited.