

# The Open Dentistry Journal

Content list available at: https://opendentistryjournal.com



# CASE REPORT

# Improving Oral Surgery: A Workflow Proposal to Create Custom 3D Templates for Surgical Procedures

Matteo Peditto<sup>1</sup>, Riccardo Nucera<sup>1</sup>, Erasmo Rubino<sup>1</sup>, Antonia Marcianò<sup>2</sup>, Marco Bitto<sup>1</sup>, Antonio Catania<sup>1</sup> and Giacomo Oteri<sup>1,\*</sup>

#### Abstract:

#### Background:

Computer-guided technologies are adopted in various fields of surgery to limit invasiveness and obtain patient benefits in terms of surgery duration and post-operative course. Surgical templates realized through CAD/CAM technologies are widely diffused in implant dentistry. The aim of this work is to propose, beyond implantology, the feasibility of application of 3D printed surgical templates in oral surgery procedures requiring osteotomies (like maxillary cyst enucleation and tooth disimpaction) in order to obtain accurate surgeries, avoid anatomical damage of surrounding structures and decrease patient's morbidity, using a simple, low-cost protocol of fabrication.

## Objective:

To provide a reliable CAD-CAM workflow for the realization of surgical templates in oral surgery.

#### Methods:

Three clinical scenarios are described: A maxillary canine disimpaction, a mandibular cyst removal, and an orthodontic miniscrew placement. Each one was managed using custom surgical templates realized using the proposed workflow. A Stereolithography (STL) file of maxillary structures was obtained by the use of a 3D medical image processing software (Materialise Mimics 20.0) a segmentation toolbox acquiring RX volumes by Cone-Beam Computed Tomography (CBCT). Digital models of the teeth, acquired as STL files directly, are imported in the same 3D medical image processing freeware (Materialise Mimics 20.0) to merge STL files of maxillary structures and teeth. Data are transported into Blue Sky Plan 4.0 (Blue Sky Bio, LLC), a software for 3D implant guides fabrication, together with the DICOM images package of maxillary volumes to carry out the pre-surgical treatment planning. Anatomical structures at risk are identified; a contour of ideal incision shape and bone osteotomy extent is drawn. Finally, the resulting three-dimensional guide is digitally generated and the surgical guide printed. The resulting 3D template shows the following major features: teeth support, flap management and bone osteotomy design.

## Results:

The proposed work-flow aided the surgeon in both pre-operative and intra-operative work phases through accurate virtual planning and the fabrication of precise surgical guides to be used in oral surgery practice. In each clinical scenario, the use of custom 3D templates allowed better control of the osteotomy planes and flap management. No adverse events occurred during both surgical and healing phases.

#### Conclusion:

The proposed digital workflow represents a reliable and straightforward way to produce a surgical guide for oral surgery procedures. These templates represent a versatile tool in maxillary cyst enucleations, tooth disimpaction, and other surgical procedures, increasing accuracy, minimizing surgical complications, and decreasing patient's morbidity.

Keywords: CAD/CAM, Computer-assisted, Guided surgery, Oral surgery, Surgical template, 3D printing.

Article History	Received: September 19, 2019	Revised: December 02, 2019	Accepted: December 18, 2019
-----------------	------------------------------	----------------------------	-----------------------------

Department of Biomedical and Dental Sciences, Morphological and Functional Images, University of Messina, Policlinico G. Martino, Messina, Italy

<sup>&</sup>lt;sup>2</sup>Department of Clinical and Experimental Medicine, University of Messina, Policlinico G. Martino, Messina, Italy

#### 1. INTRODUCTION

Computer-Aided technologies (CAx) [1] are widely adopted in various fields of medicine, providing different tools in the design, analysis, and manufacture of several products intended for both surgical and non-surgical procedures, thanks to their accuracy [2 - 5].

In dentistry, 3-D printed templates, developed through Computer-Aided Design/Computer-Aided Manufacturing (CAD/CAM) workflows, have been successfully used in orthodontics, endodontics, prosthodontics, orthognathic surgery, oral surgery, and most of all, implant surgery [6 - 11].

Surgical templates represent a link between preliminary virtual planning and the actual surgical treatment, simplifying the approach to the procedure and enabling surgeons to carry it out in a more predictable, more conservative way, thus leading to better outcomes [12 - 14].

Therefore, the typical surgical paradigm, whereby the view of the surgical area achieved through tissue exposure is strictly needed, becomes progressively less mandatory [15].

In recent years, prosthetically-driven implant surgery has been emphasized for its different upsides, such as long-term stability of peri-implant hard and soft tissues, favorable esthetic outcomes, and better prosthetic design, avoiding non-retrievable cemented restorations in favor of screw-retained solutions [16 - 19]. Prosthetically-driven implant positioning has to account for different aspects, such as the desired inter-implant distance, tooth-to-implant distance and implant depth, [15, 20, 21] and, consequently, requires an accurate preliminary virtual planning, further highlighting the pivotal role of computer-guided surgical protocols.

According to the literature, two protocols exist for guided implant surgery: Computer-guided surgery, or static protocol, and computer-navigated surgery, or dynamic protocol [22].

According to the static protocol, the implant position is transferred from virtual planning based on computerized tomographic data straight to a surgical guide, which does not allow intra-operative modifications of the fixture position [15, 22 - 24].

Dynamic surgery utilizes surgical navigation systems to reproduce the virtual implant position, additionally allowing for intra-operative modifications of the fixture position [15, 23] Computer-navigated surgery is beyond the scope of this paper and will not, therefore be further described.

Static systems tend to be more accurate than their dynamic counterpart [24], although an exact comparison is not possible since most studies on computer-assisted surgical protocols are preclinical, thus allowing more precise measurements and excluding intraoperative variables, such as patient's movements, the presence of blood/saliva, and others [23].

In consideration of their supporting structures, three types of In consideration of their supporting structures, three types of surgical guides can be distinguished: tooth-supported templates, in which the surgical guide is placed on the remaining teeth; mucosa-supported templates, placed on top of the mucosa; bone-supported templates, positioned on the bone after mucoperiosteal flap elevation.

According to the literature, tooth-supported surgical guides are the most reliable, [25 - 27] while bone-supported ones show the highest inaccuracy [15, 24]. Different methods have been introduced to produce surgical guide from virtual planning data, such as the conversion of radiographic templates to surgical templates through mechanical positioning devices or drilling machines and a computer transformation algorithm, [28, 29] or CAD-CAM workflows to generate stereolithographic templates (rapid prototyping) [30].

Digital model acquisition represents the first step toward CAD/CAM manufacturing [31].

An alternative to conventional plaster casts, digital models show several benefits, such as improvements in efficiency and precision of treatment planning, [31] facilitated data storage, reproducibility, [32 - 34] better treatment documentation, and better communication with either patient, laboratory, or other professionals [32, 35].

They can be produced directly, *via* intraoral scanning, or indirectly, using extraoral scanners.

This work aims to propose, beyond implantology, the application of 3D printed templates in oral surgery procedures requiring osteotomies and/ or minimally invasive flaps. Three clinical scenarios are presented to describe the different steps of the workflow used to realize customized surgical templates for oral surgery procedures.

## 2. METHODS

The proposed workflow for surgical templates production is composed of different steps, as described below:

- 1 DICOM CBCT scan file importation and 3-dimensional rendering in a 3D-imaging software;
- 2 CBCT 3-D rendering alignment to the digital model STL;
  - 3 Render/STL files merging;
- 4 Merged file exportation in a virtual planning software and alignment to CBCT's DICOM data;
  - 5 Surgical template realization;
  - 6 Surgical procedure.

The patient undergoes a maxillary CBCT scan with a Field of View (FOV) chosen in accord with anatomic and surgical needs. Additionally, a direct or indirect digital impression of dental arches is acquired. In this study, a plaster model from an alginate impression was digitalized *via* extraoral scanning.

After collection, radiographic data were imported in a dedicated software. For our surgical planning protocol, the software of choice was Mimics (Materialise NV, Leuven, Belgium), a commonly used commercial package designed for

<sup>\*</sup> Address correspondence to this author at the Department of Biomedical and Dental Sciences, Morphological and Functional Images, University of Messina, Policlinico G. Martino, Messina, via Consolare Valeria 1, Messina, Italy; Tel: +390902216910; E-mail: giacomo.oteri@unime.it

medical image processing [36]. The MIMICS software converts DICOM files into a proprietary format, presenting the data in axial, coronal, sagittal, and 3-dimensional reconstructions [37].

Using its "segmentation mode", a 3-dimensional render of the jaws (either one or both) is then produced. To further improve the render quality, it is possible to use the "Smooth" and "Reduce" tools.

The STL model file is then imported and superimposed to the render using the "Alignment" tool. Once paired and correctly aligned, the CBCT render is selected, and the portion including the teeth's surfaces is cut and deleted. This way it is possible to discard low-quality tooth rendition of dental surfaces generated from the CBCT DICOM file in favor of a more detailed and better defined one, acquired from the digital model STL and to overcome the impression anatomical limits.

The two files are then merged, creating a single 3-dimensional reconstruction containing info from both the radiographical exam (bone structures) and the digital model (teeth surfaces) (Fig. 1).

Following this step, the merged file is exported in a virtual planning software. In the proposed workflow, the Authors used the freeware Blue Sky Plan® (Blue Sky Bio LLC, Grayslake, IL), a medical device that allows the practitioner to view and reformat images acquired from computerized tomography and digital scanning. To verify the correctness of the DICOM render/STL alignment, the merged file is paired with the DICOM file obtained from the CBCT scan and aligned. With correct execution, the files should overlap without significant discrepancies (Fig. 2).

Surgical guide production is then performed in the Blue Sky Plan, according to the software's routine (Fig. 3).

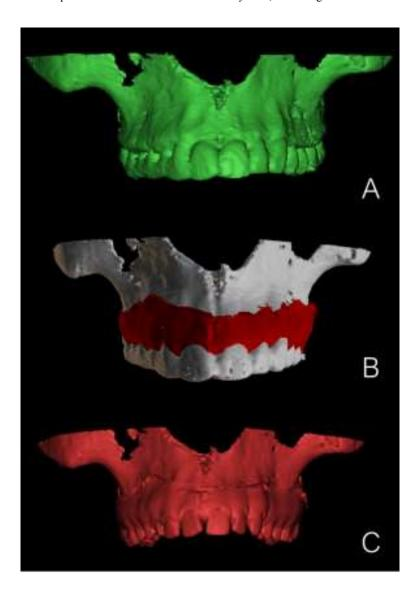

Fig. (1). A. CBCT 3D rendering; B. CBCT-Digital model superimposition; C. Merged file.

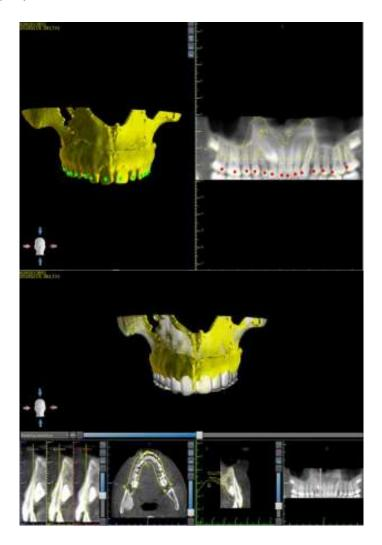

Fig. (2). Merged file alignment to CBCT's DICOM data.

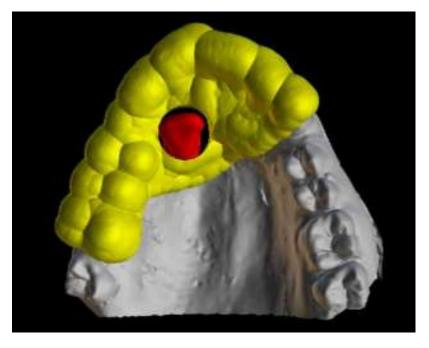

Fig. (3). Surgical guide realization.

Guide contours corresponding to osteotomy lines are drawn using software dedicated tools, with custom fixtures as reference pins, whenever a bone trap is requested.

Finally, the resulting STL file is sent to the laboratory for guide realization. In the case series described below, the surgical templates were printed using a Form 2 SLA Desktop 3D printer (FormLabs Inc., Somerville, MA, USA) and resin drying was accelerated using BB Cure Dental UV chamber (Meccatronicore, Trento, Italy).

In order to provide better comprehension of this digital workflow, three case reports are presented below. All the three patients were treated by the Oral Surgery Unit of the Department of Biomedical and Dental Sciences and Morphofunctional Imaging of the University of Messina. A single oral surgeon performed all surgeries.

#### 3. CASE REPORTS

#### 3.1. Clinical Scenario A

A 13-year-old male, in good health, was referred by the Orthodontics Unit complaining about the presence of the upper right primary canine, that was not correctly exfoliated and was still retained and was firm. However, the patient did not like the discrepancies between the upper left canine and the right one, that appeared smaller and greyish. A final complaint regarded the upper incisors misalignment, which he perceived as highly unaesthetic. No significant medical history was found, nor any extraoral abnormality detected. There was no history of trauma or surgical procedure related to the head or face. The Orthopantomogram (OPT) confirmed the upper right canine impaction, thus a Cone-Beam Computed Tomography (CBCT) was prescribed to assess the tridimensional characteristics of the canine impaction. The CBCT highlighted the mesioangular endosteal impaction of the canine, positioned with its crown adjacent to the lateral incisor root. In consideration of this clinical scenario, an orthodontic-surgical approach was chosen to comply with the patient's functional and aesthetic needs. No antibiotic prophylaxis was administered prior to the surgical procedure. The surgical template was therefore produced with a round-shaped window to identify the profile of the impacted crown. The toothsupported template extended from the first right molar to the upper left canine, to provide sufficient stability and structural integrity. Following local anesthesia with mepivacaine hydrochloride 2% with adrenaline 1:100,000, soft tissue removal was performed by the use of a diode laser (Sirolaser Blue (Sirona Dental Systems GmbH Bensheim, Germany)). A piezosurgical device (Surgysonic II, Esacrom, Imola, Italy) was used to erode the thin palatal bone shield and expose the crown of the impacted tooth Fig. (4). The primary upper right canine was then removed. The access to the impacted teeth was maintained during post-surgical healing to promote passive tooth eruption using a periodontal dressing. Dietary and oral hygiene instructions were given, and soft tissue healing was monitored over the following 3 weeks. No adverse events occurred during this time.

The delayed placement of an auxiliary attachment was performed after ten days Fig. (5).

#### 3.2. Clinical Scenario B

A 32-year-old female, non-smoker and affected by ulcerative colitis, came to observation referring paresthesia of the lower incisors and chin area. Orthopantomography revealed the presence of a radiolucent area in the interforaminal region, diagnosed as an odontogenic cyst. A dental CT exam was then prescribed to plan cyst removal. The lesion extended from the apex of the right lower lateral incisor to the left lower lateral incisor, with no sign of dehiscence of both the buccal and lingual cortical plates.

According to the workflow steps, a plaster model was poured, digitalized, and then combined with CT 3-dimensional render to ultimately realize a surgical guide with a rectangular-shaped window Fig. (6).

Once infiltration alveolar nerve block was performed, a full-thickness paramarginal mucoperiosteal flap was reflected, and the surgical guide positioned. The osteotomy was then performed using Esacrom Surgysonic II and its ES007T tip (thickness: 0.6mm, operative length: 12mm, length by the angle: 14mm) and the bone trap removed to gain access to the lesion Fig. (7). The cyst was enucleated using the ES003AT (ø: 4.5mm, operative length: 7.4mm, length by the angle: 11mm) and ES003BT (ø: 4.5mm, operative length: 7.4mm, length by the angle: 13mm) for the initial elevation of the cystic membrane, that was completed by the use of Prichard periosteal elevator. After enucleation, two small holes were drilled in both the removed bone trap and the vestibular cortical plate. The trap was then put back in place and kept in position using resorbable sutures. Wound closure was obtained through simple interrupted stitches with a 5.0 size nylon suture (Ethilon1, Ethicon Inc., Somerville, NJ) removed seven days

Clinical and radiological follow-up at one year showed no sign of relapse.

# 3.3. Clinical Scenario C

An 18-year-old male, in good health, was referred by the Orthodontics Unit for a palatal expansion treatment. The intraoral and extraoral examination highlighted a Class III malocclusion, with a concave profile and a bilateral buccal crossbite. Remarkable discrepancy between the retruded maxilla and the protruded mandible was associated with constriction of the maxilla.

Treatment of choice was the Miniscrew-assisted Rapid Palatal Expansion (MARPE), which consists of the placement of two orthodontic screws in the palatal processes of maxillary bone in order to obtain skeletal anchorage of an expansion device. The planned position of the screw is crucial for correct appliance of forces able to open the median palatal suture.

Therefore, a dental CT was required to correctly choose the insertion site. After data processing and surgical guide realization Fig. (8), two orthodontics screws (OrthoEasy Pal, 8mm x 1.7mm, Forestadent) were placed in the rugae region Fig. (9). and the expander then placed and cemented Fig. (10). The miniscrews showed no noticeable change in position throughout the expansion phase. Expansion was terminated at 6 weeks, with a 9.3 mm increase in intermolar width.

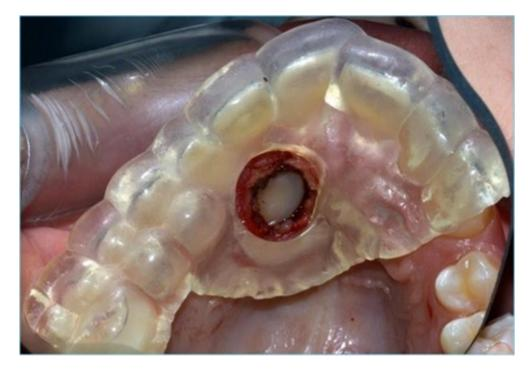

Fig. (4). Impacted tooth exposed crown.

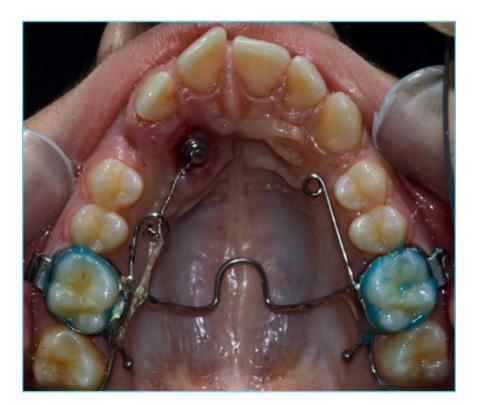

Fig. (5). An auxiliary attachment was placed after ten days.

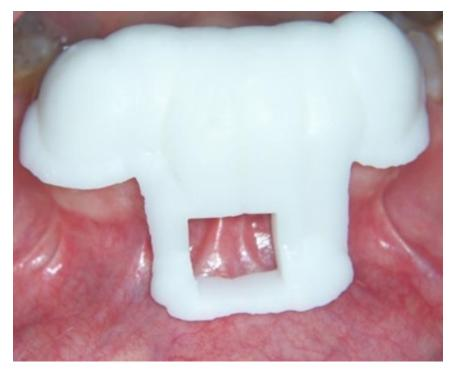

Fig. (6). Surgical template with a rectangular-shaped window.

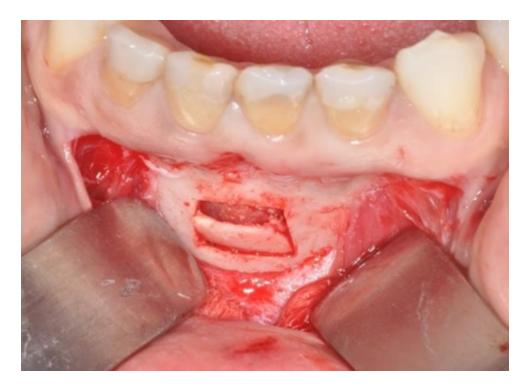

 $\label{Fig. (7). Bone trap before removal.}$ 

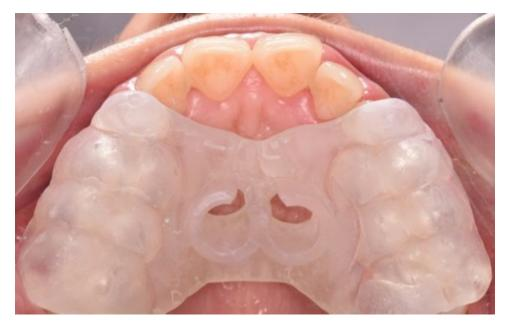

Fig. (8). Surgical guide.

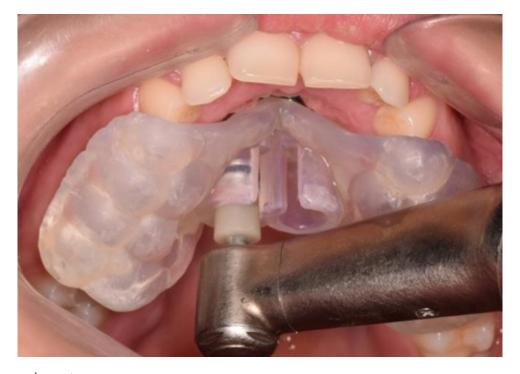

Fig. (9). Miniscrews placement.

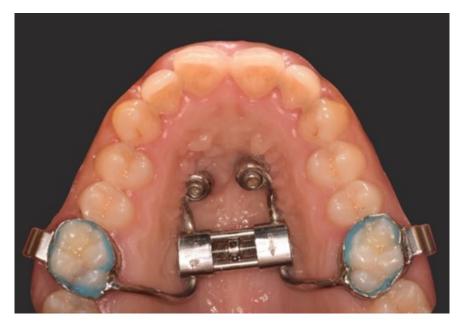

Fig. (10). Palatal expander.

The expander was kept in position for an additional 3 months to allow bone formation in the separated palatal suture, thus stabilizing the result. No sign of soft tissue inflammation around the miniscrews was detected during the treatment.

#### CONCLUSION

The objective of the study was to present a specific workflow to be applied by Oral Surgery Units when planning surgical oral treatment. In oral surgery, the preparation of the osteotomy window is crucial, size, design, and position may affect the intra- and post-surgical complication rates. The use of 3D system techniques surgery can provide useful intra-operative guidance and may help to further increase the accuracy of the surgery and patient safety, reducing the risk of surgical complication related to incision size and extent of the osteotomy. This paper shows the successful application of a simple, low-cost digital workflow to different clinical scenarios, like tooth disimpaction, cyst removal, and miniscrew insertion. Clinical trials are needed to better evaluate the efficacy of the proposed protocol.

# ETHICS APPROVAL AND CONSENT TO PARTICIPATE

Not applicable.

#### **HUMAN AND ANIMAL RIGHTS**

No animals/humans were used in the study that are the basis of this research.

# CONSENT FOR PUBLICATION

Not applicable.

# STANDARD FOR REPORTING

Care guidelines and methodology were followed to conduct the study.

#### **FUNDING**

None.

#### CONFLICT OF INTEREST STATEMENT

The authors declare no conflict of interest, financial or otherwise.

#### ACKNOWLEDGEMENTS

Declared none.

#### REFERENCES

- Dankwort CW, Weidlich R, Guenther B, Blaurock JE. Engineer's CAx education-it's not only CAD. Comput Aided Des 2004; 36: 1439-50.
   [http://dx.doi.org/10.1016/j.cad.2004.02.011]
- [2] Kernen F, Benic GI, Payer M, Filippi A. Accuracy of three-dimensional printed templates for guided implant placement based on matching a surface scan with CBCT. Clin Implant Dent Relat Res 2016; 18(4): 762-8.13. [http://dx.doi.org/10.1111/cid.12348]
- [3] Yamashita M, Matsumoto N, Cho B, et al. Registration using 3D-printed rigid templates outperforms manually scanned surface matching in image-guided temporal bone surgery. Int J CARS 2016; 11(11): 2119-27.
- [http://dx.doi.org/10.1007/s11548-016-1441-0] [PMID: 27299347]
- [4] Zhang N, Liu S, Hu Z, Hu J, Zhu S, Li Y. Accuracy of virtual surgical planning in two-jaw orthognathic surgery: Comparison of planned and actual results. Oral Surg Oral Med Oral Pathol Oral Radiol 2016; 122(2): 143-51.
  - [http://dx.doi.org/10.1016/j.oooo.2016.03.004] [PMID: 27209483]
- [5] Rudolph H, Salmen H, Moldan M, et al. Accuracy of intraoral and extraoral digital data acquisition for dental restorations. J Appl Oral Sci 2016; 24(1): 85-94. [http://dx.doi.org/10.1590/1678-775720150266] [PMID: 27008261]
- [6] Sun J, Zhang FQ. The application of rapid prototyping in prosthodontics. J Prosthodont 2012; 21(8): 641-4. [http://dx.doi.org/10.1111/j.1532-849X.2012.00888.x] [PMID: 228234711
- [7] Hems E, Knott NJ. 3D printing in prosthodontics. FDJ 2014; 5(4): 152-7.
  - [http://dx.doi.org/10.1308/204268514X14096686726120]
- [8] Patel S, Aldowaisan A, Dawood A. A novel method for soft tissue retraction during periapical surgery using 3D technology. A case

- report. Int Endod J 2017; 50(8): 813-22. [http://dx.doi.org/10.1111/iej.12701] [PMID: 27632716]
- [9] Liu A, Xue GH, Sun M, et al. 3D printing surgical implants at the clinic: An experimental study on anterior cruciate ligament reconstruction. Sci Rep 2016; 6(57): 21704. [http://dx.doi.org/10.1038/srep21704] [PMID: 26875826]
- [10] Shaheen E, Sun Y, Jacobs R, Politis C. Three-dimensional printed final occlusal splint for orthognathic surgery: Design and validation. Int J Oral Maxillofac Surg 2017; 46(1): 67-71. [http://dx.doi.org/10.1016/j.ijom.2016.10.002] [PMID: 27815012]
- [11] Ye S, Zhao S, Wang W, Jiang Q, Yang X. A novel method for periapical microsurgery with the aid of 3D technology: A case report. BMC Oral Health 2018; 18(1): 85. [http://dx.doi.org/10.1186/s12903-018-0546-y] [PMID: 29747636]
- [12] Qin Z, Zhang Z, Li X, Wang Y, Wang P, Li J. One-Stage treatment for maxillofacial asymmetry with orthognathic and contouring surgery using virtual surgical planning and 3D-printed surgical templates. J Plast Reconstr Aesthet Surg 2018. [PMID: 30228074]
- [13] He D, Du W, Li J, Liu L, Luo E. Clinical feasibility and efficiency of a 3-dimensional printed surgical template for mandibular angle osteotomy and mandibular angle splitting osteotomy. Br J Oral Maxillofac Surg 2018; 56(7): 594-9. [http://dx.doi.org/10.1016/j.bjoms.2018.06.008] [PMID: 29960744]
- [14] Suomalainen A, Stoor P, Mesimäki K, Kontio RK. Rapid prototyping modelling in oral and maxillofacial surgery: A two year retrospective study. J Clin Exp Dent 2015; 7(5): e605-12. [http://dx.doi.org/10.4317/jced.52556] [PMID: 26644837]
- [15] D'haese J, Ackhurst J, Wismeijer D, De Bruyn H, Tahmaseb A. Current state of the art of computer-guided implant surgery. Periodontol 2000 2017; 73(1): 121-33. [http://dx.doi.org/10.1111/prd.12175] [PMID: 28000275]
- [16] Buser D, Bornstein MM, Weber HP, Grütter L, Schmid B, Belser UC. Early implant placement with simultaneous guided bone regeneration following single-tooth extraction in the esthetic zone: A crosssectional, retrospective study in 45 subjects with a 2- to 4-year followup. J Periodontol 2008; 79(9): 1773-81. [http://dx.doi.org/10.1902/jop.2008.080071] [PMID: 18771381]
- [17] Buser D, Halbritter S, Hart C, Bornstein MM. Gr\u00e9utter L, Chappuis V, Belser UC. Early implant placement with simultaneous guided bone regeneration following singletooth extraction in the esthetic zone: 12-month results of a prospective study with 20 consecutive patients. J Periodontol 2009; 80: 152-62.
- [http://dx.doi.org/10.1902/jop.2009.080360] [PMID: 19228101]

  [18] Buser D, Wittneben J, Bornstein MM. Gr€utter L, Chappuis V, Belser UC. Stability of contour augmentation and esthetic outcomes of implant-supported single crowns in the esthetic zone: 3-year results of a prospective study with early implant placement post extraction. J Periodontol 2011; 82: 342-9.

  [http://dx.doi.org/10.1902/jop.2010.100408] [PMID: 20831371]
- [19] Linkevicius T, Puisys A, Vindasiute E, Linkeviciene L, Apse P. Does residual cement around implant-supported restorations cause periimplant disease? A retrospective case analysis. Clin Oral Implants Res 2013; 24(11): 1179-84. [PMID: 22882700]
- [20] Hermann JS, Schoolfield JD, Schenk RK, Buser D, Cochran DL. Influence of the size of the microgap on crestal bone changes around titanium implants. A histometric evaluation of unloaded non-submerged implants in the canine mandible. J Periodontol 2001; 72(10): 1372-83. [http://dx.doi.org/10.1902/jop.2001.72.10.1372] [PMID: 11699479]
- [21] Tarnow DP, Cho SC, Wallace SS. The effect of inter-implant distance on the height of inter-implant bone crest. J Periodontol 2000; 71(4): 546-9. [http://dx.doi.org/10.1902/jop.2000.71.4.546] [PMID: 10807116]
- [22] Hämmerle CH, Stone P, Jung RE, Kapos T, Brodala N. Consensus

- statements and recommended clinical procedures regarding computerassisted implant dentistry. Int J Oral Maxillofac Implants 2009; 24(Suppl.): 126-31. [PMID: 19885440]
- [23] Tahmaseb A, Wismeijer D, Coucke W, Derksen W. Computer technology applications in surgical implant dentistry: A systematic review. Int J Oral Maxillofac Implants 2014; 29(Suppl.): 25-42. [http://dx.doi.org/10.11607/jomi.2014suppl.g1.2] [PMID: 24660188]
- [24] Jung RE, Schneider D, Ganeles J, et al. Computer technology applications in surgical implant dentistry: A systematic review. Int J Oral Maxillofac Implants 2009; 24(Suppl.): 92-109.
  [PMID: 19885437]
- [25] Geng W, Liu C, Su Y, Li J, Zhou Y. Accuracy of different types of computer-aided design/computer-aided manufacturing surgical guides for dental implant placement. Int J Clin Exp Med 2015; 8(6): 8442-9. [PMID: 26309497]
- [26] Ozan O, Turkyilmaz I, Ersoy AE, McGlumphy EA, Rosenstiel SF. Clinical accuracy of 3 different types of computed tomographyderived stereolithographic surgical guides in implant placement. J Oral Maxillofac Surg 2009; 67(2): 394-401. [http://dx.doi.org/10.1016/j.joms.2008.09.033] [PMID: 19138616]
- [27] Turbush SK, Turkyilmaz I. Accuracy of three different types of stereolithographic surgical guide in implant placement: An in vitro study. J Prosthet Dent 2012; 108(3): 181-8. [http://dx.doi.org/10.1016/S0022-3913(12)60145-0] [PMID: 22944314]
- [28] Widmann G, Widmann R, Widmann E, Jaschke W, Bale RJ. vitro accuracy of a novel registration and targeting technique for imageguided template production Clin Oral Implants Res 2005; 16: 502-8.
- [29] Widmann G, Bale RJ. Accuracy in computer-aided implant surgery-a review. Int J Oral Maxillofac Implants 2006; 21(2): 305-13.
  [PMID: 16634503]
- [30] Nayar S, Bhuminathan S, Bhat WM. Rapid prototyping and stereolithography in dentistry. J Pharm Bioallied Sci 2015; 7(Suppl. 1): S216-9. [http://dx.doi.org/10.4103/0975-7406.155913] [PMID: 26015715]
- [31] Sason GK, Mistry G, Tabassum R, Shetty O. A comparative evaluation of intraoral and extraoral digital impressions: An in vivo study. J Indian Prosthodont Soc 2018; 18(2): 108-16. [http://dx.doi.org/10.4103/jips.jips\_224\_17] [PMID: 29692563]
- [32] Flügge TV, Schlager S, Nelson K, Nahles S, Metzger MC. Precision of intraoral digital dental impressions with iTero and extraoral digitization with the iTero and a model scanner. Am J Orthod Dentofacial Orthop 2013; 144(3): 471-8. [http://dx.doi.org/10.1016/j.ajodo.2013.04.017] [PMID: 23992820]
- [33] Dalstra M, Melsen B. From alginate impressions to digital virtual models: Accuracy and reproducibility. J Orthod 2009; 36(1): 36-41. [http://dx.doi.org/10.1179/14653120722905] [PMID: 19286874]
- [34] Stevens DR, Flores-Mir C, Nebbe B, Raboud DW, Heo G, Major PW. Validity, reliability, and reproducibility of plaster vs. digital study models: Comparison of peer assessment rating and Bolton analysis and their constituent measurements. Am J Orthod Dentofacial Orthop 2006; 129(6): 794-803. [http://dx.doi.org/10.1016/j.ajodo.2004.08.023] [PMID: 16769498]
- [35] Hajeer MY, Millett DT, Ayoub AF, Siebert JP. Applications of 3D imaging in orthodontics: part II. J Orthod 2004; 31(2): 154-62. [http://dx.doi.org/10.1179/146531204225020472] [PMID: 15210932]
- [36] Jermyn M, Ghadyani H, Mastanduno MA, et al. Fast segmentation and high-quality three-dimensional volume mesh creation from medical images for diffuse optical tomography. J Biomed Opt 2013; 18(8): 86007.
  - [http://dx.doi.org/10.1117/1.JBO.18.8.086007] [PMID: 23942632]
- [37] Pham AM, Rafii AA, Metzger MC, Jamali A, Strong EB. Computer modeling and intraoperative navigation in maxillofacial surgery. Otolaryngol Head Neck Surg 2007; 137(4): 624-31. [http://dx.doi.org/10.1016/j.otohns.2007.06.719] [PMID: 17903581]

#### © 2020 Peditto et al.

This is an open access article distributed under the terms of the Creative Commons Attribution 4.0 International Public License (CC-BY 4.0), a copy of which is available at: (https://creativecommons.org/licenses/by/4.0/legalcode). This license permits unrestricted use, distribution, and reproduction in any medium, provided the original author and source are credited.