



The Open Orthopaedics Journal

Content list available at: <https://openorthopaedicsjournal.com>



CASE REPORT

Solitary Epiphysial Enchondroma of the Proximal Humerus Causing Growth Deficiency in a 13-Year-Old Boy Lengthened over Intramedullary Nail

G. Ulrich Exner^{1*}, Luca Mazzucchelli², Francesca Napoli³ and Christian Candrian³

¹Department of Orthopaedie Zentrum Zuerich ozz, Zurich, Switzerland Seestrasse 259, CH 8038 Zurich, Switzerland

²Department of Patologia Clinica, Locarno, Switzerland Via Inselva 24, CH 6601 Locarno 1, Switzerland

³Department of Ospedale Regionale di Lugano Civico, Lugano, Switzerland Via Tesserete 46, CH 6903 Lugano, Switzerland

Abstract:

A 13-year-old boy complained of shortness of his left arm with the desire for lengthening.

The X-Ray showed the enlarged ellipsoid shaped humeral epiphysis in varus position and irregular joint surface. The MRI documented a distorted bone structure involving the complete epiphysis, overgrowth of the tuberosities and partial closure of the physis. MR-angiography revealed normally appearing vessel formation; however, a biopsy was recommended to rule out a vascular malformation. A tru-cut needle biopsy confirmed the diagnosis of enchondromatous changes.

As the patient felt strongly disturbed by the shortness of his arm, lengthening was performed using the fully inserted magnetic driven Precice^R nail.

Conclusion:

This case is of interest as epiphysial enchondromas are rare and complete involvement of the proximal humeral epiphysis causing growth deficiency to our knowledge has never been described before. Lengthening using a device penetrating the cartilaginous region is debatable; however, so far, sarcomatous dedifferentiation in epiphysial enchondromas has not been described.

Keywords: Epiphysial Enchondroma, Humerus, Growth Deficiency, Lengthened, Magnetic driven nail, Elliptoid shaped.

Article History

Received: September 20, 2019

Revised: December 17, 2019

Accepted: December 20, 2019

1. INTRODUCTION

Solitary epiphysial enchondromas are rare. Of 761 cases of enchondromas reviewed at the (Armed Forces Institute of Pathology and Walter Reed Army Medical Center,) only 33 cases were located in the epiphysis; the most frequent location was the proximal humerus with 8 of them in the humeral head and 2 in the tuberculi [1]. The enchondromas usually involve only parts of the epiphysis, e.g. [1 - 3]. No reference precisely states the total extent of the intraepiphysial enchondromas; according to the figures of the different publications only one case completely involved the epiphysis in a case of a distal fibula enchondroma [1]. A 23-month-old girl with a large solitary epiphysial enchondroma of the femoral head is presented by the study [2]. The patient was informed that data concerning his case would be submitted for publication, and he provided consent.

* Address correspondence to this author at the Orthopaedie Zentrum Zuerich ozz, Zurich, Switzerland Seestrasse 259, CH 8038 Zurich;
E-mail: guexner@gmail.com

2. CASE REPORT

At age 13, 6/12 years, the patient consulted a pediatric surgeon because of the shortness of his left upper arm with a strong desire for lengthening. Physical examination was normal except for the upper arm length difference of about 11 cm, about one-third of the length of the right normal humerus and mildly limited range of motion. The possibility of lengthening using an external fixator was discussed. X-Ray documentation for planning then revealed the impressive changes of the proximal humerus (Fig. 1), which were further studied by CT (Fig. 2) and MRI (Figs. 3 and 4) showing the complete involvement of the proximal humeral epiphysis including the tuberculi. To prove the diagnosis and rule out a vascular malformation component, a tru-cut core biopsy was performed revealing lobulated cartilaginous tissue compatible with enchondroma (Fig. 5).

As the patient continued to ask for lengthening, the option of using an internal device was proposed.

In the literature, no dedifferentiation of epiphysial

enchondromas into sarcomatous changes has been reported; it, therefore, appeared permissible to cross the enchondroma to use the fully inserted Precice^R nail for lengthening, which minimally interferes with soft tissue structures.

A total lengthening of 13 cm was required to achieve equal length at maturity, including about 2.5 cm of remaining growth in the right proximal humeral physis. The maximum telescoping of the presently available Precice^R humerus nail for this short humerus is only 2 cm. Therefore, a Precice^R tibia nail was used, allowing for 5 cm telescoping, which, however, had to be exchanged to new devices twice to reach 13 cm. Thus 3 new nails had been used for this patient. In a recent report of lengthening a humerus with the Precice Nail [4] to avoid the costs of a new nail instead of exchange of the nail, the locking screws were removed and the nail was backwound 1.5 cm in order to continue lengthening with the same nail and then continue lengthening after reinsertion of the locking screws; however backwinding extended anesthesia by 3 hours. It is difficult to outweigh the cost of exchanging the nails against the risks of prolonged anesthesia time and handling the devices outside the patient. Further development of the lengthening nails is expected to make such procedures unnecessary.

Insertion, locking of the nail followed standard principles from a short incision of the deltoid muscle in line with the

fibres and splitting the supraspinatus tendon following over reaming and corticotomy. The function of the lengthening mechanism is checked by an intraoperative lengthening of 1 mm. Lengthening by 1 mm daily in two fractions started after a waiting time of 1 week. When the maximum telescoping of 50 mm was reached, the nails were exchanged to new ones of appropriate length under temporary stabilization by an external fixator to avoid disturbing the formed callus.

The X-ray at the time of final lengthening shows excellent callus/bone formation (Fig. 6). The Precice^R nail was removed 15 months after completion of lengthening (March 2019) with excellent remodeling (April 2019, (Fig. 7). Removal of the nail was indicated to reduce imaging artifacts in follow-up studies and to allow for remodeling in case interventions may be needed later, e.g. arthroplasty. MRI (July 2019, (Fig. 8) 4 months after the removal of the nail shows the physis closed and more varus position of the humeral head; however, the size has not changed compared to the pretreatment documentation. Range of motion had decreased from preoperative December 2016 to last check-up April 2019 for thoraco-humeral forward flexion from 110° to 80°, abduction from 100° to 70°, while internal rotation remained unchanged 100°. On physical examination, the left arm is 1 cm shorter at age 16 years. The patient states that he is absolutely satisfied with the result and denies to be limited by the decreased range of motion.

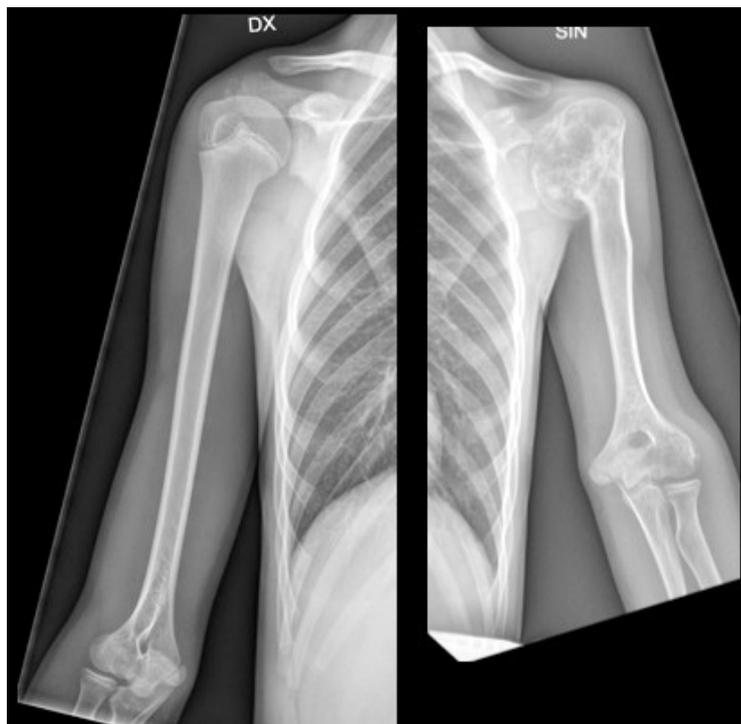

Fig. (1). X-Rays of both arms at age 13.5 years (Dec. 2016). Length of the healthy right humerus 31.7 cm, of the left 21.2 cm. The humeral head on the left is distorted, enlarged with cranialization of the tuberculi.

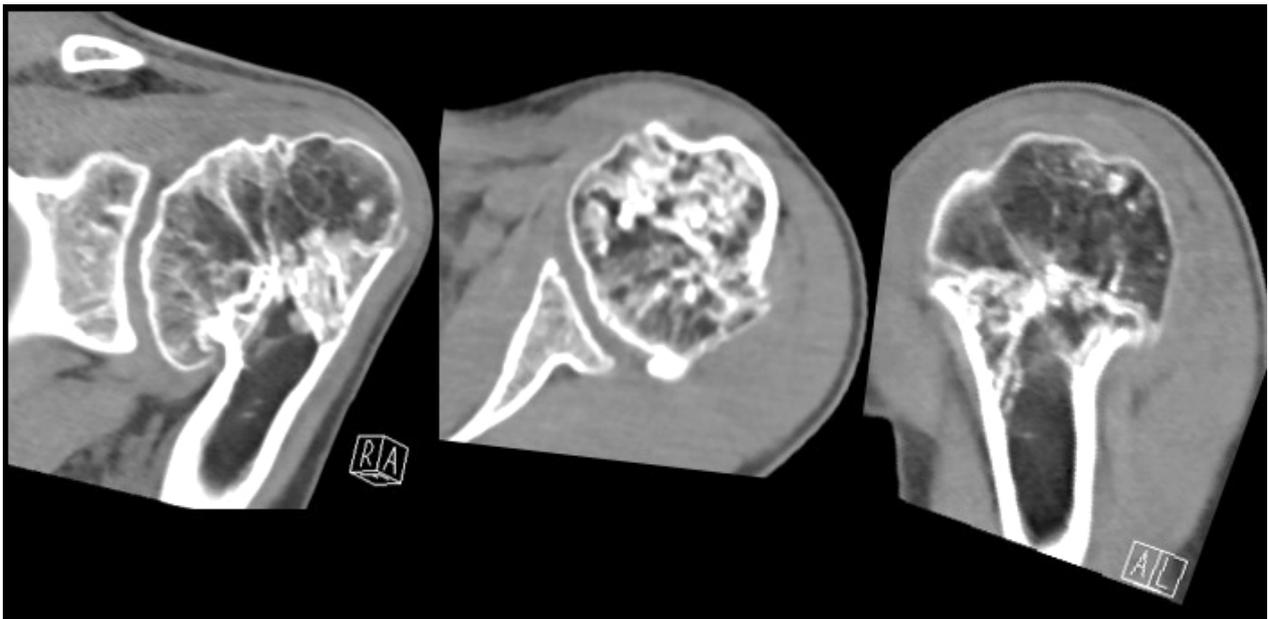

Fig. (2). CT scans with coronal and sagittal reconstructions show irregular bone trabeculi within the humeral head.

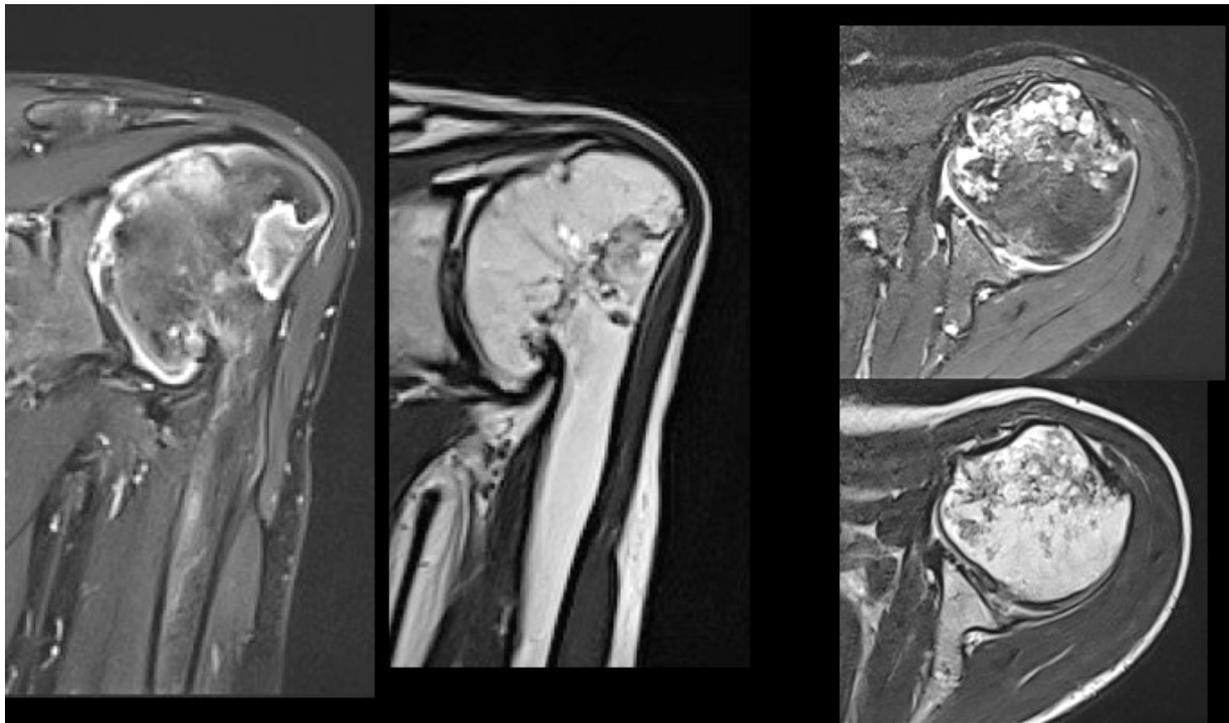

Fig. (3). Coronal (left) and transverse (right) MRI scans T1 weighted (left and top) and T2 (right and bottom) at age 13.5 years. Hyperintense regions and irregular articular surface of the humeral head and corresponding irregularities of the deformed glenoid.

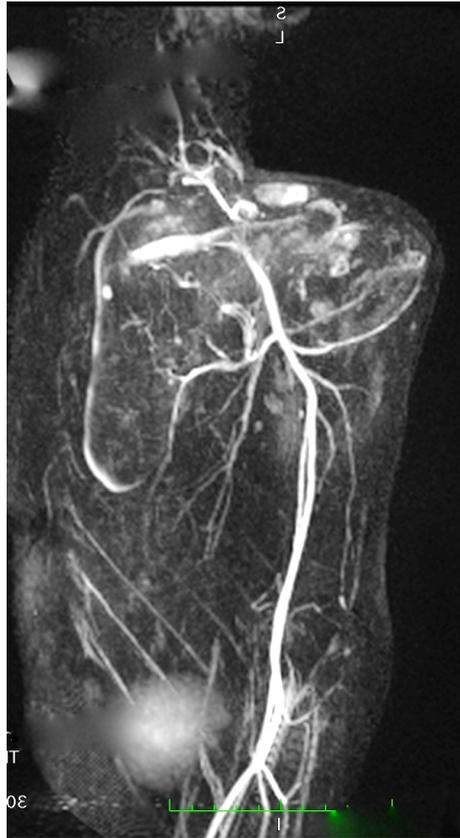

Fig. (4). The MR-angiogram shows regular vascular anatomy and no indications of vascular pooling indication a vascular malformation.

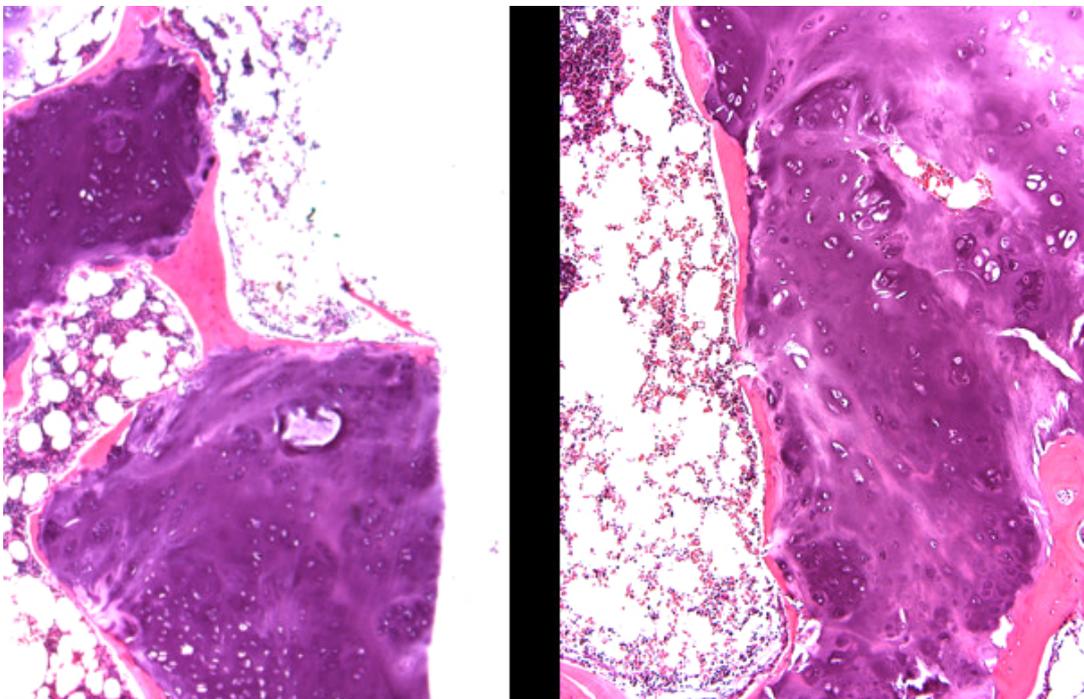

Fig. (5). Tru-cut percutaneous biopsies of the humeral head (March 2017) before lengthening exhibit predominant hyaline cartilage lined by lamellar osteoid. HE x50 left, x100 right.

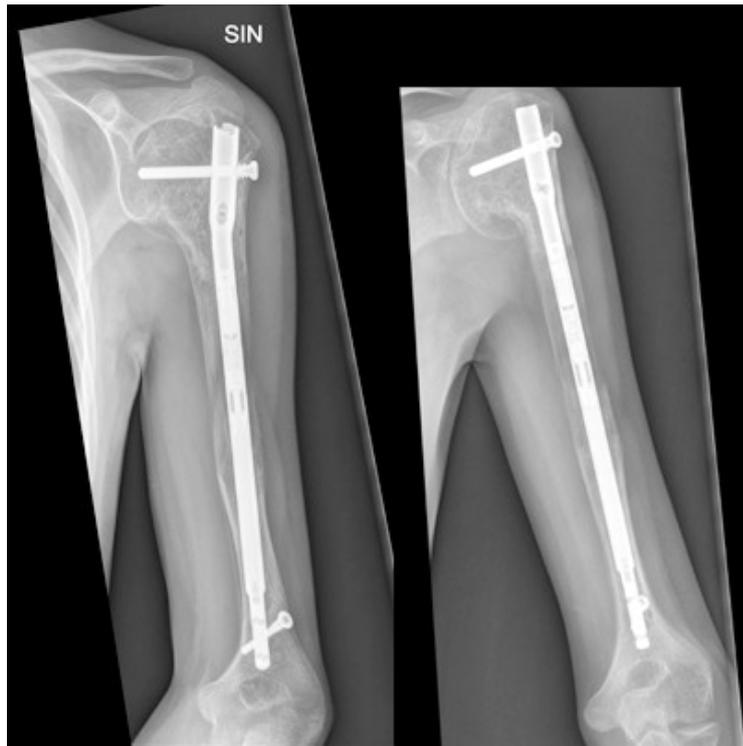

Fig. (6). Lateral and ap X-Ray views (Dez. 2017) at the time 13 cm lengthening was achieved with adequate bone formation of the callus 130 days following corticotomy and insertion of the first Precice[®] tibia nail. The third nail after two exchanges is still *in situ*.

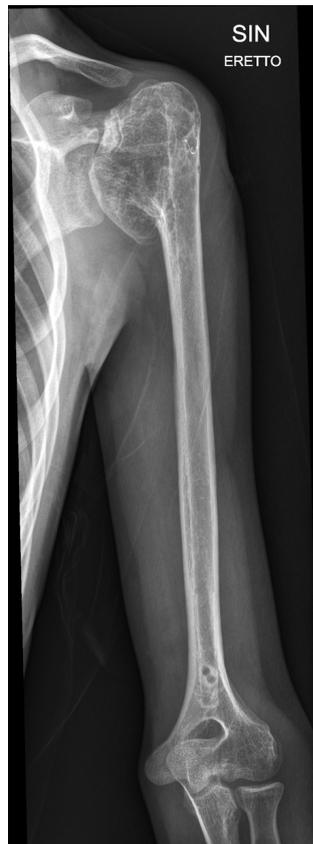

Fig. (7). X-Ray (April 2019) after removal of the nail exhibiting complete remodeling of the diaphysial cortex and medullary canal.

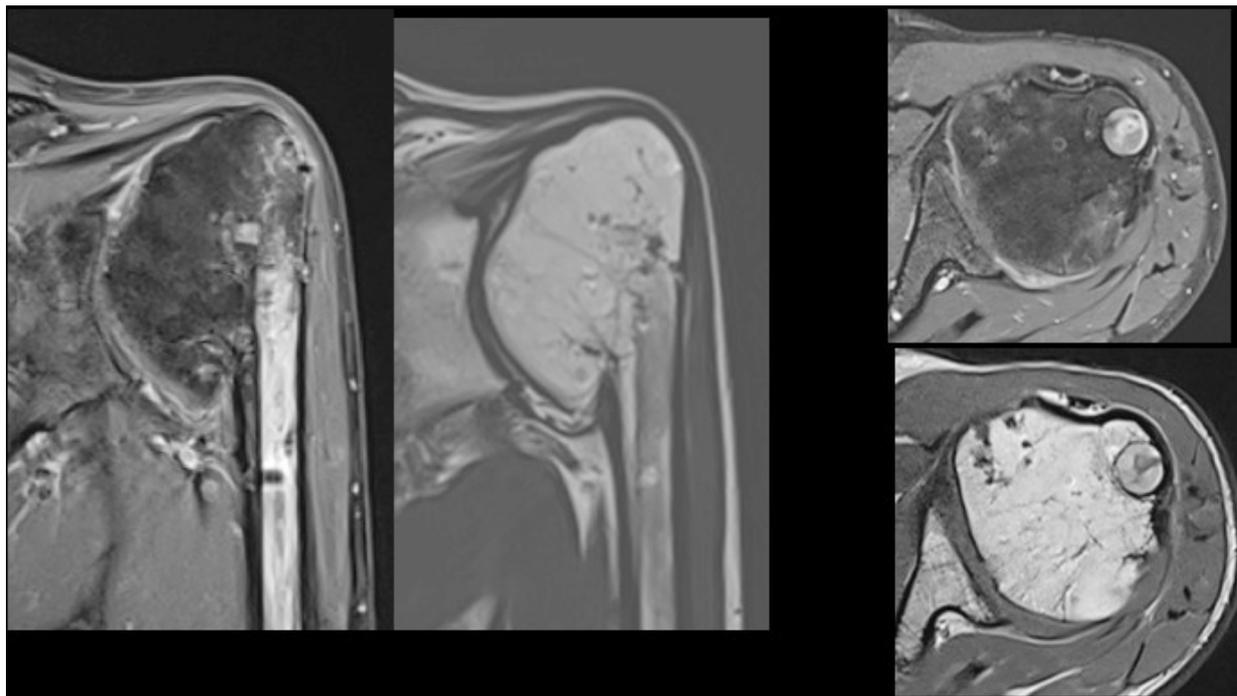

Fig. (8). MRI scans taken 4 months after removal of the nail (July 2019) in the order as in Fig. 3. Position of the humeral head has changed to more varus probably due to earlier fusion of the physis distally and/or stimulation of growth by the intervention. The size of the humeral head measured in the original images has not changed.

DISCUSSION AND CONCLUSION

The universally accepted hypothesis for the development of enchondromas from cartilage rests displaced from the growth plates has recently been challenged by Douis *et al.* [5] as cartilage islands extending into the metaphysis could not be demonstrated in skeletally immature patients. The pathogenesis of epiphyseal enchondromas by such mechanism appears even less convincing. The complete involvement of the proximal humeral epiphysis in the presented patient suggests a kind of primary disturbance of the physis and malfunction of the proliferative zone.

Though this patient shows the severe distortion of the anatomy, surprisingly as yet joint function was maintained. Almost all reported cases of epiphyseal enchondromas finally needed surgical treatment to maintain or improve joint function by arthroplasty.

The observations in this patient are interesting with regard to the well-preserved shoulder function in spite of the large enchondroma practically replacing the humeral head and the uneventful lengthening with the externally driven fully inserted Precice^R lengthening the nail system.

ETHICS APPROVAL AND CONSENT TO PARTICIPATE

The study was approved by the ethics committees of the Armed Forces Institute of Pathology and Walter Reed Army Medical Center, USA.

HUMAN AND ANIMAL RIGHTS

Not applicable.

STANDARD OF REPORTING

CARE Guideline have been followed for conclusionship this study.

CONSENT FOR PUBLICATION

Informed consent is obtained from Patient.

FUNDING

None.

CONFLICT OF INTEREST

The authors declare no conflict of interest, financial or otherwise.

ACKNOWLEDGEMENTS

Declared none.

REFERENCES

- [1] Potter BK, Freedman BA, Lehman RA Jr, Shawen SB, Kuklo TR, Murphey MD. Solitary epiphyseal enchondromas. *J Bone Joint Surg Am* 2005; 87(7): 1551-60. [PMID: 15995123]
- [2] Ojeda-Thies C, Bonsfills N, Albiñana J. Solitary epiphyseal enchondroma of the proximal femur in a 23-month-old girl. *J Pediatr Orthop* 2008; 28(5): 565-8. [<http://dx.doi.org/10.1097/BPO.0b013e31817e2425>] [PMID: 18580374]

- [3] Crim JR, Mirra JM. Enchondroma protuberans. Report of a case and its distinction from chondrosarcoma and osteochondroma adjacent to an enchondroma. *Skeletal Radiol* 1990; 19(6): 431-4. [PMID: 2218592]
- [4] Zak L, Tiefenboeck TM, Wozasek GE. Innovative Technique in Extended Intramedullary Humeral Lengthening: A Case Report. *JBJS Case Connect* 2019; 9(3)e0174 [http://dx.doi.org/10.2106/JBJS.CC.18.00174] [PMID: 31425164]
- [5] Douis H, Davies AM, James SL, Kindblom LG, Grimer RJ, Johnson KJ. Can MR imaging challenge the commonly accepted theory of the pathogenesis of solitary enchondroma of long bone? *Skeletal Radiol* 2012; 41(12): 1537-42. [http://dx.doi.org/10.1007/s00256-012-1387-4] [PMID: 22422023]

© 2020 Exner *et al.*

This is an open access article distributed under the terms of the Creative Commons Attribution 4.0 International Public License (CC-BY 4.0), a copy of which is available at: <https://creativecommons.org/licenses/by/4.0/legalcode>. This license permits unrestricted use, distribution, and reproduction in any medium, provided the original author and source are credited.