# Reverse Total Shoulder Replacement with Minimal ACJ Excision Arthroplasty for Management of Massive ACJ Cyst - A Case Report

Shahril R. Shaarani\* and Hannan Mullett

Beaumont Hospital, Beaumont Road, Dublin, Republic of Ireland

Abstract: Massive acromioclavicular joint (ACJ) cysts are an extremely rare cause of shoulder impairment and with limited consensus in its management. We present the first published case report of a patient with a massive ACJ cyst treated with a reverse total shoulder replacement with minimal ACJ excision arthroplasty.

**Keywords:** Acromioclavicular joint cyst, massive ACJ cyst, reverse shoulder replacement.

#### INTRODUCTION

Acromioclavicular joint (ACJ) cysts are extremely rare presentations of abnormal shoulder pathology. Depending on the aetiology of the cyst formation, this can impair patients' cosmetic appearance as well as activity of daily living. There is no general consensus regarding management of this condition, as surgical excision has shown to have a mixed recurrence rates [1, 2]. We present the first published case report of a patient with a massive ACJ cyst treated with a reverse total shoulder replacement and minimal ACJ excision arthroplasty.

### CASE REPORT

KM is an 83-year old right hand-dominant female who presented to the outpatient department with a six-year history of a right shoulder pain and swelling. She complained of a prominent lump over her right shoulder that was increasing in size, and pain restricting her range of movement (ROM). She had no previous treatment prior to her surgery. Her past medical history includes hypothyroidism and hypertension.

Clinical examination demonstrated a 10 x 6 x 2 cm multiloculated shoulder lump overlying the ACJ, with a globally reduced ROM consistent with rotator cuff arthropathy. Radiographs showed severe degeneration of the glenohumeral (GH) joint and proximal humeral head migration (Fig. 1). There was a lobulated soft tissue mass projected superior to the acromioclavicular joint, with moderate degenerative changes in the ACJ. Magnetic resonance imaging demonstrated a longstanding chronic fullthickness rotator cuff tear with complete atrophy of the supraspinatus and infraspinatus muscles, and of the subscapularis muscle (Fig. 2). The cyst communicates directly with the markedly degenerated GH joint on the T2weighted MRI images.

The patient proceeded to a reverse total shoulder replacement (RTSA) following informed consent. A beach chair position was used and an antero-superior approach of

the shoulder was utilised (Fig. 3a). There was a "bald head" of the humerus as there was complete tear of the rotator cuff with loss of contour of the humeral head. The ACJ cyst was documented with expression of a yellowish cheesy-like material, following the skin incision and accidental tear of the lateral aspect of the lobulated cyst. This was preceded with an ACJ excision arthroplasty (Fig. 3b). The humeral head was excised and both the glenoid and humerus were adequately prepared. A DePuy Delta CTATM Reverse Shoulder System (Warsaw, Indiana, USA) was inserted with Palacos® (Zimmer, Warsaw, Indiana, USA) bone cement for humeral fixation. Intraoperative shoulder ROM was stable in all directions. The ACJ cyst was decompressed by the end of the procedure, with no further intervention intra-operatively besides copious wound irrigation. The rotator cuff was tagged using 2-0 Ethibond (Ethicon, Somerville, New Jersey, USA) to the best-approximated position due to its chronicity. Wound closure was with 2-0 Vicryl (Ethicon, Somerville, New Jersey, USA) subcutaneously and 3-0 Serafast (Serag-Wiessner, Naila, Germany) subcuticularly.

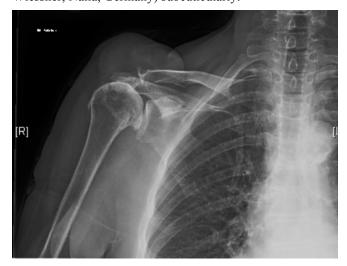

Fig. (1). There are severe degenerative changes involving the glenohumeral joint with direct bone on bone articulation between the humeral head and the undersurface of the acromion consistent with a chronic complete rotator cuff tear. There is a lobulated soft tissue mass projected superior to the acromioclavicular joint.

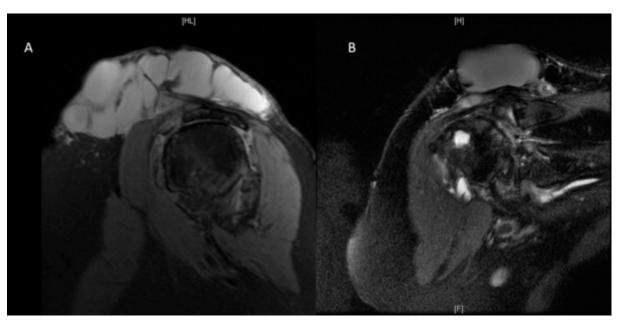

Fig. (2). (a) Sagittal PD (b) Coronal T2 MRI of the right shoulder showing marked degeneration of the glenohumeral joint with a longstanding chronic full-thickness rotator cuff tear with complete atrophy of the supraspinatus and infraspinatus muscles and a lesser extent the subscapularis muscle. There is direct bone on bone articulation between the superior and humeral head and the undersurface of the acromion. Prominent degenerative changes are also noted within the acromioclavicular joint. There is a large multiloculated cystic lesion (9 x 5 cm) relating to the soft tissues overlying the deltoid muscle which has relatively simple features and is consistent with a large ganglion cyst likely relating to the adjacent markedly degenerated glenohumeral joint and cuff pathology.

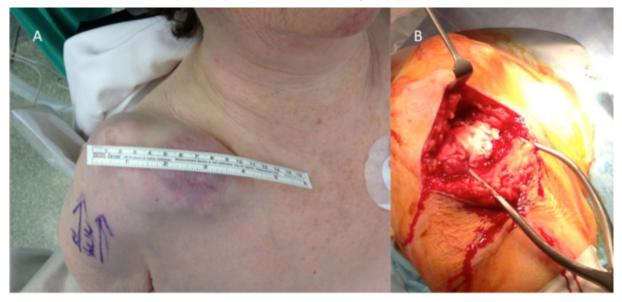

Fig. (3). (a) Preoperative picture showing the 10 x 6 x 2 cm multiloculated shoulder lump overlying the ACJ (b) Intraoperative pictures of the right shoulder showing expression of a yellowish cheesy-like material, following an ACJ excision arthroplasty.

At 6-month follow-up, the incision was well healed with remission of the cyst. The patient had no pain symptoms and had excellent ROM (forward flexion 180°, abduction 120°, internal rotation to level of 4th lumbar vertebrae) and postoperative radiograph showing the prosthesis in satisfactory position (Fig. 4).

## DISCUSSION

There is limited evidence in the management of giant ACJ cyst as this condition is rare. However, the general consensus is to resolve the underlying shoulder pathology [3]. This is the first case report that combined RTSA with an excision ACJ arthroplasty for this condition.

Hiller *et al.* classified the cyst depending on its aetiology: (i) type 1 ACJ cyst which can form superficially, with an intact rotator cuff and no communication with the GH joint (ii) type 2 ACJ cyst which follows a massive rotator cuff tear, followed by increased intra-articular synovial fluid production, proximal migration of the humeral head, erosion of the ACJ and a Geyser fluid migration from the GH joint into the ACJ superiorly [4]. The majority of cases published in current literature are mainly type 2 cysts, with 8 times

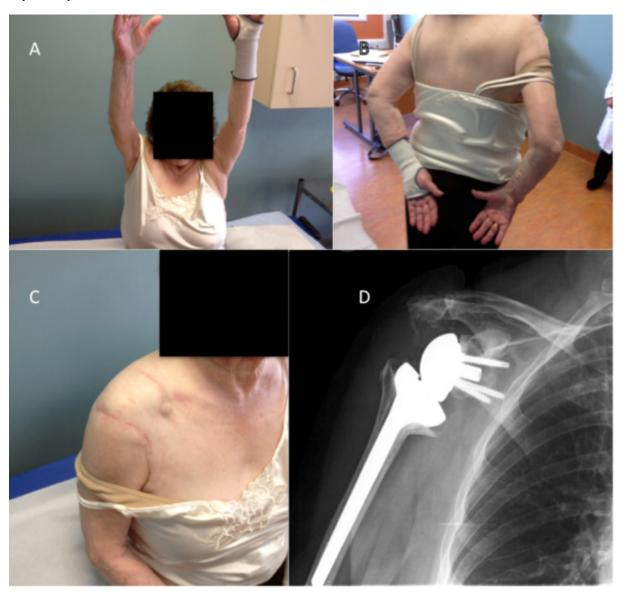

Fig. (4). 6-month postoperative pictures and radiograph showing (a, b) patients improved ROM (c) remission of the cyst and (d) the right reverse shoulder total shoulder replacement in satisfactory position.

increased incidences [4]. However there could be a publication bias due to the rarity of this condition. The patient presented in this case report has a type 2 ACJ cyst, with significant pain and reduced ROM which proceeded to her planned surgery.

The "Geyser sign" was first described by Craig et al. in 1984 following a shoulder arthrogram in a patient with ACJ cyst with a rotator cuff tear [5]. This sign was due to the leakage of contrast from the GH joint into the subdeltoid bursa due to the presence of a tear in the inferior articular capsule in the ACJ. Other modality of investigation such as ultrasound is more accessible but operator dependent [6]. The advent of MRI has modernised this sign radiologically, as T2 or proton-density weighted sequence would demonstrate bright signal changes from the synovial fluid extravasation without the need of a contrast. Ultrasound has a better ability in distinguishing partial tear of the rotator cuff when compared to MRI [7]; but MRI would be essential when the rotator cuff is not easily visualised or to exclude any malignancy [8].

The management options of ACJ cyst in the literature include conservative measures, aspiration, excision of the cyst with concurrent repair of the rotator cuff tear, ACJ excision arthroplasty, and shoulder hemiarthroplasty (humeral head replacement). There are only 2 reported cases of spontaneous remission of the cyst [9,10]. Aspiration and simple cyst excision is frequently unsuccessful due to failure to correct the underlying rotator cuff pathology [11-13]. There has been only one report of successful arthroscopic treatment with an irreparable rotator cuff [14]. The cyst was decompressed arthroscopically followed by ACJ excision arthroplasty to remove the pinch valve effect [14]. The evidence would show a benefit in removing this pinch valve effect by excising the distal clavicle [2, 12, 15]. Shoulder hemiarthroplasty is also an acceptable surgical option for cuff tear arthropathy due to patients' symptoms [12]. Interestingly in this hemiarthroplasty case series, no

operative procedure was directed on the ACJ and the cyst demonstrated a complete resolution at mean follow-up of 27 months [12]. Furthermore, Skedros et al. managed their patient primarily with resection of the ACJ cyst only without addressing the end-stage rotator cuff arthropathy [16]. This resulted in their patient to have unresolved shoulder pain and restricted ROM postoperatively to approximately 90 degrees forward flexion. Hence in our case report the patient proceeded to a RTSA in combination with a minimal ACJ excision arthroplasty.

The reverse geometry total shoulder replacement is biomechanically more stable as it provides an efficient fulcrum and decreases the shearing forces at the glenoidbone interface when compared to other total shoulder arthroplasty techniques [17]. The functional shoulder score, pain symptoms and active elevation were significantly better in RTSA compared to hemiarthroplasty when treating for rotator cuff arthropathy [18]. Patient selection is crucial as RTSA is reserved for the more elderly patients above 70 years of age with low-demand activities, pseudopareisis of the shoulder with incapability to abduct above 90° and functional impairment not alleviated by nonoperative measures [3]. The antero-superior approach to the humeral head during RTSA serves two functions: (i) it increases the exposure preceding resection of the humeral head (ii) it further proceeded to the ACJ excision arthroplasty which removes the pinch-valve effect of the giant ACJ cvst as stated by Mullet et al. [14]. Hence RTSA resolves the glenohumeral arthritis with the irreparable rotator cuff as well as permanently decompressing the giant ACJ cyst through a single skin incision.

#### CONCLUSION

To our knowledge we describe the first case of RTSA with minimal ACJ excision arthroplasty in the setting of a massive ACJ cyst with improvement of patient's symptoms and ROM. The reverse geometry design has been reintroduced as a treatment of rotator cuff athropathy. In this case, RTSA was combined with minimal ACJ excision arthroplasty to increase shoulder ROM and to decompress the giant ACJ cyst through a single antero-superior skin incision. The data for long-term functional outcomes for RTSA are still emerging, however this is a viable option for this rare condition.

## CONFLICT OF INTEREST

The authors confirm that this article content has no conflict of interest.

#### ACKNOWLEDGEMENTS

Declared none.

#### REFERENCES

- Cooper HJ, Milillo R, Klein DA, DiFelice GS. The MRI geyser sign: acromioclavicular joint cysts in the setting of a chronic rotator cuff tear. Am J Orthop (Belle Mead NJ) 2011; 40(6): E118-21.
- Postacchini F, Perugia D, Gumina S. Acromioclavicular joint cyst [2] associated with rotator cuff tear. A report of three cases. Clin Orthop Relat Res 1993; (294): 111-3.
- Feeley BT, Gallo RA, Craig EV. Cuff tear arthropathy: current [3] trends in diagnosis and surgical management. J Shoulder Elbow Surg 2009; 18(3): 484-94.
- [4] Miller JD, Zeller JL. Acromioclavicular Hiller AD, joint cyst formation. Clin Anat 2010; 23(2): 145-52.
- Craig EV. The geyser sign and torn rotator cuff: clinical [5] significance and pathomechanics. Clin Orthop Relat Res 1984; 191: 213-5.
- [6] McCreesh KM, Riley SJ, Crotty JM. Acromio-clavicular joint cyst associated with a complete rotator cuff tear - A case report. Man Ther. 2014; 19(5): 490-3
- [7] Dinnes J, Loveman E, McIntyre L, Waugh N. The effectiveness of diagnostic tests for the assessment of shoulder pain due to soft tissue disorders: a systematic review. Health Technol Assess 2003; 7(29): iii, 1-166.
- Tshering Vogel DW, Steinbach LS, Hertel R, Bernhard J, Stauffer [8] E, Anderson SE. Acromioclavicular joint cyst: nine cases of a pseudotumor of the shoulder. Skeletal Radiol 2005; 34(5): 260-5.
- [9] de Hartog B, Schimmel JW, Rijk PC. Spontaneous disappearance of an acromioclavicular joint cyst: a case report. Am J Orthop (Belle Mead NJ) 2011; 40(7): 367-8.
- [10] Singh RA, Hay BA, Hay SM. Management of a massive acromioclavicular joint cyst: the geyser sign revisited. Shoulder Elbow 2013; 5: 62-4.
- Cvitanic O, Schimandle J, Cruse A, Minter J. The acromioclavi-[11] cular joint cyst: glenohumeral joint communication revealed by MR arthrography. J Compt Assist Tomogr 1999; (23): 141-3.
- Groh GI, Badwey TM, Rockwood CA. Treatment of cysts of the [12] acromioclavicular joint with shoulder hemiarthroplasty. J Bone Joint Surg Am 1993; (75): 1790-4.
- Nowak DD, Covey AS, Grant RT, Bigliani LU. Massive [13] acromioclavicular cyst. J Shoulder Elbow Surg 2009; 18: e12-4.
- [14] Mullett H, Benson R, Levy O. Arthroscopic treatment of a massive acromioclavicular joint cyst. Arthroscopy 2007; 23(4): 446.e1-.4.
- [15] Murena L, D'angelo F, Falvo DA, Vulcano E. Surgical treatment of an aseptic fistulized acromioclavicular joint cyst: a case report and review of the literature. Cases J 2009; 2: 8388.
- Skedros JG, Knight AN. Massive acromioclavicular ganglionic [16] cyst treated with excision and allograft patch of acromioclavicular region. J Shoulder Elbow Surg 2012; 21(3): e1-5.
- [17] Gerber C, Pennington SD, Nyffeler RW. Reverse total shoulder arthroplasty. J Am Acad Orthop Surg 2009; 17(5): 284-95.
- [18] Leung B, Horodyski M, Struk AM, Wright TW. Functional outcome of hemiarthroplasty compared with reverse total shoulder arthroplasty in the treatment of rotator cuff tear arthropathy. J Shoulder Elbow Surg 2012; 21(3): 319-23. doi: 10.1016/j.jse.2011.

Received: December 1, 2013 Revised: August 20, 2014 Accepted: August 25, 2014

<sup>©</sup> Shaarani and Mullett; Licensee Bentham Open.