Are Preformed Articulating Spacers Superior To Surgeon-Made Articulating Spacers in the Treatment Of PJI in THA? A Literature Review

Mustafa Citak*,1, Bassam A. Masri2, Bryan Springer3, Jean-Noel Argenson4 and Daniel O. Kendoff1

Abstract: *Background and Purpose*: Antibiotic-loaded cement spacers are typically manufactured by surgeons in the operating room. However, if the infecting organism is known preoperatively, the cement spacer can be fabricated (Spacer- $G^{\mathbb{R}}$ or the InterSpace Hip) in advance. It is unclear if preformed hip spacers are superior to surgeon-made hip spacers in the treatment of periprosthetic joint infection following primary THA.

Methods: A literature review of the peer-reviewed literature indexed by MEDLINE and Embase was performed to identify studies reporting the outcomes of preformed and surgeon-made hip spacers in the treatment of infection following primary total hip arthroplasty (THA). A total of 43 articles met the inclusion criteria and were included in the analysis to compare the reinfection rate, Harris Hip Score (HHS) and spacer complication rates between surgeon-made and preformed hip spacers.

Results and Interpretation: The analyzed studies included a total number of 1631 infected THA cases (n=1027 surgeon-made; n=604 preformed spacers). We found similar reinfection rates (6.0% surgeon-made, and 5.5% preformed spacers) and similar mean HHS at latest follow-up after reimplantation (HHS=84.3 surgeon-made, and HHS=81.8 preformed spacers) between both groups. However, patients treated with a surgeon-made articulating spacer had a higher spacer fracture rate compared to preformed articulating spacer. The use of preformed articulating spacers in the treatment of infected THA is not superior to surgeon-made articulating spacers regarding infection control and functional outcomes. However, the use of surgeon-made antibiotic spacers increased the risk of spacer fracture.

Keywords: Articulating spacer, preformed spacer, periprosthetic infection, surgeon-made spacer.

INTRODUCTION

Periprosthetic joint infection (PJI) after total hip arthroplasty (THA) is a devastating complication with infection rates varying from 0.5%-1.4% [1]. The standard of care for treatment of PJI has been two-stage revision arthroplasty with implantation of an antibiotic-impregnated cement spacer to eradicate the infection prior reimplantation. The cement spacer in the interim period can be classified as either a static/ non-articulating spacers (e.g. traditionally simple cement blocks) or a mobile/articulating spacer. The main goal of the spacer is to provide a local delivery of a high dose of antibiotics directly to the infection site. In addition, an articulating spacer has the advantage over a static spacer of allowing more comfortable motion between spaces, maintaining limb length, preventing contracture and increasing patient comfort during the interval prior to reimplantation.

In 2005, D'Angelo and colleagues performed a study comparing preformed and custom-made spacers with regards to functional outcomes and infection control in 20 patients [2]. The authors concluded, that preformed spacers were superior to custom-made spacer regarding functional outcome and complication rate, while the eradication rate was similar between both groups [2]. Since then, several authors have reported on the outcomes of preformed hip

E-mail: mcitak@gmx.de

¹Department of Orthopaedic Surgery, Helios-Endo Klinik Hamburg, Hamburg, Germany

²Department of Orthopaedics, University of British Columbia, Vancouver, BC, Canada

³Department of Orthopaedic Surgery, OrthoCarolina Hip and Knee Center, Charlotte, NC, USA

⁴Department of Orthopaedic Surgery, The Institute for Locomotion, Aix-Marseille University, Hôpital Sainte Marguerite, Marseille, France

In the recent years, the use of articulating cement spacers has become increasingly popular in both the hip and the knee following resection. Traditionally, antibiotic-loaded cement spacers have been performed by surgeons intraoperatively using a variety of technique ranging from hand-made techniques using a bulb syringe to fashion a femoral head, to molded systems with or wihtout a metal endo-skeleton to prevent fracture, to a sophisticated multi-size and multilength spacer system with a large endo-skeleton and a constrained metal on polyethylene articulation to prevent both dislocation and fracture (PROSTALAC, DePuy, Warsaw, IN). However, in cases in which the infecting organisms are known preoperatively, prefabricated cement spacers (Spacer.G® or InterSpace® Hip) may be utilized.

^{*}Address correspondence to this author at the Department of Orthopaedic Surgery, Helios ENDO-Klinik Hamburg, Holstenstrasse 2, 22767 Hamburg, Germany; Tel: +49 176 61987317; Fax: +49 40 3197;

spacers (Spacer-G and InterSpace® Hip) in the interim period of two-stage revision arthroplasty [3-12]. Many of these studies are small case series and it remains unclear if preformed hip spacers are superior to surgeon-made hip spacers in the treatment of periprosthetic joint infection following primary THA. Therefore, we performed this literature review to analyze the outcomes between surgeon-made and preformed articulating hip spacers in the treatment of infected total hip arthroplasty. The goal of the study is to find possible differences in the treatment of periprosthetic hip infection using preformed and surgeon-made spacers.

MATERIALS AND METHODS

We systematically reviewed the literature for potentially relevant articles addressing two-stage revision of an infected total hip arthroplasty using the MEDLINE computerized literature databases. Following keyword terms "total hip arthroplasty or total hip replacement" and "spacer or spacers" were used for initial search. The literature search was performed on May 1st 2013 considering all published articles prior to May 1st 2013. The initial search yielded 151 articles. Studies were inleuded if they (1) described patients treated with surgeon-made and prefabricated/preformed articulating spacers following primary total hip arthroplasty; (2) reported reinfection rates; (3) reported Harris Hip Score after reimplantation and/or complication rates; and (4) follow-up examination of minimum 12 months. Review articles, case reports, letter to the editors or technical notes were excluded from the study. Studies using non-human subjects or *in vitro* studies including biomechanical studies and studies without the use of antibiotic spacers for twostage revision for infected total hip arthroplasty were also excluded. A total of 43 articles met the inclusion and exclusion criteria and were included for the analyzes (Fig. 1). We excluded 35 case reports, 9 case series (n<7), 7 technical notes, 12 review articles, 10 experimental studies and one brief communication. Furthermore, 15 studies reported on different functional outcomes (Merle d'Aubigné and Postel hip score, JOA hip score and WOMAC score) than HHS were also excluded. The remaining 17 articles were excluded due to follow-up examination of less than 12 months, reported outcomes in patients with fungal or multi-resistant periprothetic joint infection and patients treated without the use of antibiotic spacers for two-stage revision for infected total hip arthroplasty as well as reinfection cases after two-stage revision for infected THA.

The authors assessed the integrity of the study design and the research methods for each study. The level of evidence (level I-IV) was noted in every study according to the criteria set forth by the Oxford 2011 guidelines for level of evidence [13]. According to these guidelines, there were 3 level II, 4 level III and 36 Level IV studies (Tables **1a** and **1b**) [2-12, 14-46].

Data Analysis

All data regarding the methods and results of each of the articles included in the study were entered into a database and were analyzed. As available literature was heterogeneous and did not provide complete and quantitative information, a qualitative and descriptive summary of the results was compiled with regard to infection outcome, complication rate and functional outcome using the Harris Hip Score between preformed and surgeon-made hip spacers. Premade spacers are antibiotic-loaded preformed hip spacers. The inner part of the spacer usually contains a stainless steel rod, which is covered by antibiotic loaded cement. The cement is preloaded by the manufacturer most often with 1.9 g gentamicin sulfate [3-12]. Surgeon-made spacers are intraoperatively preformed spacers ranging from hand-made techniques using a bulb syringe to fashion a femoral head, to molded systems with or wihtout a metal endo-skeleton, while in the majority of cases, metal endoskeleton was not used.

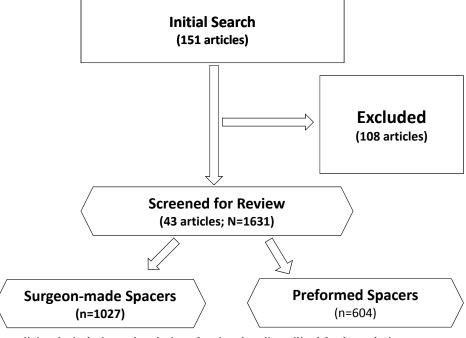

Fig. (1). Flow diagram outlining the inclusion and exclusion of retrieved studies utilized for the analysis.

Table 1a. Included studies with surgeon-made articulating hip spacers in the treatment of PJI.

Author	Year of Publication	Number of Cases	Follow-Up	Number of Reinfections	Eradication Rate (%)
Borowski	2012	29	not reported	3	89,7
Ben-Lulu	2012	11	15	1	90,9
Fleck	2011	14	46,3	1	92,9
Zou	2011	15	25	0	100,0
Fei	2011	51	61,4	0	100,0
Peng	2011	34	not reported	0	100,0
Liu	2010	107	34,3	6	94,4
Peng	2010	15	31,2	0	100,0
Dairaku K	2009	10	18	1	90,0
Biring	2009	99	144	11	88,9
Jung	2009	88	54	10	88,6
Kent	2010	15	38	0	100,0
Whittaker JP	2009	41	49	3	92,7
Fink	2009	36	35	0	100,0
Toulson	2009	84	64,8	4	95,2
McKenna	2009	31	35	0	100,0
lncavo	2009	12	24	2	83,3
Diwanji	2008	9	42	2	77,8
Masri	2007	29	47	3	89,7
D'Angelo	2005	8	40	1	87,5
Hoffmann	2005	27	76	1	96,3
Morshed	2005	13	42,6	3	76,9
Durbhakula	2004	20	38	0	100,0
Hsieh	2004	58	not reported	2	96,6
Hsieh	2004	42	55,2	2	95,2
Jahoda	2004	11	not reported	0	100,0
Yamamoto	2003	17	38	0	100,0
Takahira	2003	9	35,7	1	88,9
Koo	2001	22	41	1	95,5
Lsiklar	1999	10	23,4	0	100,0
Leunig	1998	12	27	1	91,7
Younger	1997	48	43	3	93,8

RESULTS

The analyzed studies included a total number of 1631 infected THA cases, 1027 treated with a surgeon-made spacers and 604 treated with preformed spacers (Fig. 1, Table 1). The mean follow-up for the surgeon-made and preformed groups was at 43.7 months (range, 15 to 144 months) and 48.9 months (range, 32 to 67 months), respectively (p=0.49). Likewise, the mean patient age was similar at 63.9 years (range, 52.6 to 73.9 years; SD=5.1) and 64.7 years (range, 55.7 to 71.8 years; SD=5.6) (p=0.58), respectively (Table 1). The mean time at follow-up examination (p=0.49) and the mean spacer duration between

stages were also not significantly different (p=0.15) (Table 1).

Regarding functional outcome, we analyzed the preoperative Harris Hip Score and Harris Hip Scores at latest follow-up in the two groups. Similar improvement in Harris Hip Scores was observed in the two groups (Fig. 2 and Table 2). Preoperatively, there was no difference in the Harris Hip Score between the surgeon-made group and the premade group at 36.4 (range, 11.5 to 53) and 33.4 (range, 15 to 43.4), respectively (p=0.53). At lastest follow-up, the mean HHS was 84.3 (range, 68 to 97.8) for the surgeon-made spacers and 81.8 (range, 71.2 to 92.3) (p=0.5) for the preformed

Author Year of Publication Number of Cases Follow-Up (Months) Number of Reinfections **Eradication Rate (%)** 183 Romano 2012 60 10 94.5 Degen 2012 33 43 5 84,8 2012 44 67 1 97.7 Neumann Romano 2011 20 56,6 1 95,0 1 D'Angelo 2011 28 53 96,4 Pattyn 2011 36 2 96,7 97,5 Romano 2010 40 52,1 1 Pignatti 2010 41 63,6 0 100,0 Gil Gonzalez 2010 35 32 5 85.7 Romano 2010 102 48 4 96.1 D'Angelo 2005 12 40 1 91,7 2001 2 Magnan 35 80.0

Table 1b. Included studies with preformed articulating hip spacers.

spacers. (Fig. 2 and Table 2). We are unable to comment on the HHS between stages because the majority of the studies did not report on this.

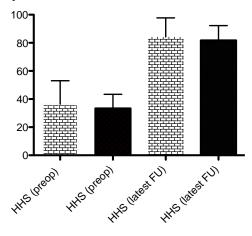

Fig. (2). reveals the mean pre- and postoperative Harris Hip scores for patients treated with either surgeon-made (yellow bars) or preformed hip spacers (black bars).

Looking at infection control, preformed hip spacers were also not superior to surgeon-made hip spacers in the treatment of infected THA (p=0.76). The eradication rate at latest follow-up after reimplantation was 94% using surgeon-made hip spacers and 94.5% using preformed hip spacers (Table 2).

Complications

The overall spacer complication rate was similar between both groups (Tables 3 and 4). However, the spacer fracture rate was significantly higher using surgeon-made hip spacers compared to the use of preformed hip spacers (Tables 3 and 4) (p<0.05).

DISCUSSION

Two-stage revision arthroplasty for the treatment of chronic periprosthetic joint infection of the knee or hip joint infection is currently considered the universal gold standard. The type of spacer utilized during the interim period can be either an articulating or a static/non-articulating spacer. Articulating spacer has become increasingly more popular as it maintains limb length and patient function/comfort between stages following resection and facilitates the ease of reimplantation.

Historically, spacers have been surgeon made at the time of the operation. This allows for the selection of bacteria-specific antibiotics to be added to the spacer. In the recent years; however, the use of preformed or prefabricated articulating hip or knee spacers in the treatment of PJI has been increasing in some hospitals. These preformed spacers are preloaded with a set amount of antibiotics and preformed into the shape of the hip spacer. This has the potential to save time in the operating room and facilitates ease of reimplantation. However, Concerns have always remained regarding the amount of antibiotics in these preformed spacers as well as the cost associated with their use.

D'Angelo *et al.* reported superior outcome of preformed articulating spacers compared to custom-made spacers regarding functional outcome and complication rate, while the eradication rate was similar between both groups [2]. Since then, several authors reported on the outcomes using those preformed hip spacers (Spacer-G and InterSpace® Hip) in the interim period of two-stage revision arthroplasty [3-12]. Most of the studies are limited due to a small number of included cases or due to a relatively short follow-up time. We therefore performed this analysis to compare the results using preformed and surgeon-made articulating hip spacers in the treatment of PJI.

Table 2. Descriptive information of surgeon-made and preformed hip spacer studies. *NC = not calculated. †Significant (p < 0.05).

Variable	Surgeon Made Spacers (Range)	Preformed Spacers (Range)	p Value
No. of cases	1027	604	NC
Mean Age (years)	63.9 (52.6-73.9)	64.7 (55.7-71.8)	0.58
Mean spacer duration (months)	5,6 (3-9.4)	4.4 (2.9-5.6)	0.15

Table 3. Clinical data reported in the analyzed studies. \dagger Significant (p < 0.05).

Variable	Surgeon Made Spacers (Range)	Preformed Spacers (Range)	p Value
Mean follow-up (months)	43.7 (15-144)	48.9 (32-67)	0.49
Reinfection rate	6.0%	5.5%	0.76
Preoperative HSS score	36.4 (11.5-53)	33.4 (15-43.4)	0.53
Postoperative HSS score	84.3 (68-97.8)	81.8 (71.2-92.3)	0.50
Spacer complication rate	12.9%	12.4%	>0.05

Table 4. Detailed information about the complications related to the surgeon-made and preformed cement hip spacers. +Significant (p < 0.05).

Variable	Surgeon Made Spacers	Preformed Spacers	p Value
Spacer dislocation	7.0%	12.4%	0.13
Spacer fracture	5.9%	0%	<0.05

In contrast to the study by D'Angelo and colleagues, our analysis of large series of both prefabricated and surgeon made spacers showed no differences regarding functional outcome. The analyzed HHS (preoperative HHS and HHS at latest follow-up) were comparable in both groups and as also reported by D'Angelo et al., the eradication rate was similar between both types of spacers. It must be noted that, we are unable to comment on the HHS between stages because the majority of the studies did not report on this.

In addition, our analysis showed a significantly higher spacer fracture rate in the surgeon made fracture group compared to the preformed spacer group. It seems that surgeon made spacers tend to fail in a more "agressive" way than preformed ones. This might be based on the "ratherinhomogenous" way of cement mixing and delivery during spacer preparation and application into the situs. In addition, the combination of high dose antibiotics mixing might counteract the mechanical stabilty. The higher fracture rate might be due to the absence of a metal endo-skeleton of sufficient strength.

The exception is the PROSTALAC system, which has not had a single report of implant fracture due to the robust nature of its metal endoskleton and its sophisticated molding system. It should also be noted that while not statistically significant, the preformed spacers had a higher dislocations rate. These preformed spacers may limit the ability of the surgeon to control leg length and offset thus potentially putting patients at risk for instability in the interim stage.

Our study has important limitations. First of all, as with all systematic reviews and/or meta-analyses, the study is limited by the inherent weaknesses of the component studies. Most of the included studies are Level-IV studies characterized by retrospective study designs, limited population sizes, and short- to medium-term follow-up time intervals. Interestingly, none of the included studies were level I or level II studies. Possible reasons of not existing of studies with high level of evidence could be that the technique is often based on surgeons preference and the general availability of pre-formed spacers in each country/region and the definition of clear contraindication for articulating spacers.

It must also be noted that, we did not control for confounding variables such as comorbidities, body mass index and the infecting organism. Although our study showed a significantly higher rate of fracture for the surgeon made spacer, it should be noted that there can be significant variation in the way the spacers are fabricated among surgeons and this study could not account for those technical differences. For example, some surgeons may choose to utilize the metal endoskeleton to reinforce the cement spacer, and this will minimize the fracture risk.

Despite the drawbacks, our study makes important comparisons between preformed and surgeon-made articulating hip spacers regarding infection control, functional outcomes following reimplantation and complication rates.

In conclusion, our results present no differences regarding infection control and functional outcome at latest follow-up using preformed or surgeon-made articulating hip spacers in the treatment of PJI. However, it must be noted that the spacer fracture rate was higher using intraoperative

surgeon-made spacers. Nevertheless, the use of more costly preformed articulating hip spacers should be scrutinized.

Furthermore, our study shows the necessity of larger prospective, randomized controlled trials to further elucidate the superiority for periprosthetic joint infection following total hip arthroplasty.

CONFLICT OF INTEREST

The authors confirm that this article content has no conflict of interest.

ACKNOWLEDGEMENTS

Declared none.

REFERENCES

- [1] Haaker R, Senge A, Kramer J, Rubenthaler F. Osteomyelitis after endoprostheses. Orthopade 2004; 33: 431-8.
- [2] D'Angelo F, Negri L, Zatti G, Grassi FA. Two-stage revision surgery to treat an infected hip implant. A comparison between a custom-made spacer and a pre-formed one. Chir Organi Mov 2005; 90: 271-9
- [3] D'Angelo F, Negri L, Binda T, Zatti G, Cherubino P. The use of a preformed spacer in two-stage revision of infected hip arthroplasties. Musculoskelet Surg 2011; 95: 115-20.
- [4] Degen RM, Davey JR, Davey JR, Howard JL, McCalden RW, Naudie DD. Does a prefabricated gentamicin-impregnated, loadbearing spacer control periprosthetic hip infection? Clin Orthop Relat Res 2012; 470: 2724-9.
- [5] Gil Gonzalez S, Marques Lopez F, Rigol Ramon P, et al. Twostage revision of hip prosthesis infection using a hip spacer with stabilising proximal cementation. Hip Int 2010; 20 (Suppl 7): 128-34.
- [6] Magnan B, Regis D, Biscaglia R, Bartolozzi P. Preformed acrylic bone cement spacer loaded with antibiotics: use of two-stage procedure in 10 patients because of infected hips after total replacement. Acta Orthop Scand 2001; 72: 591-4.
- [7] Neumann DR, Hofstaedter T, List C, Dorn U. Two-stage cementless revision of late total hip arthroplasty infection using a premanufactured spacer. J Arthroplasty 2012; 27: 1397-401.
- [8] Pattyn C, De Geest T, Ackerman P, Audenaert E. Preformed gentamicin spacers in two-stage revision hip arthroplasty: functional results and complications. Int Orthop 2011; 35: 1471-6.
- [9] Pignatti G, Nitta S, Rani N, et al. Two stage hip revision in periprosthetic infection: results of 41 cases. Open Orthop K 2010; 4: 193-200.
- [10] Romano CL, Romano D, Albisetti A, Meani E. Preformed antibiotic-loaded cement spacers for two-stage revision of infected total hip arthroplasty. Long-term results. Hip Int 2012; 22(Suppl 8): S46-53.
- [11] Romano CL, Romano D, Logoluso N, Meani E. Septic versus aseptic hip revision: how different? J Orthop Traumatol 2010; 11: 167-74.
- [12] Romano CL, Romano D, Meani E, Logoluso N, Drago L. Two-stage revision surgery with preformed spacers and cementless implants for septic hip arthritis: a prospective, non-randomized cohort study. BMC Infect Dis 2011; 11: 129.
- [13] Howick J, Chalmers I, Glasziou P, et al. The Oxford 2011 levels of evidence. Available from: http://www.cebmnet/indexaspx? o=5653.
- [14] Ben-Lulu O, Farno A, Gross AE, Backstein DJ, Kosashvili Y, Safir OA. A modified cement spacer technique for infected total hip arthroplasties with significant bone loss. J Arthroplasty 2012; 27: 613 0
- [15] Biring GS, Kostamo T, Garbuz DS, Masri BA, Duncan CP. Twostage revision arthroplasty of the hip for infection using an interim articulated Prostalac hip spacer: a 10- to 15-year follow-up study. J Bone Joint Surg Br 2009; 91: 1431-7.
- [16] Borowski M, Kusz D, Wojciechowski P, Cielinski L. Treatment for periprosthetic infection with two-stage revision arthroplasty with a

- gentamicin loaded spacer. The clinical outcomes. Ortop Traumatol Rehabil 2012; 14: 41-54.
- [17] Dairaku K, Takagi M, Kawaji H, Sasaki K, Ishii M, Ogino T. Antibiotics-impregnated cement spacers in the first step of twostage revision for infected totally replaced hip joints: report of ten trial cases. J Orthop Sci 2009; 14: 704-10.
- [18] Diwanji SR, Kong IK, Park YH, Cho SG, Song EK, Yoon TR. Two-stage reconstruction of infected hip joints. J Arthroplasty 2008: 23: 656-61.
- [19] Durbhakula SM, Czajka J, Fuchs MD, Uhl RL. Spacer endoprosthesis for the treatment of infected total hip arthroplasty. J Arthroplasty 2004; 19: 760-67.
- [20] Fei J, Liu GD, Yu HJ, Zhou YG, Wang Y. Antibiotic-impregnated cement spacer versus antibiotic irrigating metal spacer for infection management after THA. Orthopedics 2011; 34: 172.
- [21] Fink B, Grossmann A, Fuerst M, Schafer P, Frommelt L. Twostage cementless revision of infected hip endoprostheses. Clin Orthop Relat Res 2009; 467: 1848-58.
- [22] Fleck EE, Spangehl MJ, Rapuri VR, Beauchamp CP. An articulating antibiotic spacer controls infection and improves pain and function in a degenerative septic hip. Clin Orthop Relat Res 2011; 469: 3055-64.
- [23] Hofmann AA, Goldberg TD, Tanner AM, Cook TM. Ten-year experience using an articulating antibiotic cement hip spacer for the treatment of chronically infected total hip. J Arthroplasty 2005; 20: 874-9.
- [24] Hsieh PH, Chen LH, Chen CH, Lee MS, Yang WE, Shih CH. Twostage revision hip arthroplasty for infection with a custom-made, antibiotic-loaded, cement prosthesis as an interim spacer. J Trauma 2004; 56: 1247-52.
- [25] Hsieh PH, Shih CH, Chang YH, Lee MS, Shih HN, Yang WE. Two-stage revision hip arthroplasty for infection: comparison between the interim use of antibiotic-loaded cement beads and a spacer prosthesis. J Bone Joint Surg Am 2004; 86-A: 1989-97.
- [26] Incavo SJ, Russell RD, Mathis KB, Adams H. Initial results of managing severe bone loss in infected total joint arthroplasty using customized articulating spacers. J Arthroplasty 2009; 24: 607-13.
- [27] Isiklar ZU, Demirors H, Akpinar S, Tandogan RN, Alparslan M. Two-stage treatment of chronic staphylococcal orthopaedic implant-related infections using vancomycin impregnated PMMA spacer and rifampin containing antibiotic protocol. Bull Hosp Jt Dis 1999; 58: 79-85.
- [28] Jahoda D, Sosna A, Landor I, Vavrik P, Pokorny D. A cannulated articulating spacer—a functional implant for treatment of infected hip joint prostheses. Acta Chir Orthop Traumatol Cech 2004; 71: 73-9
- [29] Jung J, Schmid NV, Kelm J, Schmitt E, Anagnostakos K. Complications after spacer implantation in the treatment of hip joint infections. Int J Med Sci 2009; 6: 265-73.
- [30] Kent M, Rachha R, Sood M. A technique for the fabrication of a reinforced moulded articulating cement spacer in two-stage revision total hip arthroplasty. Int Orthop 2010; 34: 949-53.
- [31] Koo KH, Yang JW, Cho SH, et al. Impregnation of vancomycin, gentamicin, and cefotaxime in a cement spacer for two-stage cementless reconstruction in infected total hip arthroplasty. J Arthroplasty 2001; 16: 882-92.
- [32] Leunig M, Chosa E, Speck M, Ganz R. A cement spacer for twostage revision of infected implants of the hip joint. Int Orthop 1998; 22: 209-14
- [33] Liu XC, Zhou YG, Wang Y, et al. Antibiotic-loaded cement articulating spacer made by a self-made mold system in the treatment of the infected hip replacement. Zhonghua Wai Ke Za Zhi 2010; 48: 1050-54.
- [34] Masri BA, Panagiotopoulos KP, Greidanus NV, Garbuz DS, Duncan CP. Cementless two-stage exchange arthroplasty for infection after total hip arthroplasty. J Arthroplasty 2007; 22: 72-8.
- [35] McKenna PB, O'Shea K, Masterson EL. Two-stage revision of infected hip arthroplasty using a shortened post-operative course of antibiotics. Arch Orthop Trauma Surg 2009; 129: 489-94.
- [36] Morshed S, Huffman GR, Ries MD. Extended trochanteric osteotomy for 2-stage revision of infected total hip arthroplasty. J Arthroplasty 2005; 20: 294-301.
- [37] Peng KT, Hsu WH, Hsu RW. Improved antibiotic impregnated cement prosthesis for treating deep hip infection: a novel design using hip compression screw. J Arthroplasty 2010; 25: 1304-6.

- [38] Peng KT, Kuo LT, Hsu WH, Huang TW, Tsai YH. The effect of endoskeleton on antibiotic impregnated cement spacer for treating deep hip infection. BMC Musculoskelet Dis 2011; 12: 10.
- [39] Romano CL, Romano D, Logoluso N, Meani E. Long-stem versus short-stem preformed antibiotic-loaded cement spacers for twostage revision of infected total hip arthroplasty. Hip Int 2010; 20: 26-33.
- [40] Takahira N, Itoman M, Higashi K, Uchiyama K, Miyabe M, Naruse K. Treatment outcome of two-stage revision total hip arthroplasty for infected hip arthroplasty using antibioticimpregnated cement spacer. J Orthop Sci 2003; 8: 26-31.
- [41] Toulson C, Walcott-Sapp S, Hur J, et al. Treatment of infected total hip arthroplasty with a 2-stage reimplantation protocol: update on "our institution's" experience from 1989 to 2003. J Arthroplasty 2009; 24: 1051-60.
- [42] Whittaker JP, Warren RE, Jones RS, Gregson PA. Is prolonged systemic antibiotic treatment essential in two-stage revision hip

- replacement for chronic Gram-positive infection? J Bone Joint Surg Br 2009; 91: 44-51.
- [43] Yamamoto K, Miyagawa N, Masaoka T, Katori Y, Shishido T, Imakiire A. Clinical effectiveness of antibiotic-impregnated cement spacers for the treatment of infected implants of the hip joint. J Orthop Sci 2003; 8: 823-8.
- [44] Younger AS, Duncan CP, Masri BA, McGraw RW. The outcome of two-stage arthroplasty using a custom-made interval spacer to treat the infected hip. The J Arthroplasty 1997; 12: 615-23.
- [45] Zou YG, Feng ZQ, Xing JS, Peng ZH, Luo X. Two-stage revision for treatment of periprosthetic infection following hip arthroplasty. Nan Fang Yi Ke Da Xue Xue Bao 2011; 31: 690-93.
- [46] Moher D, Liberati A, Tetzlaff J, Altman DG. Preferred reporting items for systematic reviews and meta-analyses: the PRISMA statement. PLoS Med 2009; 6: e1000097.

Received: February 21, 2015 Revised: April 26, 2015 Accepted: May 18, 2015

© Citak et al.; Licensee Bentham Open.

This is an open access article licensed under the terms of the Creative Commons Attribution Non-Commercial License (http://creativecommons.org/licenses/by-nc/3.0/) which permits unrestricted, non-commercial use, distribution and reproduction in any medium, provided the work is properly cited.