## LEARNING FROM IMAGES

# Renal Volume in Polycystic Kidney Disease

Pramod Gupta\*,1, Tushar J. Vachharajani² and Manoj Ketkar<sup>1</sup>

<sup>1</sup>Radiology Department, Dallas VA Medical Center, Dallas, TX, USA

Keywords: Polycystic kidneys, kidney size, kidney volume, renal cyst.

### INTRODUCTION

dominant polycystic Autosomal kidney disease (ADPKD) is the most common hereditary renal cystic disease. Majority of families with ADPKD have an abnormality on chromosome 16 (PKD1 locus) resulting in end stage renal disease at a mean age of 54.3 years. The diagnosis and management of ADPKD relies primarily on imaging studies. Renal ultrasonography is commonly utilized to screen family members for ADPKD [1]. The ultrasonographic criteria for the diagnosis of ADPKD for at risk individuals are age dependent. Individuals aged 40 -59 years with two cysts in each kidney on ultrasonography is associated with a sensitivity and specificity of 90 and 100% respectively. CT scan (Fig. 1) imaging is more sensitive than ultrasonography and can identify cysts with a diameter of 2-3mm.

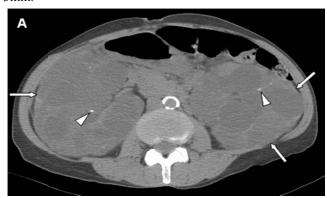

**Fig. (1).** Axial noncontrast CT scan showing enlarged bilateral kidneys (arrows) with multiple cysts of variable sizes. Some of the cysts have partial rim calcifications (arrowheads).

Renal function remains intact generally until the fourth decade of life. Some of the risk factors that have been identified for progression of renal disease include: genetic defect (PKD1 vs PKD2), age at presentation, hypertension, male gender, proteinuria, and increased kidney size (larger

kidneys are seen with PKD1). The increasing kidney size and cyst volume has been shown to correlate with worsening renal function. The Consortium for Radiologic Imaging for PKD reported that baseline kidney volume measured by MRI predicted the rate of kidney growth and decline in renal function. Height adjusted kidney volume of greater than 600 ml/m is a better predictor of chronic kidney disease progression over eight years compared to age, proteinuria or baseline serum creatinine [2]. The normal renal volume measured using MRI is  $202 \pm 36$  ml for men and  $154\pm 33$  ml for women [3]. The MRI image (Fig. 2) shown here assessed

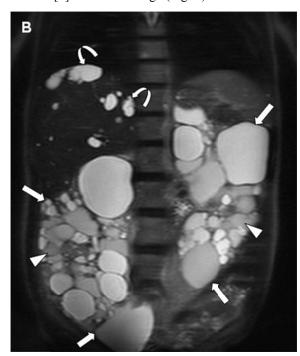

**Fig. (2).** Coronal T2 weighted MRI image showing marked enlargement of both kidneys (arrows) spanning nearly the entire length of abdomen, right kidney is 25 cm in length (volume 1230ml) and left kidney is 24 cm in length (volume 980ml). Majority of the cysts are simple demonstrating bright signal representing clear fluid, some of them demonstrate relatively dark signal representing hemorrhage (arrowheads). Multiple simple liver cysts are also seen (curved arrows).

<sup>&</sup>lt;sup>2</sup>Nephrology Section, W. G. (Bill) Hefner VA Medical Center, Salisbury, NC, USA

<sup>\*</sup>Address correspondence to this author at the Radiology Department, Dallas VA Medical Center, 4500 South Lancaster Road, Dallas, TX -75216, USA; Tel: 214-857-0185; Fax: 214-857-0173; E-mail: Pramod.Gupta@ya.gov

the right renal volume as 1230 ml and the left renal volume as 980 ml. MRI imaging and renal volume estimation is still considered a research tool but can assist in providing insights into rate of progression of renal disease. Early studies with tolvaptan have shown reduction in total kidney volume with slowing of the decline in renal function over a 3-year period [4].

#### CONFLICT OF INTEREST

The authors confirm that this article content has no conflicts of interest.

#### **ACKNOWLEDGEMENTS**

Declared none.

#### REFERENCES

- Katabathina VS, Kota G, Dasyam AK, et al. Adult renal cystic [1] disease: A genetic, biological, and developmental primer. Radiographics 2010; 30: 1509-23.
- Chapman AB, Bost JE, Torres VE, et al. Kidney volume and [2] functional outcomes in autosomal dominant polycystic kidney disease. Clin J Am Soc Nephrol 2012; 7: 479.
- [3] Cheong B, Muthupillai R, Rubin MF, Flamm SD. Normal values for renal length and volume as measured by magnetic resonance imaging. Clin J Am Soc Nephrol 2007; 2: 38-45.
- Torres VE, Chapman AB, Devuyst O, et al. Tolvaptan in patients [4] with autosomal dominant polycystic kidney disease. The TEMPO 3:4 Trial Investigators. N Engl J Med 2012 [Epub ahead of print].

Received: November 1, 2012 Revised: November 11, 2012 Accepted: November 12, 2012

<sup>©</sup> Gupta et al.; Licensee Bentham Open.

This is an open access article licensed under the terms of the Creative Commons Attribution Non-Commercial License (http://creativecommons.org/licenses/by-nc/3.0/) which permits unrestricted, non-commercial use, distribution and reproduction in any medium, provided the work is properly cited.