## LEARNING FROM IMAGES

# Yin-Yang Sign in Arteriovenous Fistula Pseudoaneurysm

Daniel J. Castro Pereira\*,1, John Gemery2 and Martin Sedlacek1

<sup>1</sup>Department of Medicine, Section of Nephrology and Hypertension, Dartmouth-Hitchcock Medical Center, Lebanon, NH, USA

Keywords: Aneurysm, arteriovenous fistula, false, Yin-Yang.

We present a 76-year-old female with history of end stage renal disease secondary to hypertension and diabetes mellitus on hemodialysis using a right radio cephalic arteriovenous fistula who was scheduled for a fistulogram given recurrent infiltration at the time of cannulation. Ultrasonography (US) performed prior to angiography showed a 3 cm pseudoaneurysm which was identified originating from the peripheral aspect of the outflow cephalic vein showing the Yin- Yang sign (Fig. 1). It was successfully thrombosed with the injection of thrombin. Venography central to the access did show a tortuous course but did not have evidence of outflow stenosis.

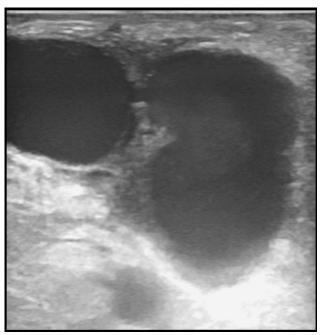

Fig. (1). Pseudoaneurysm of the outflow cephalic vein.

The Yin-Yang, an ancient Chinese symbol is sometimes alluded to in radiology when evaluating aneurysmal vascular



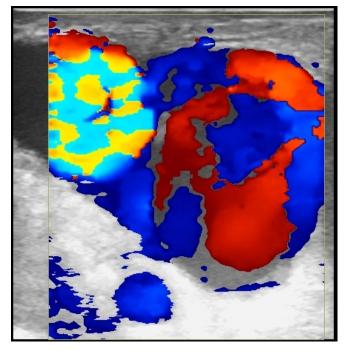

Fig. (2). Yin- yang sign noted on color Doppler US.

structures. [1]. This can be seen both in contrast enhanced CT scan and US with color Doppler (Fig. 2), in the former one portion of the vessel shows reduced attenuation due to the mural thrombus whereas the patent portion of the lumen demonstrates increased attenuation as still has flowing blood. [2]. In our case, the Yin- Yang sign indicates bidirectional flow due to swirling of blood within the pseudoaneurysm as the portion that is moving toward the transducer is red and the portion that is moving away from the transducer is blue [3].

#### CONFLICT OF INTEREST

The authors confirm that this article content has no conflict of interest.

<sup>&</sup>lt;sup>2</sup>Department of Radiology, Dartmouth-Hitchcock Medical Center, Lebanon, NH, USA

### **ACKNOWLEDGEMENTS**

Declared none.

## REFERENCES

- Lupattelli T. The Yin-Yang sign. Radiology 2006; 238: 1070-1. Ghera P, Hayes D Jr. Rare cause of dyspnea: Ying-Yang thoracic [1] [2] aortic aneurysm. Lung 2014; 192: 335-7.
- Mistry KA, Bashir O. Radiopaedia: Yin-Yang sign [internet]. [Accessed March 03 2015] http://radiopaedia.org/articles/yin-yang-[3] sign-1.

Received: March 16, 2015 Revised: August 2, 2015 Accepted: August 2, 2015

<sup>©</sup> Pereira et al.; Licensee Bentham Open.

This is an open access article licensed under the terms of the Creative Commons Attribution Non-Commercial License (http://creativecommons.org/licenses/by-nc/3.0/) which permits unrestricted, non-commercial use, distribution and reproduction in any medium, provided the work is properly cited.